

Integrated study of canine mammary tumors histopathology, immunohistochemistry, and cytogenetic findings

Supplementary Material

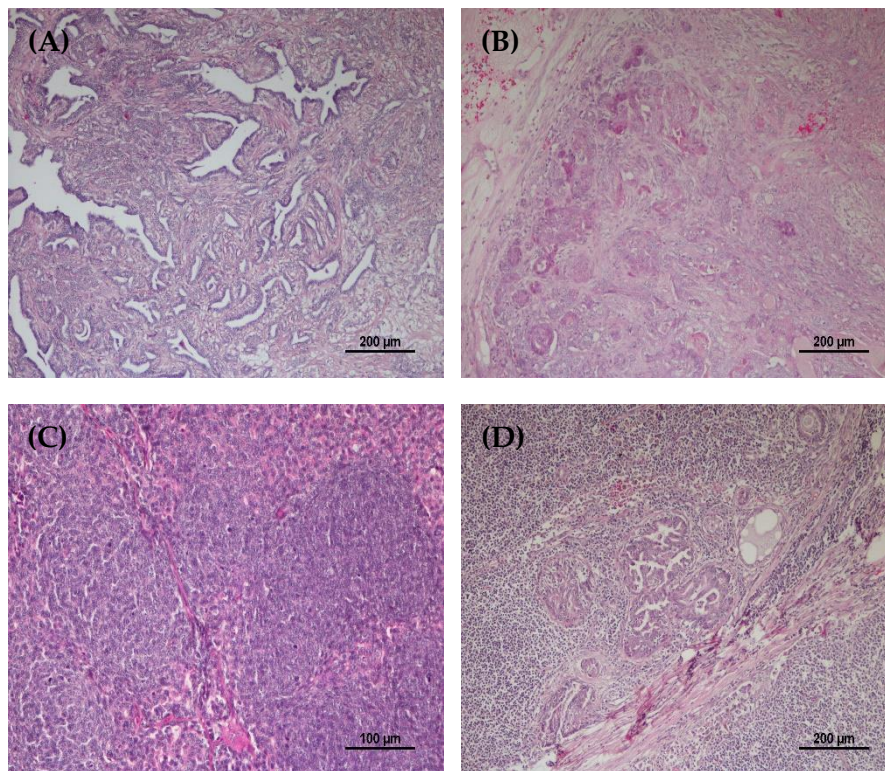

Figure S1. Histopathological analysis of canine mammary tumors. (A) Tubulopapillary carcinoma; (B) Carcinoma-and-malignant myoepithelioma; (C) Solid carcinoma, high grade and (D) Lymph node metastasis of the tubulopapillary carcinoma. H&E staining.

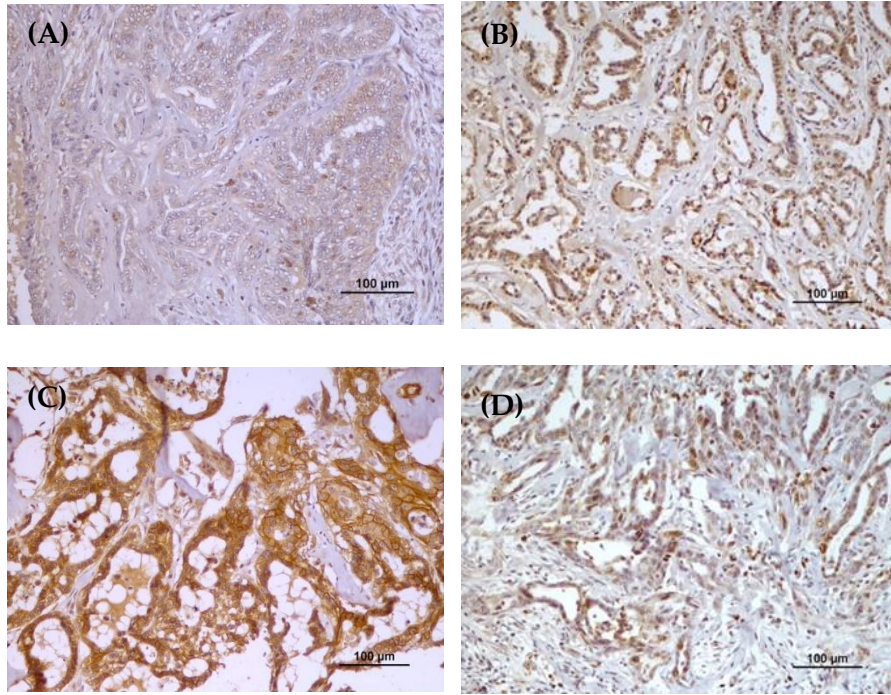

Figure S2. Immunohistochemical expression of canine mammary carcinomas: carcinomas positive for (A) ER, (B) PR, (C) HER2 and (D) ki-67. Counterstained with hematoxylin.