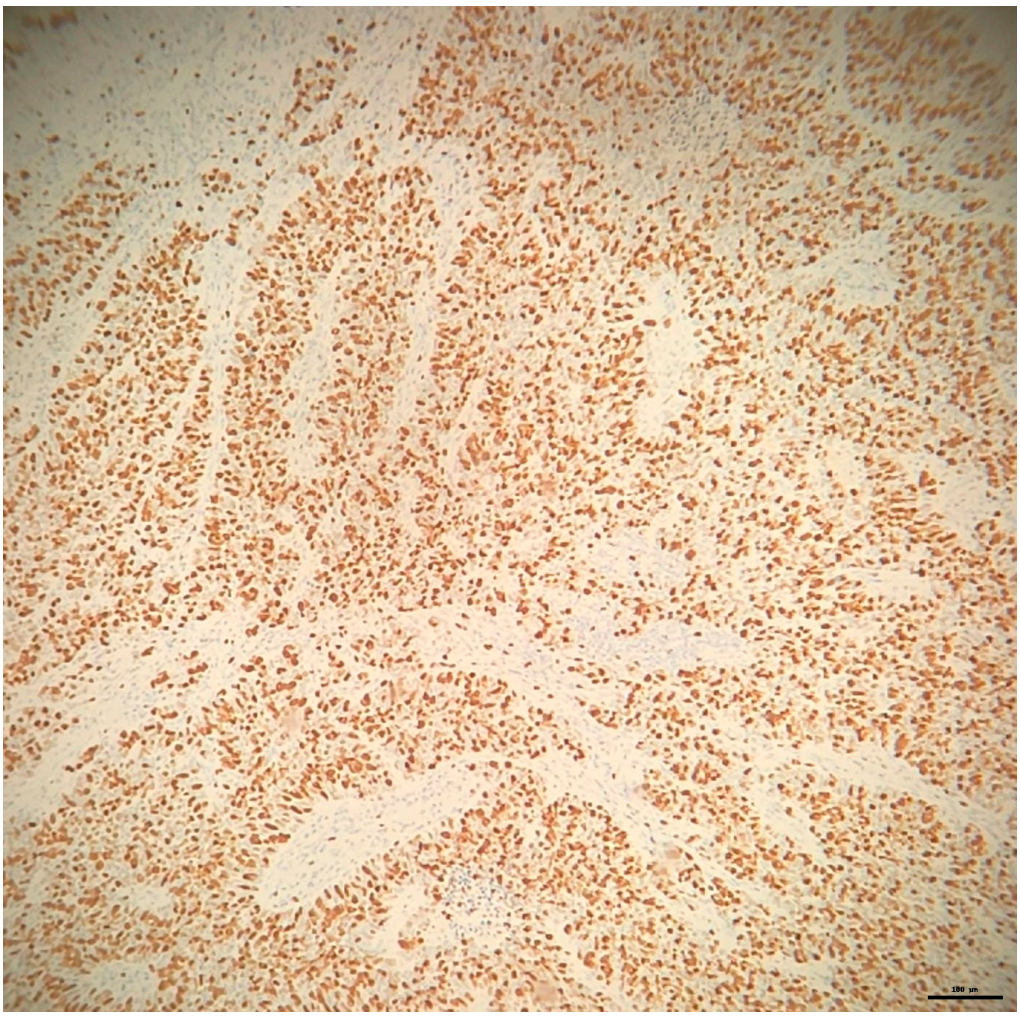


Figure S1. Immunohistochemical staining of MIB-1 (Ki-67) at 10× magnification, showing a proliferation index greater than 70%. Image acquired with a Nikon Eclipse microscope.

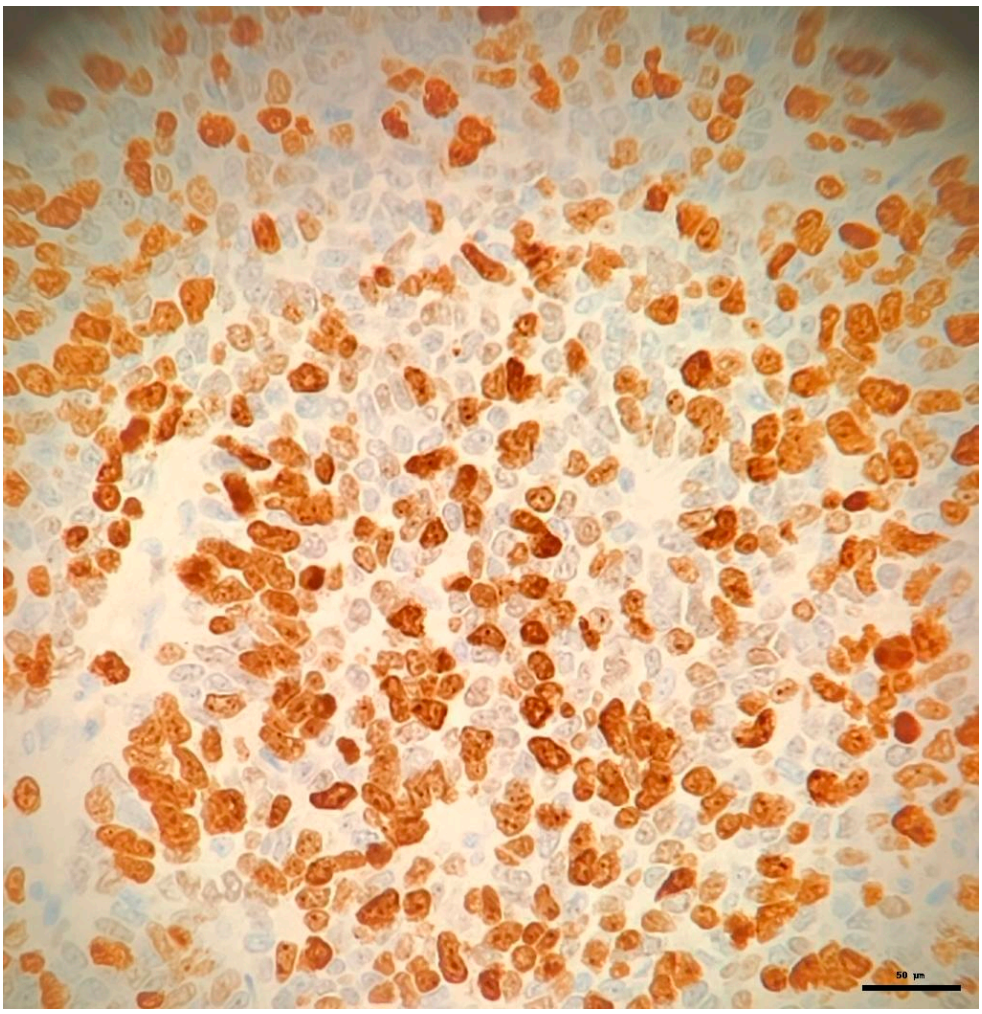


Figure S2. Immunohistochemical staining of MIB-1 (Ki-67) at 20× magnification, showing a proliferation index greater than 70%. Image acquired with a Nikon Eclipse microscope.

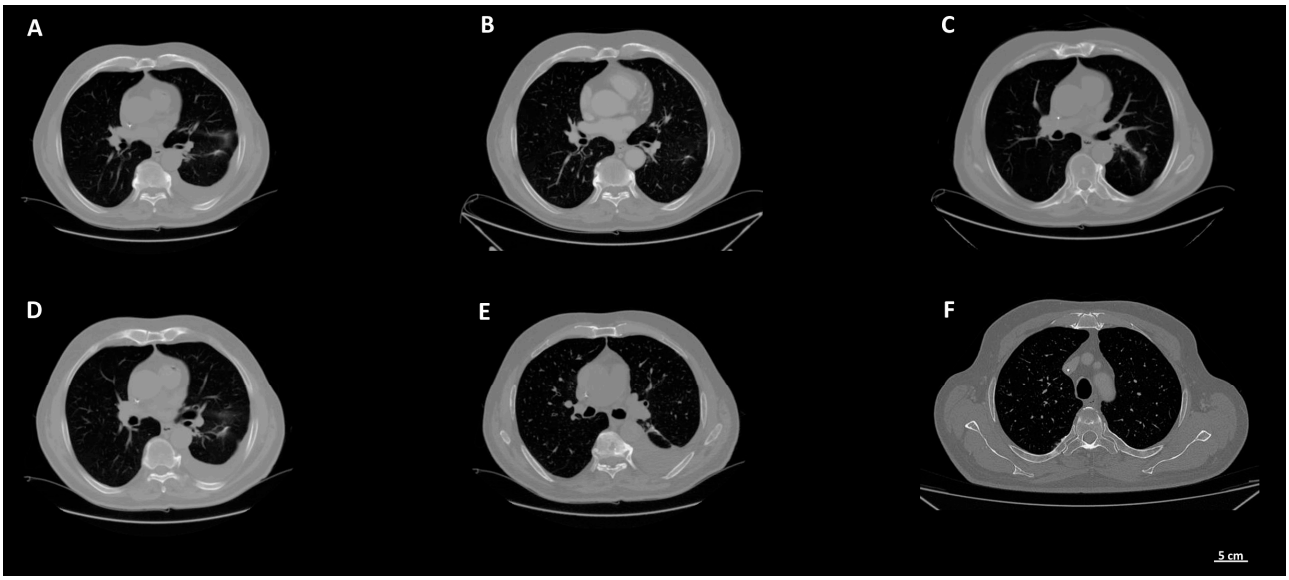


Figure S3. Sequential Chest CT Scans. (A) March 2023, (B) June 2023, (C) October 2023, (D) March 2024, (E) July 2024, (F) March 2025.