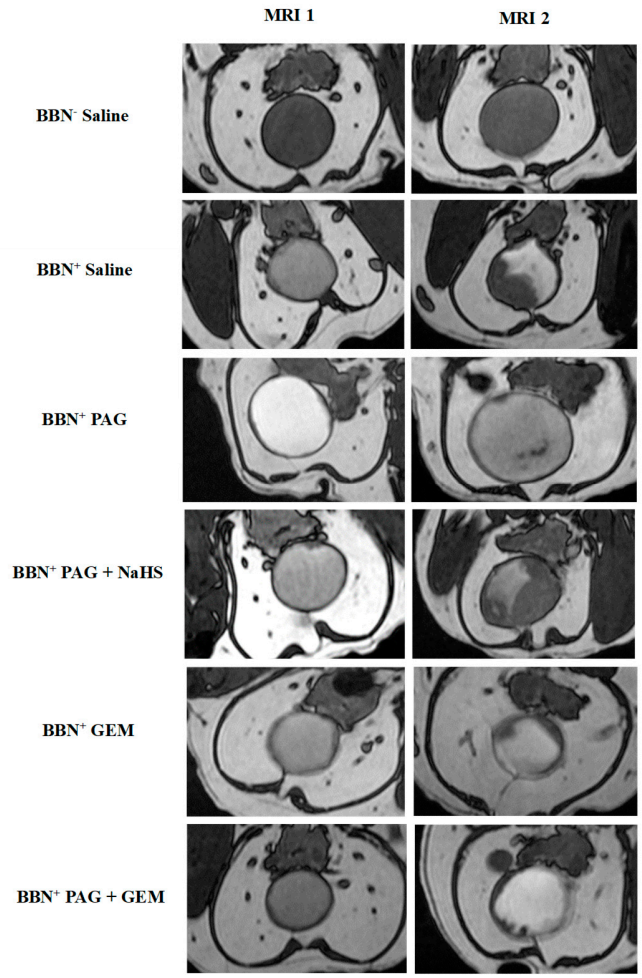


Figure S1. MRI images at 13 weeks. Column 1 (MRI 1) represents images after 12 weeks with BBN-treated water followed by 1 week with regular water. Column 2 (MRI 2) represents images at the end of intravesical therapy (19 weeks).