



S1



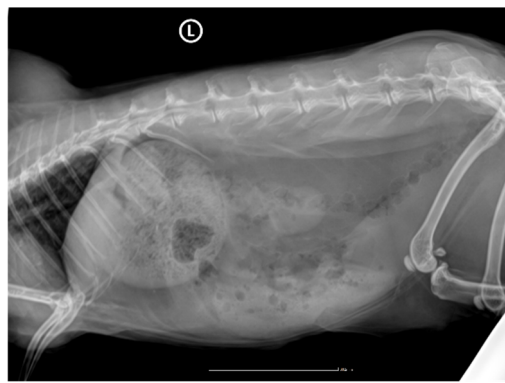

S2



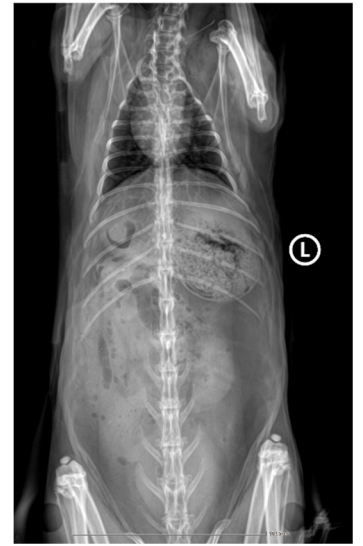

S3

Figure S1: Thoracic and abdominal X-rays: (S1) right latero-lateral view; (S2) left latero-lateral view; (S3) dorso-ventral view.