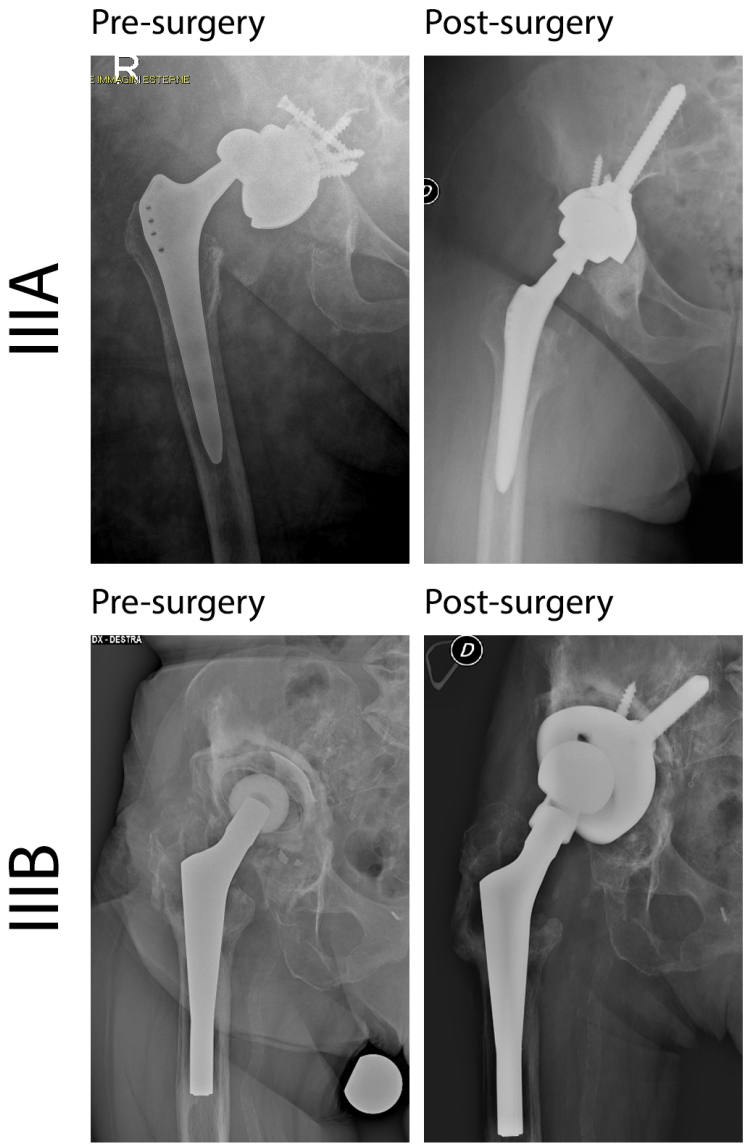


Figure S1. Examples of patients with a type III defect who were treated without the need for augments.