Supplementary Materials



Figure S1. X-ray of the implants set into the lower jaw with impression posts, (a) right molar area (b) left molar area.

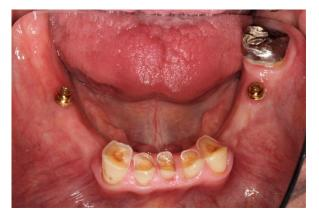

Figure S2. Occlusal view of the lower jaw after implant insertion and locator abutments.