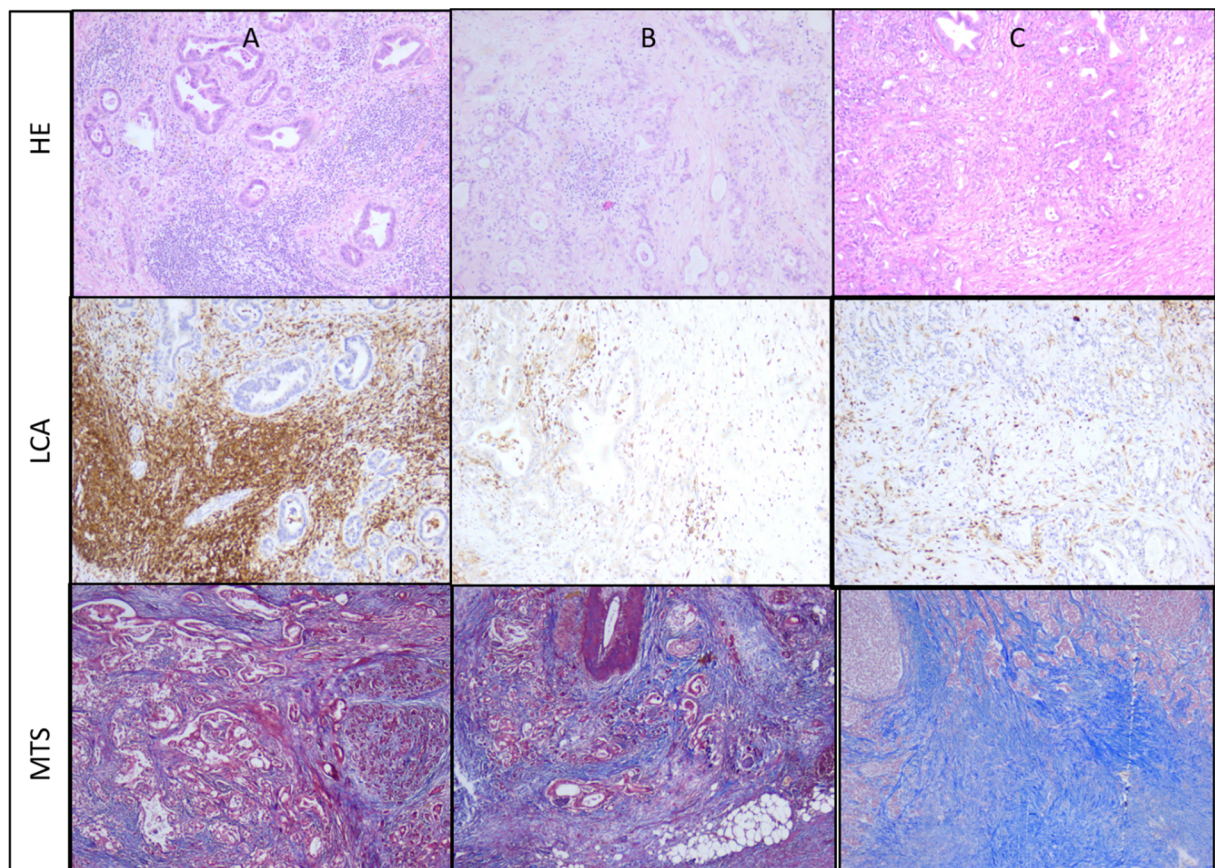




Supplemental Figure S1: Microscopical aspects in immunotype A, B and C tumors, HE staining, immunohistochemical and histochemical staining, ob.10x; MTS: Masson's trichrome staining.