



Complications and Treatments in Adult X-Linked Hypophosphatemia

Yasuo Imanishi ^{1,*}, Tetsuo Shoji ² and Masanori Emoto ¹

- ¹ Department of Metabolism, Endocrinology and Molecular Medicine, Osaka Metropolitan University Graduate School of Medicine, Osaka 545-8585, Japan
- ² Department of Vascular Medicine, Osaka Metropolitan University Graduate School of Medicine, Osaka 545-8585, Japan
- * Correspondence: imanishig@gmail.com

Abstract: X-linked hypophosphatemia (XLH) is a rare inherited disorder involving elevated levels of fibroblast growth factor (FGF) 23, and is caused by loss-of-function mutations in the *PHEX* gene. FGF23 induces renal phosphate wasting and suppresses the activation of vitamin D, resulting in defective bone mineralization and rachitic changes in the growth plate and osteomalacia. Conventional treatment with combinations of oral inorganic phosphate and active vitamin D analogs enhances bone calcification, but the efficacy of conventional treatment is insufficient for adult XLH patients to achieve an acceptable quality of life. Burosumab, a fully human monoclonal anti-FGF23 antibody, binds and inhibits FGF23, correcting hypophosphatemia and hypovitaminosis D. This review describes a typical adult with XLH and summarizes the results of clinical trials of burosumab in adults with XLH.

Keywords: burosumab; FGF23; hypophosphatemic rickets; XLH



Citation: Imanishi, Y.; Shoji, T.; Emoto, M. Complications and Treatments in Adult X-Linked Hypophosphatemia. *Endocrines* 2022, 3, 560–569. https://doi.org/10.3390/ endocrines3030047

Academic Editors: Yukihiro Hasegawa and Seiji Fukumoto

Received: 2 August 2022 Accepted: 2 September 2022 Published: 8 September 2022

Publisher's Note: MDPI stays neutral with regard to jurisdictional claims in published maps and institutional affiliations.



Copyright: © 2022 by the authors. Licensee MDPI, Basel, Switzerland. This article is an open access article distributed under the terms and conditions of the Creative Commons Attribution (CC BY) license (https:// creativecommons.org/licenses/by/ 4.0/).

1. Introduction

X-linked hypophosphatemia (XLH) is caused by loss-of-function mutations in the phosphate-regulating gene with homologies to endopeptidases on the X chromosome (PHEX) [1]. XLH was first described in 1937 as a type of rickets resistant to physiologic doses of natural vitamin D [2]. XLH is the most frequent cause of inherited hypophosphatemic rickets, with an incidence of 3.9 per 100,000 live births and a prevalence of 4.8 per 100,000 persons [3–5].

Fibroblast growth factor 23 (FGF23) is an osteocyte-derived hormone that regulates phosphate and vitamin D homeostasis. Elevated circulating FGF23 causes renal phosphate wasting and suppresses the production of activated vitamin D, resulting in hypophosphatemia and impaired bone mineralization [6–10]. Physiologically, FGF23 is important in calcium-phosphate homeostasis, as well as in regulating parathyroid hormone (PTH) and dihydroxy vitamin D levels [11]. Mutations in *PHEX* enhance circulating FGF23 levels, resulting in hypophosphatemic rickets [12,13]. Hypophosphatemic rickets/osteomalacia caused by excessive FGF23 activity has also been observed in individuals with autosomal dominant hypophosphatemic rickets [14], tumor-induced osteomalacia [12,13], fibrous dysplasia with McCune-Albright syndrome [15], sporadic fibrous dysplasia [16], and repeated intravenous iron infusion [17,18].

Conventional treatment for hypophosphatemic ricket/osteomalacia consists of combinations of active vitamin D analogs and multiple daily doses of oral inorganic phosphate [19]. However, both active vitamin D and phosphate enhance FGF23 secretion [11]. Clinical trials have shown that burosumab, a humanized monoclonal anti-FGF23 antibody, is safe and effective in pediatric patients with XLH [20–22]. This review will first describe an adult XLH patient, enabling an understanding of the complications that frequent occur in these patients. This review will also focus on the effects of treatment, comparing conventional treatments with burosumab.

2. Case Presentation

A 48-year-old woman was referred to our hospital for incidental hypophosphatemia at a medical checkup. She was short in stature (119.5 cm), with a body weight of 32.5 kg and bowed legs. She could not walk alone until age 5 years. She had been diagnosed with malnutrition of unknown causes and did not receive any treatment for her rickets. Her mother was also short in stature with bowed legs, but her father and five brothers did not exhibit short stature or bone abnormalities. Her serum phosphate concentration was 0.8 mg/dL, and she was diagnosed with XLH. She was started on treatment with alfacalcidol and inorganic phosphate, resulting in a gradual reduction of alkaline phosphatase levels. Her renal function was normal (serum creatinine 0.5 mg/dL). Analyses at age 58 years showed that her intact FGF23 level was 38.7 pg/mL and her tubular maximal reabsorption of phosphate to glomerular filtration rate (TmP/GFR) was 1.28 mg/dL, indicating a diagnosis of FGF23-related hypophosphatemia [23].

She began to experience numbness in her legs at age 54 years. She was diagnosed with ossification of the posterior longitudinal ligament (OPLL) of the cervical spine. She was advised by an orthopedic surgeon to undergo recommended surgical treatment but refused it for a long time. Finally, her gait became spastic at age 64 years, and she underwent vertebral resection (Figure 1). Her symptoms, such as cervicodynia, stiff neck, and pain/paresthesia of the upper limbs, improved but not completely. She also developed hearing loss at this age.

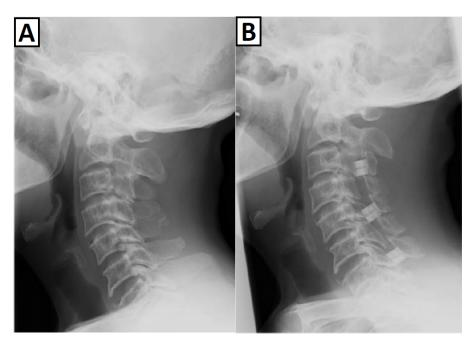

Figure 1. Cervical X-rays of the patient before (**A**) and after (**B**) vertebral resection for OPLL. After the operation, her symptoms partially improved.

At age 66 years, this patient experienced a left tibial pseudofracture and at age 67 years, she experienced pseudofractures on right tibia and left fibula. Conservative treatment of the pseudofracture of the left tibia was ineffective and intramedullary nail surgery was performed (Figure 2). After these lower limb fractures, she could not walk independently outside her house. Although her bone mineral density at age 66 years was not osteoporotic but osteopenic, both at the lumbar spine (L2–4 0.906 g/cm², T-score -0.9) and the femoral

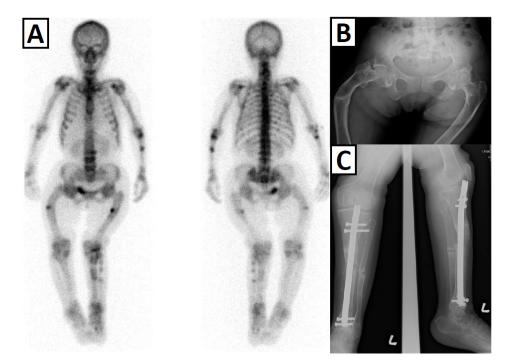

neck (0.602 g/cm², T-score -1.7), her vertebral fracture gradually progressed from this age, with multiple vertebral fractures resulting in a circle back at age 71 years.

Figure 2. Bone scintigraphy of the patient at age 67 years (**A**). X-rays of both femurs (**B**) and left lower legs (**C**) after intramedullary nail surgery. The accumulations of radioisotope indicated fracture/pseudofracture of the left forearm, lumbar spines, and both legs. Along with bowing, beaking was observed at both femurs, findings consistent with the results of bone scintigraphy. After the surgery, she experienced partial easing of pain in her lower extremities, but calcifications of the pseudofracture regions were delayed.

Her blood pressure gradually increased during this time, and she was started on a calcium channel blocker at age 64 years. Her renal function also gradually decreased, with her serum creatinine concentration at age 75 years being above 1.0 mg/dL. Her doses of alfacalcidol and inorganic phosphate were reduced, with both stopped at age 75 years, resulting in a decrease in renal function. Because her renal function at age 79 years became very low (Cre 6.86 mg/dL, eGFR 4.98 mL/min), she was started on hemodialysis. Before starting hemodialysis, she exhibited secondary hyperparathyroidism (SHPT) with hyperphosphatemia (serum Ca 9.1 mg/dL, Pi 4.9 mg/dL, ALP (IFCC) 212 U/L, and whole PTH 821.3 pg/mL).

3. Complications in Adult XLH Patients

The patient described above had been diagnosed with adult XLH with severe complications, such as short stature, lower limb deformity and gait difficulty, OPLL, bone fragility, and hearing loss, complications often encountered in adult XLH patients. Renal insufficiency and SHPT were also observed, with these complications resulting from conventional treatment with inorganic phosphate and active vitamin D.

3.1. Short Stature

Short stature and growth retardation are typical phenotypes of XLH. At birth, patients with XLH are not abnormally small [24], but adult XLH patients are smaller than healthy subjects [25]. Despite treatment with oral inorganic phosphate and active vitamin D, including agents such as calcitriol and alfacalcidol, many patients show suboptimal growth [26]. Pubertal growth spurt is almost normal in patients with XLH [27], suggesting that some of the height deficit in treated patients results from late diagnosis and treatment onset.

Although initiating treatment in early infancy increases adult heights in patients with XLH, these heights are not completely normalized compared with healthy subjects [28]. Recombinant human growth hormone (rhGH) has also been used to improve growth velocity in pediatric XLH patients [29], with the combination of rhGH and conventional treatments in pediatric patients improving final height and bone mineral density (BMD) [30]. However, rhGH therapy is ineffective in adult XLH patients with epiphyseal line closure.

3.2. Lower Limb Deformity and Gait Difficulty

Long bone deformities, including bowing and maltorsion of the lower limbs, are common in patients with XLH, with many of these patients requiring multiple surgical procedures to correct these deformities [31,32]. A cross-sectional study in East Asian patients with XLH showed that 59.4% of adult XLH patients complained walking difficulties and that 25.0% required a walking device [33]. Because of these deformities, most patients with XLH experience gait and joint problems, reducing their quality of life (QoL) [34,35]. Gait analyses with a motion capture system showed that gait quality was lower in 29 XLH patients than in healthy individuals [36]. Factors associated with poor gait quality include the severity of lower limb deformity, high body mass index (BMI > 30 kg/m²), and the presence of enthesopathies.

Poor muscle strength is also associated with gait difficulties. An analysis of calf muscle quantity and quality by peripheral quantitative computed tomography and jumping mechanography in 34 patients with hypophosphatemic rickets showed that muscle size was normal, but muscle density and peak muscle force and power were lower than in agematched healthy volunteers [37]. Lower muscle quality and limb deformities contribute to gait difficulty. Most renal transplant recipients develop hypophosphatemia after transplantation due to the inappropriate secretion of FGF-23 and PTH in spite of improved renal function [38]. Administration of inorganic phosphate to hypophosphatemic patients after renal transplantation restored their serum phosphate levels and the composition of muscular phosphate components, such as adenosine 5'-triphosphate, and systemic acid/base homeostasis [39]. Hypophosphatemia itself may cause poor muscle quality in patients with XLH.

3.3. Spinal Complications

Spinal complications, such as ossified ligamentum flavum (OLF), posterior longitudinal ligament (OPLL), and Chiari malformation, have been observed frequently in adult XLH patients. For example, seven (11.8%) of 59 adult XLH patients were reported to have symptoms attributable to the spine clinically and/or radiologically [40]. Spinal complications observed in these patients included OLF, OPLL, Chiari malformation, cervical discectomy, cervical disc prolapse, and spinal cord syrinx. Surgical intervention (osteotomy) was frequently required. High rates of spinal ligament ossification, hip and knee osteophytes, and enthesopathy in the Achilles tendon have also been reported in Japanese adults with XLH [41].

3.4. Bone Fragility

High rates of fractures and/or pseudofractures have been reported in adult XLH patients [25,33,42]. For example, a cross-sectional survey of Japanese adults with XLH found that 34.4% had experienced a fracture, with the most commonly fractured bone being the femur (25.0%) [33]. In addition, some patients experienced more than one fracture.

BMD of the lumbar spine and hip assessed by dual-energy X-ray absorptiometry (DXA) was found to be higher in adult XLH patients than in an age-matched reference group [25,43,44]. A histologic analysis of adult patients with hypophosphatemic rickets showed that trabecular calcified and osteoid volumes were elevated, as was osteoid seam thickness [45]. Significant discrepancies between BMDs of the lumbar spine and hip have been observed in some patients, suggesting that extra-skeletal calcifications may interfere with BMD, especially of the lumbar spine. Bone microstructure is a component of bone

quality that affects bone fragility [46] and can be evaluated noninvasively in patients with osteoporosis using high-resolution peripheral quantitative computed tomography (HR-pQCT) [47]. Although DXA showed that areal BMD was higher in 37 female XLH patients than in matched healthy controls, HR-pQCT found that volumetric BMD and microarchitectural parameters were lower in the XLH patients than in controls [48]. These findings suggested that bone quality is poor in patients with XLH.

Histopathologic assessments of transiliac bone biopsy specimens from 16 adult XLH patients showed osteomalacia in almost all of these patients, including the absence of tetracycline double-labeling and increased osteoid surfaces [43]. Only 4 of 16 patients had been administered calcitriol when bone biopsies were performed, whereas 14 had previously been treated with vitamin D₂ and/or inorganic phosphate. Fifteen patients were found to have osteoid halos around their osteocytes, a finding typically observed in patients with vitamin D-resistant rickets [49]. Evaluation of the relationship between the severity of bone pain and the degree of osteomalacia, as determined by osteoid volumes, showed a clear threshold, with relative osteoid volumes > 25% being associated with bone pain. Histomorphometric evaluation of bone biopsies from patients with vitamin D-resistant rickets showed the presence of osteomalacia, even in asymptomatic patients [45]. Taken together, this evidence indicates that BMD does not reflect bone fragility.

3.5. Hearing Loss

Approximately 30% of adult patients with XLH experience hearing impairment [41,50], although otologic phenotype and age at presentation vary [50]. Hearing loss was not significantly associated with the severity of biochemical and skeletal abnormalities. These patients should therefore undergo routine otologic examinations.

4. Conventional Treatment of Patients with XLH

The goals of treatment of adult XLH patients include reducing bone pain and improving fracture and/or pseudofracture healing [19]. These symptoms, as well as osteomalacia, may be ameliorated by conventional treatments, such as active vitamin D and inorganic phosphate [51–54].

A 2-year randomized prospective study evaluated the efficacy and safety of 20 versus 40 ng/kg body weight (BW)/day of calcitriol in 68 children with XLH [55]. Higher doses had greater effects on Thacher rickets severity scores, reductions in serum alkaline phosphatase concentrations, and increases in height and serum phosphate concentrations. However, conventional treatment did not improve dental disease, arthritic complications, enthesopathy, and ligament calcification in adult XLH patients [19].

The risks of long-term conventional therapy with, for example, active vitamin D and inorganic phosphate, include hypercalcemia, hypercalciuria, nephrolithiasis, and nephrocalcinosis, all conditions that can cause chronic kidney disease (Table 1). The severity of nephrocalcinosis was shown to be significantly associated with the dose of inorganic phosphate [56]. Active vitamin D can contribute to the development of nephrolithiasis and nephrocalcinosis. Routine monitoring of serum and urinary parameters is necessary to avoid the side effects of conventional therapy.

Table 1. Problems of conventional treatments in adult XLH patients.

Poor adherence to medication
Gastrointestinal side effects
Secondary hyperparathyroidism
Ectopic calcification
Renal insufficiency
Insufficient effect

Although hyperparathyroidism has been linked to long-term oral administration of inorganic phosphate, it has also been reported in untreated patients. Hyperparathyroidism may be caused not only by inorganic phosphate administration but by FGF23 inactivation of calcitriol. PTH levels are high in more than 80% of patients with XLH [57], with an observational study in adult XLH patients showing that hyperparathyroidism was associated with disruption of the physiological regulation of PTH secretion [58]. Ten percent of these patients developed hypercalcemic hyperparathyroidism and underwent parathyroidectomy.

5. Burosumab Treatment of Adult XLH Patients

5.1. Preclinical Findings

Two types of anti-FGF23 antibodies were developed, FN1 and FC1, which recognize the amino- and carboxy-terminal regions, respectively, of FGF23 [59]. Both FN1 and FC1 inhibited FGF23 activity. Specifically, FN1 masked putative FGF receptor-binding sites in the amino-terminal domain of FGF23, whereas FC1 interfered with the association between FGF23 and Klotho by binding to the carboxy-terminal domain of FGF23. In Hyp mice, a model of human XLH, anti-FGF23 antibody, consisting of a 1:1 mixture of FN1 and FC1, improved hypophosphatemia by attenuating hyper-phosphaturia and low 1,25(OH)₂D levels, thereby improving growth and muscle strength [60,61].

5.2. Clinical Findings in Adults with XLH

Burosumab (KRN23), a recombinant human monoclonal IgG1 antibody that binds to the amino-terminal domain of FGF23, was developed for the treatment of FGF23-related hypophosphatemic rickets/osteomalacia, such as XLH [20–22,62] and tumor-induced osteomalacia (TIO) [63,64]. A phase 1 double-blind, placebo-controlled study tested the effects of a single intravenous or subcutaneous dose of burosumab in adults with XLH, finding that single doses of burosumab temporarily increased the ratio of TmP/GFR, as well as increasing serum phosphate and 1,25(OH)₂D levels [65]. Serum phosphate levels peaked 0.5–4 days after intravenous administration and 8–15 days after subcutaneous administration of burosumab. The pharmacokinetics and pharmacodynamics of burosumab in adult XLH patients [66,67] were analyzed using preclinical [60] and clinical [65] data. Because the effects of subcutaneous injection lasted longer than those of intravenous injection, subcutaneous administration was regarded as more suitable for clinical use [65].

A phase 1/2 open-label dose-escalation study evaluated the efficacy of subcutaneous burosumab in adults with XLH [68]. Twenty-eight adults with XLH participated in a 4-month dose-escalation study (0.05–0.6 mg/kg every 28 days), and 22 of 28 joined a 12-month extension study (0.1–1 mg/kg every 28 days). Burosumab administration resulted in prolonged improvements in TmP/GFR, serum phosphate, and serum 1,25(OH)₂D levels, with a favorable safety profile [68]. Moreover, burosumab was reported to improve patient perception of their physical functioning and stiffness due to their disease, as determined by the SF-36v2 Health Survey and the Western Ontario and McMaster Osteoarthritis Index (WOMAC), respectively, as well as to improve health-related QOL [69].

A large, double-blind, placebo-controlled, phase 3 trial found that burosumab improved patient-reported outcomes in 134 symptomatic adults with XLH [70]. Patients were administered burosumab 1 mg/kg or placebo subcutaneously every 4 weeks for 24 weeks, followed by open-label treatment with burosumab for an additional 24 weeks. Burosumab significantly improved WOMAC physical function and stiffness compared with placebo, and, also, accelerated active fracture healing [70]. None of the patients in this trial experienced treatment-related serious adverse events, nephrocalcinosis, or meaningful changes from baseline in serum and urinary calcium concentrations and intact PTH concentrations. During the open-label extension phase of this trial, the ability of burosumab to improve phosphate homeostasis was sustained for up to 48 weeks [71]. In addition, patient-reported outcomes, such as WOMAC, Brief Pain Inventory-Short Form (BPI-SF), and Brief Fatigue Inventory (BFI) scores, were improved, as was ambulatory function, as measured by the 6 min walk test (6MWT), for up to 96 weeks [72].

An open-label, single-arm, international phase 3 trial evaluated the histomorphometric effects of burosumab in 14 adults with XLH [73]. Eleven of fourteen patients completed treatment with 1.0 mg/kg burosumab every 4 weeks for 48 weeks and underwent paired transiliac bone biopsies before and after burosumab treatment. Burosumab improved all osteomalacia-related histomorphometric parameters. such as osteoid volume/bone volume, osteoid thickness, osteoid surface/bone surface, and mineralization lag time [73]. Analyses of BMD distribution in these biopsied samples showed that mineralization in bones of patients with XLH is very heterogeneous and that burosumab treatment increased mineral matrix volume rather than overall mineralization [74].

6. Conclusions

XLH is a hereditary disorder with many complications. Conventional treatment consists of combined oral administration of inorganic phosphate and active vitamin D analogs. These treatments, however, do not restore normal phosphate levels, and their outcomes, including QOL, are not optimal [75].

Several clinical studies showed that burosumab was superior to conventional treatment in adults with XLH. Clinical trials showed that burosumab consistently improved phosphate homeostasis, fracture and pseudofracture healing, and patient-reported outcomes. Burosumab is a promising treatment that can improve QOL in adult XLH patients.

Author Contributions: Original draft preparation, Y.I.; review and editing, T.S., M.E. All authors have read and agreed to the published version of the manuscript.

Funding: This research received no external funding.

Institutional Review Board Statement: Not applicable.

Informed Consent Statement: Not applicable.

Data Availability Statement: Not applicable.

Conflicts of Interest: Y.I. have received honoraria for serving as an advisory board member or for speaker fees from Kyowa Kirin International plc. T.S. and M.E. have no COI.

References

- 1. HYP-Consortium. A gene (PEX) with homologies to endopeptidases is mutated in patients with X-linked hypophosphatemic rickets. *Nat. Genet.* **1995**, *11*, 130–136. [CrossRef] [PubMed]
- 2. Albright, F.; Butler, A.; Bloomberg, E. Rickets resistant to vitamin D therapy. Am. J. Dis. Child. 1937, 54, 529–547. [CrossRef]
- Beck-Nielsen, S.S.; Brock-Jacobsen, B.; Gram, J.; Brixen, K.; Jensen, T.K. Incidence and prevalence of nutritional and hereditary rickets in southern Denmark. *Eur. J. Endocrinol.* 2009, *160*, 491–497. [CrossRef] [PubMed]
- Endo, I.; Fukumoto, S.; Ozono, K.; Namba, N.; Inoue, D.; Okazaki, R.; Yamauchi, M.; Sugimoto, T.; Minagawa, M.; Michigami, T.; et al. Nationwide survey of fibroblast growth factor 23 (FGF23)-related hypophosphatemic diseases in Japan: Prevalence, biochemical data and treatment. *Endocr. J.* 2015, *62*, 811–816. [CrossRef]
- 5. Rafaelsen, S.; Johansson, S.; Raeder, H.; Bjerknes, R. Hereditary hypophosphatemia in Norway: A retrospective population-based study of genotypes, phenotypes, and treatment complications. *Eur. J. Endocrinol.* **2016**, 174, 125–136. [CrossRef] [PubMed]
- Shimada, T.; Mizutani, S.; Muto, T.; Yoneya, T.; Hino, R.; Takeda, S.; Takeuchi, Y.; Fujita, T.; Fukumoto, S.; Yamashita, T. Cloning and characterization of FGF23 as a causative factor of tumor-induced osteomalacia. *Proc. Natl. Acad. Sci. USA* 2001, *98*, 6500–6505. [CrossRef]
- Shimada, T.; Hasegawa, H.; Yamazaki, Y.; Muto, T.; Hino, R.; Takeuchi, Y.; Fujita, T.; Nakahara, K.; Fukumoto, S.; Yamashita, T. FGF-23 is a potent regulator of vitamin D metabolism and phosphate homeostasis. *J. Bone Miner. Res.* 2004, 19, 429–435. [CrossRef]
- Shimada, T.; Muto, T.; Urakawa, I.; Yoneya, T.; Yamazaki, Y.; Okawa, K.; Takeuchi, Y.; Fujita, T.; Fukumoto, S.; Yamashita, T. Mutant FGF-23 responsible for autosomal dominant hypophosphatemic rickets is resistant to proteolytic cleavage and causes hypophosphatemia in vivo. *Endocrinology* 2002, 143, 3179–3182. [CrossRef]
- Shimada, T.; Kakitani, M.; Yamazaki, Y.; Hasegawa, H.; Takeuchi, Y.; Fujita, T.; Fukumoto, S.; Tomizuka, K.; Yamashita, T. Targeted ablation of Fgf23 demonstrates an essential physiological role of FGF23 in phosphate and vitamin D metabolism. *J. Clin. Investig.* 2004, 113, 561–568. [CrossRef]

- Shimada, T.; Urakawa, I.; Yamazaki, Y.; Hasegawa, H.; Hino, R.; Yoneya, T.; Takeuchi, Y.; Fujita, T.; Fukumoto, S.; Yamashita, T. FGF-23 transgenic mice demonstrate hypophosphatemic rickets with reduced expression of sodium phosphate cotransporter type IIa. *Biochem. Biophys. Res. Commun.* 2004, *314*, 409–414. [CrossRef]
- 11. Imanishi, Y.; Inaba, M.; Kawata, T.; Nishizawa, Y. Cinacalcet in hyperfunctioning parathyroid diseases. *Ther. Apher. Dial.* **2009**, 13 (Suppl S1), S7–S11. [CrossRef] [PubMed]
- Jonsson, K.B.; Zahradnik, R.; Larsson, T.; White, K.E.; Sugimoto, T.; Imanishi, Y.; Yamamoto, T.; Hampson, G.; Koshiyama, H.; Ljunggren, O.; et al. Fibroblast growth factor 23 in oncogenic osteomalacia and X-linked hypophosphatemia. *N. Engl. J. Med.* 2003, 348, 1656–1663. [CrossRef] [PubMed]
- Yamazaki, Y.; Okazaki, R.; Shibata, M.; Hasegawa, Y.; Satoh, K.; Tajima, T.; Takeuchi, Y.; Fujita, T.; Nakahara, K.; Yamashita, T.; et al. Increased circulatory level of biologically active full-length FGF-23 in patients with hypophosphatemic rickets/osteomalacia. *J. Clin. Endocrinol. Metab.* 2002, *87*, 4957–4960. [CrossRef] [PubMed]
- 14. ADHR-Consortium. Autosomal dominant hypophosphataemic rickets is associated with mutations in FGF23. *Nat. Genet.* **2000**, 26, 345–348. [CrossRef] [PubMed]
- 15. Riminucci, M.; Collins, M.T.; Fedarko, N.S.; Cherman, N.; Corsi, A.; White, K.E.; Waguespack, S.; Gupta, A.; Hannon, T.; Econs, M.J.; et al. FGF-23 in fibrous dysplasia of bone and its relationship to renal phosphate wasting. *J. Clin. Investig.* **2003**, *112*, 683–692. [CrossRef]
- Kobayashi, K.; Imanishi, Y.; Koshiyama, H.; Miyauchi, A.; Wakasa, K.; Kawata, T.; Goto, H.; Ohashi, H.; Koyano, H.M.; Mochizuki, R.; et al. Expression of FGF23 is correlated with serum phosphate level in isolated fibrous dysplasia. *Life Sci.* 2006, 78, 2295–2301. [CrossRef]
- 17. Wolf, M.; Koch, T.A.; Bregman, D.B. Effects of iron deficiency anemia and its treatment on fibroblast growth factor 23 and phosphate homeostasis in women. *J. Bone Miner. Res.* **2013**, *28*, 1793–1803. [CrossRef]
- Vilaca, T.; Velmurugan, N.; Smith, C.; Abrahamsen, B.; Eastell, R. Osteomalacia as a Complication of Intravenous Iron Infusion: A Systematic Review of Case Reports. J. Bone Miner Res. 2022, 37, 1188–1199. [CrossRef]
- Carpenter, T.O.; Imel, E.A.; Holm, I.A.; Jan de Beur, S.M.; Insogna, K.L. A clinician's guide to X-linked hypophosphatemia. J. Bone Miner. Res. 2011, 26, 1381–1388. [CrossRef]
- 20. Carpenter, T.O.; Whyte, M.P.; Imel, E.A.; Boot, A.M.; Hogler, W.; Linglart, A.; Padidela, R.; Van't Hoff, W.; Mao, M.; Chen, C.Y.; et al. Burosumab Therapy in Children with X-Linked Hypophosphatemia. *N. Engl. J. Med.* **2018**, *378*, 1987–1998. [CrossRef]
- Imel, E.A.; Glorieux, F.H.; Whyte, M.P.; Munns, C.F.; Ward, L.M.; Nilsson, O.; Simmons, J.H.; Padidela, R.; Namba, N.; Cheong, H.I.; et al. Burosumab versus conventional therapy in children with X-linked hypophosphataemia: A randomised, active-controlled, open-label, phase 3 trial. *Lancet* 2019, 393, 2416–2427. [CrossRef]
- Lim, R.; Shailam, R.; Hulett, R.; Skrinar, A.; Nixon, A.; Williams, A.; Nixon, M.; Thacher, T.D. Validation of the Radiographic Global Impression of Change (RGI-C) score to assess healing of rickets in pediatric X-linked hypophosphatemia (XLH). *Bone* 2021, 148, 115964. [CrossRef] [PubMed]
- Fukumoto, S.; Ozono, K.; Michigami, T.; Minagawa, M.; Okazaki, R.; Sugimoto, T.; Takeuchi, Y.; Matsumoto, T. Pathogenesis and diagnostic criteria for rickets and osteomalacia–proposal by an expert panel supported by the Ministry of Health, Labour and Welfare, Japan, the Japanese Society for Bone and Mineral Research, and the Japan Endocrine Society. *J. Bone Miner. Metab.* 2015, 33, 467–473. [CrossRef] [PubMed]
- 24. Schutt, S.M.; Schumacher, M.; Holterhus, P.M.; Felgenhauer, S.; Hiort, O. Effect of GH replacement therapy in two male siblings with combined X-linked hypophosphatemia and partial GH deficiency. *Eur. J. Endocrinol.* **2003**, *149*, 317–321. [CrossRef]
- Beck-Nielsen, S.S.; Brusgaard, K.; Rasmussen, L.M.; Brixen, K.; Brock-Jacobsen, B.; Poulsen, M.R.; Vestergaard, P.; Ralston, S.H.; Albagha, O.M.; Poulsen, S.; et al. Phenotype presentation of hypophosphatemic rickets in adults. *Calcif. Tissue Int.* 2010, 87, 108–119. [CrossRef]
- Zivicnjak, M.; Schnabel, D.; Billing, H.; Staude, H.; Filler, G.; Querfeld, U.; Schumacher, M.; Pyper, A.; Schroder, C.; Bramswig, J.; et al. Age-related stature and linear body segments in children with X-linked hypophosphatemic rickets. *Pediatr. Nephrol.* 2011, 26, 223–231. [CrossRef]
- 27. Weglage, J.; Funders, B.; Wilken, B.; Schubert, D.; Schmidt, E.; Burgard, P.; Ullrich, K. Psychological and social findings in adolescents with phenylketonuria. *Eur. J. Pediatr.* **1992**, 151, 522–525. [CrossRef]
- 28. Makitie, O.; Doria, A.; Kooh, S.W.; Cole, W.G.; Daneman, A.; Sochett, E. Early treatment improves growth and biochemical and radiographic outcome in X-linked hypophosphatemic rickets. *J. Clin. Endocrinol. Metab.* **2003**, *88*, 3591–3597. [CrossRef]
- 29. Wilson, D.M.; Lee, P.D.; Morris, A.H.; Reiter, E.O.; Gertner, J.M.; Marcus, R.; Quarmby, V.E.; Rosenfeld, R.G. Growth hormone therapy in hypophosphatemic rickets. *Am. J. Dis. Child.* **1991**, *145*, 1165–1170. [CrossRef]
- 30. Baroncelli, G.I.; Bertelloni, S.; Ceccarelli, C.; Saggese, G. Effect of growth hormone treatment on final height, phosphate metabolism, and bone mineral density in children with X-linked hypophosphatemic rickets. *J. Pediatr.* 2001, *138*, 236–243. [CrossRef]
- 31. Petje, G.; Meizer, R.; Radler, C.; Aigner, N.; Grill, F. Deformity correction in children with hereditary hypophosphatemic rickets. *Clin. Orthop. Relat. Res.* **2008**, *466*, 3078–3085. [CrossRef] [PubMed]
- 32. Horn, A.; Wright, J.; Bockenhauer, D.; Van't Hoff, W.; Eastwood, D.M. The orthopaedic management of lower limb deformity in hypophosphataemic rickets. *J. Child. Orthop.* **2017**, *11*, 298–305. [CrossRef] [PubMed]
- Ito, N.; Kang, H.G.; Nishida, Y.; Evins, A.; Skrinar, A.; Cheong, H.I. Burden of disease of X-linked hypophosphatemia in Japanese and Korean patients: A cross-sectional survey. *Endocr. J.* 2022, 69, 373–383. [CrossRef] [PubMed]

- Skrinar, A.; Dvorak-Ewell, M.; Evins, A.; Macica, C.; Linglart, A.; Imel, E.A.; Theodore-Oklota, C.; San Martin, J. The Lifelong Impact of X-Linked Hypophosphatemia: Results From a Burden of Disease Survey. J. Endocr. Soc. 2019, 3, 1321–1334. [CrossRef] [PubMed]
- Seefried, L.; Smyth, M.; Keen, R.; Harvengt, P. Burden of disease associated with X-linked hypophosphataemia in adults: A systematic literature review. Osteoporos. Int. 2021, 32, 7–22. [CrossRef]
- Mindler, G.T.; Kranzl, A.; Stauffer, A.; Kocijan, R.; Ganger, R.; Radler, C.; Haeusler, G.; Raimann, A. Lower Limb Deformity and Gait Deviations Among Adolescents and Adults With X-Linked Hypophosphatemia. *Front. Endocrinol.* 2021, 12, 754084. [CrossRef]
- Veilleux, L.N.; Cheung, M.; Ben Amor, M.; Rauch, F. Abnormalities in muscle density and muscle function in hypophosphatemic rickets. J. Clin. Endocrinol. Metab. 2012, 97, E1492–E1498. [CrossRef]
- 38. Baia, L.C.; Heilberg, I.P.; Navis, G.; de Borst, M.H.; NIGRAM investigators. Phosphate and FGF-23 homeostasis after kidney transplantation. *Nat. Rev. Nephrol.* **2015**, *11*, 656–666. [CrossRef]
- Ambuhl, P.M.; Meier, D.; Wolf, B.; Dydak, U.; Boesiger, P.; Binswanger, U. Metabolic aspects of phosphate replacement therapy for hypophosphatemia after renal transplantation: Impact on muscular phosphate content, mineral metabolism, and acid/base homeostasis. Am. J. Kidney Dis. 1999, 34, 875–883. [CrossRef]
- Chesher, D.; Oddy, M.; Darbar, U.; Sayal, P.; Casey, A.; Ryan, A.; Sechi, A.; Simister, C.; Waters, A.; Wedatilake, Y.; et al. Outcome of adult patients with X-linked hypophosphatemia caused by PHEX gene mutations. *J. Inherit. Metab. Dis.* 2018, 41, 865–876. [CrossRef]
- Kato, H.; Koga, M.; Kinoshita, Y.; Taniguchi, Y.; Kobayashi, H.; Fukumoto, S.; Nangaku, M.; Makita, N.; Ito, N. Incidence of Complications in 25 Adult Patients With X-linked Hypophosphatemia. *J. Clin. Endocrinol. Metab.* 2021, 106, e3682–e3692. [CrossRef] [PubMed]
- 42. Berndt, M.; Ehrich, J.H.; Lazovic, D.; Zimmermann, J.; Hillmann, G.; Kayser, C.; Prokop, M.; Schirg, E.; Siegert, B.; Wolff, G.; et al. Clinical course of hypophosphatemic rickets in 23 adults. *Clin. Nephrol.* **1996**, *45*, 33–41.
- 43. Reid, I.R.; Hardy, D.C.; Murphy, W.A.; Teitelbaum, S.L.; Bergfeld, M.A.; Whyte, M.P. X-linked hypophosphatemia: A clinical, biochemical, and histopathologic assessment of morbidity in adults. *Medicine* **1989**, *68*, 336–352. [CrossRef]
- Rosenthall, L. DEXA bone densitometry measurements in adults with X-linked hypophosphatemia. *Clin. Nucl. Med.* 1993, 18, 564–566. [CrossRef]
- 45. Marie, P.J.; Glorieux, F.H. Bone histomorphometry in asymptomatic adults with hereditary hypophosphatemic vitamin D-resistant osteomalacia. *Metab. Bone Dis. Relat. Res.* **1982**, *4*, 249–253. [CrossRef]
- 46. NIH Consensus Development Panel on Osteoporosis Prevention, Diagnosis, and Therapy. Osteoporosis prevention, diagnosis, and therapy. *JAMA* 2001, 285, 785–795. [CrossRef]
- Liu, X.S.; Stein, E.M.; Zhou, B.; Zhang, C.A.; Nickolas, T.L.; Cohen, A.; Thomas, V.; McMahon, D.J.; Cosman, F.; Nieves, J.; et al. Individual trabecula segmentation (ITS)-based morphological analyses and microfinite element analysis of HR-pQCT images discriminate postmenopausal fragility fractures independent of DXA measurements. *J. Bone Miner. Res.* 2012, 27, 263–272. [CrossRef]
- Colares Neto, G.P.; Pereira, R.M.; Alvarenga, J.C.; Takayama, L.; Funari, M.F.; Martin, R.M. Evaluation of bone mineral density and microarchitectural parameters by DXA and HR-pQCT in 37 children and adults with X-linked hypophosphatemic rickets. *Osteoporos. Int.* 2017, 28, 1685–1692. [CrossRef]
- 49. Fanconi, A.; Fischer, J.A.; Prader, A. Serum parathyroid hormone concentrations in hypophosphataemic vitamin D resistant rickets. *Helv Paediatr. Acta* **1974**, *29*, 187–194.
- 50. Ivanovic-Zuvic, D.; Santander, M.J.; Jimenez, M.; Novoa, I.; Winter, M.; Florenzano, P. Characterization of otologic involvement in patients with X-Linked Hypophosphatemia. *Clin. Otolaryngol.* **2021**, *46*, 1251–1256. [CrossRef]
- 51. Glorieux, F.H.; Marie, P.J.; Pettifor, J.M.; Delvin, E.E. Bone response to phosphate salts, ergocalciferol, and calcitriol in hypophosphatemic vitamin D-resistant rickets. *N. Engl. J. Med.* **1980**, *303*, 1023–1031. [CrossRef]
- Costa, T.; Marie, P.J.; Scriver, C.R.; Cole, D.E.; Reade, T.M.; Nogrady, B.; Glorieux, F.H.; Delvin, E.E. X-linked hypophosphatemia: Effect of calcitriol on renal handling of phosphate, serum phosphate, and bone mineralization. *J. Clin. Endocrinol. Metab.* 1981, 52, 463–472. [CrossRef]
- 53. Harrell, R.M.; Lyles, K.W.; Harrelson, J.M.; Friedman, N.E.; Drezner, M.K. Healing of bone disease in X-linked hypophosphatemic rickets/osteomalacia. Induction and maintenance with phosphorus and calcitriol. *J. Clin. Investig.* **1985**, 75, 1858–1868. [CrossRef]
- 54. Sullivan, W.; Carpenter, T.; Glorieux, F.; Travers, R.; Insogna, K. A prospective trial of phosphate and 1,25-dihydroxyvitamin D3 therapy in symptomatic adults with X-linked hypophosphatemic rickets. *J. Clin. Endocrinol. Metab.* **1992**, *75*, 879–885.
- Jin, C.; Zhang, C.; Ni, X.; Zhao, Z.; Xu, L.; Wu, B.; Chi, Y.; Jiajue, R.; Jiang, Y.; Wang, O.; et al. The efficacy and safety of different doses of calcitriol combined with neutral phosphate in X-linked hypophosphatemia: A prospective study. *Osteoporos. Int.* 2022, 33, 1385–1395. [CrossRef]
- Verge, C.F.; Lam, A.; Simpson, J.M.; Cowell, C.T.; Howard, N.J.; Silink, M. Effects of therapy in X-linked hypophosphatemic rickets. N. Engl. J. Med. 1991, 325, 1843–1848. [CrossRef]
- 57. DeLacey, S.; Liu, Z.; Broyles, A.; El-Azab, S.A.; Guandique, C.F.; James, B.C.; Imel, E.A. Hyperparathyroidism and parathyroidectomy in X-linked hypophosphatemia patients. *Bone* **2019**, *127*, 386–392. [CrossRef]

- Lecoq, A.L.; Chaumet-Riffaud, P.; Blanchard, A.; Dupeux, M.; Rothenbuhler, A.; Lambert, B.; Durand, E.; Boros, E.; Briot, K.; Silve, C.; et al. Hyperparathyroidism in Patients With X-Linked Hypophosphatemia. *J. Bone Miner. Res.* 2020, 35, 1263–1273. [CrossRef]
- Yamazaki, Y.; Tamada, T.; Kasai, N.; Urakawa, I.; Aono, Y.; Hasegawa, H.; Fujita, T.; Kuroki, R.; Yamashita, T.; Fukumoto, S.; et al. Anti-FGF23 neutralizing antibodies show the physiological role and structural features of FGF23. *J. Bone Miner. Res.* 2008, 23, 1509–1518. [CrossRef]
- Aono, Y.; Yamazaki, Y.; Yasutake, J.; Kawata, T.; Hasegawa, H.; Urakawa, I.; Fujita, T.; Wada, M.; Yamashita, T.; Fukumoto, S.; et al. Therapeutic effects of anti-FGF23 antibodies in hypophosphatemic rickets/osteomalacia. *J. Bone Miner. Res.* 2009, 24, 1879–1888. [CrossRef]
- Aono, Y.; Hasegawa, H.; Yamazaki, Y.; Shimada, T.; Fujita, T.; Yamashita, T.; Fukumoto, S. Anti-FGF-23 neutralizing antibodies ameliorate muscle weakness and decreased spontaneous movement of Hyp mice. *J. Bone Miner. Res.* 2011, 26, 803–810. [CrossRef] [PubMed]
- Padidela, R.; Whyte, M.P.; Glorieux, F.H.; Munns, C.F.; Ward, L.M.; Nilsson, O.; Portale, A.A.; Simmons, J.H.; Namba, N.; Cheong, H.I.; et al. Patient-Reported Outcomes from a Randomized, Active-Controlled, Open-Label, Phase 3 Trial of Burosumab Versus Conventional Therapy in Children with X-Linked Hypophosphatemia. *Calcif. Tissue Int.* 2021, 108, 622–633. [CrossRef]
- 63. Imanishi, Y.; Ito, N.; Rhee, Y.; Takeuchi, Y.; Shin, C.S.; Takahashi, Y.; Onuma, H.; Kojima, M.; Kanematsu, M.; Kanda, H.; et al. Interim Analysis of a Phase 2 Open-Label Trial Assessing Burosumab Efficacy and Safety in Patients With Tumor-Induced Osteomalacia. *J. Bone Miner. Res.* 2021, *36*, 262–270. [CrossRef] [PubMed]
- 64. Jan de Beur, S.M.; Miller, P.D.; Weber, T.J.; Peacock, M.; Insogna, K.; Kumar, R.; Rauch, F.; Luca, D.; Cimms, T.; Roberts, M.S.; et al. Burosumab for the Treatment of Tumor-Induced Osteomalacia. *J. Bone Miner. Res.* **2021**, *36*, 627–635. [CrossRef] [PubMed]
- Carpenter, T.O.; Imel, E.A.; Ruppe, M.D.; Weber, T.J.; Klausner, M.A.; Wooddell, M.M.; Kawakami, T.; Ito, T.; Zhang, X.; Humphrey, J.; et al. Randomized trial of the anti-FGF23 antibody KRN23 in X-linked hypophosphatemia. *J. Clin. Investig.* 2014, 124, 1587–1597. [CrossRef] [PubMed]
- 66. Zhang, X.; Imel, E.A.; Ruppe, M.D.; Weber, T.J.; Klausner, M.A.; Ito, T.; Vergeire, M.; Humphrey, J.; Glorieux, F.H.; Portale, A.A.; et al. Pharmacokinetics and pharmacodynamics of a human monoclonal anti-FGF23 antibody (KRN23) in the first multiple ascending-dose trial treating adults with X-linked hypophosphatemia. *J. Clin. Pharmacol.* **2016**, *56*, 176–185. [CrossRef]
- 67. Zhang, X.; Peyret, T.; Gosselin, N.H.; Marier, J.F.; Imel, E.A.; Carpenter, T.O. Population pharmacokinetic and pharmacodynamic analyses from a 4-month intradose escalation and its subsequent 12-month dose titration studies for a human monoclonal anti-FGF23 antibody (KRN23) in adults with X-linked hypophosphatemia. *J. Clin. Pharmacol.* **2016**, *56*, 429–438. [CrossRef]
- Imel, E.A.; Zhang, X.; Ruppe, M.D.; Weber, T.J.; Klausner, M.A.; Ito, T.; Vergeire, M.; Humphrey, J.S.; Glorieux, F.H.; Portale, A.A.; et al. Prolonged Correction of Serum Phosphorus in Adults With X-Linked Hypophosphatemia Using Monthly Doses of KRN23. J. Clin. Endocrinol. Metab. 2015, 100, 2565–2573. [CrossRef]
- 69. Ruppe, M.D.; Zhang, X.; Imel, E.A.; Weber, T.J.; Klausner, M.A.; Ito, T.; Vergeire, M.; Humphrey, J.S.; Glorieux, F.H.; Portale, A.A.; et al. Effect of four monthly doses of a human monoclonal anti-FGF23 antibody (KRN23) on quality of life in X-linked hypophos-phatemia. *Bone Rep.* **2016**, *5*, 158–162. [CrossRef]
- 70. Insogna, K.L.; Briot, K.; Imel, E.A.; Kamenicky, P.; Ruppe, M.D.; Portale, A.A.; Weber, T.; Pitukcheewanont, P.; Cheong, H.I.; Jan de Beur, S.; et al. A Randomized, Double-Blind, Placebo-Controlled, Phase 3 Trial Evaluating the Efficacy of Burosumab, an Anti-FGF23 Antibody, in Adults With X-Linked Hypophosphatemia: Week 24 Primary Analysis. *J. Bone Miner. Res.* 2018, 33, 1383–1393. [CrossRef]
- Portale, A.A.; Carpenter, T.O.; Brandi, M.L.; Briot, K.; Cheong, H.I.; Cohen-Solal, M.; Crowley, R.; Jan De Beur, S.; Eastell, R.; Imanishi, Y.; et al. Continued Beneficial Effects of Burosumab in Adults with X-Linked Hypophosphatemia: Results from a 24-Week Treatment Continuation Period After a 24-Week Double-Blind Placebo-Controlled Period. *Calcif. Tissue Int.* 2019, 105, 271–284. [CrossRef] [PubMed]
- 72. Briot, K.; Portale, A.A.; Brandi, M.L.; Carpenter, T.O.; Cheong, H.I.; Cohen-Solal, M.; Crowley, R.K.; Eastell, R.; Imanishi, Y.; Ing, S.; et al. Burosumab treatment in adults with X-linked hypophosphataemia: 96-week patient-reported outcomes and ambulatory function from a randomised phase 3 trial and open-label extension. *RMD Open* **2021**, *7*, e001714. [CrossRef]
- 73. Insogna, K.L.; Rauch, F.; Kamenicky, P.; Ito, N.; Kubota, T.; Nakamura, A.; Zhang, L.; Mealiffe, M.; San Martin, J.; Portale, A.A. Burosumab Improved Histomorphometric Measures of Osteomalacia in Adults with X-Linked Hypophosphatemia: A Phase 3, Single-Arm, International Trial. *J. Bone Miner. Res.* 2019, 34, 2183–2191. [CrossRef] [PubMed]
- 74. Fratzl-Zelman, N.; Hartmann, M.A.; Gamsjaeger, S.; Rokidi, S.; Paschalis, E.P.; Blouin, S.; Zwerina, J. Bone matrix mineralization and response to burosumab in adult patients with X -linked hypophosphatemia: Results from the phase 3, single-arm international trial. *J. Bone Miner. Res.*. 2022 in press. [CrossRef] [PubMed]
- Linglart, A.; Biosse-Duplan, M.; Briot, K.; Chaussain, C.; Esterle, L.; Guillaume-Czitrom, S.; Kamenicky, P.; Nevoux, J.; Prie, D.; Rothenbuhler, A.; et al. Therapeutic management of hypophosphatemic rickets from infancy to adulthood. *Endocr. Connect.* 2014, 3, R13–R30. [CrossRef] [PubMed]