

Semiautomated Workflow for Clinically Streamlined Glioma Parametric Response Mapping

Lauren Keith¹, Brian D. Ross², Craig J. Galbán², Gary D. Luker², Stefanie Galbán², Binsheng Zhao³, Xiaotao Guo³, Thomas L. Chenevert², and Benjamin A. Hoff²

¹Imbio, LLC, Minneapolis, Minnesota; ²Department of Radiology, Center for Molecular Imaging, University of Michigan, Ann Arbor, Michigan; and ³Department of Radiology, Columbia University College of Physicians and Surgeons, New York, New York

Corresponding Author:

Benjamin A. Hoff, PhD

Research Investigator, Department of Radiology,
Center for Molecular Imaging,
University of Michigan School of Medicine,
109 Zina Pitcher Place, Ann Arbor, MI 48109-2200;
E-mail: bahoff@med.umich.edu

Key Words: parametric response mapping, diffusion, glioma

Abbreviations: Parametric response mapping (PRM), PRM of apparent diffusion coefficient maps (PRM_{ADC}), magnetic resonance imaging (MRI), region of interest (ROI), volume of interest (VOI), apparent diffusion coefficient (ADC), diffusion-weighted imaging (DWI), glioblastoma multiforme (GBM), contrast-enhanced T1-weighted MRI (T1+C), fluid-attenuated inversion recovery (FLAIR), 3-dimensional (3D), Dice coefficient of similarity (DCS), picture archive and communication system (PACS), receiver operator curve (ROC)

ABSTRACT

Management of glioblastoma multiforme remains a challenging problem despite recent advances in targeted therapies. Timely assessment of therapeutic agents is hindered by the lack of standard quantitative imaging protocols for determining targeted response. Clinical response assessment for brain tumors is determined by volumetric changes assessed at 10 weeks post-treatment initiation. Further, current clinical criteria fail to use advanced quantitative imaging approaches, such as diffusion and perfusion magnetic resonance imaging. Development of the parametric response mapping (PRM) applied to diffusion-weighted magnetic resonance imaging has provided a sensitive and early biomarker of successful cytotoxic therapy in brain tumors while maintaining a spatial context within the tumor. Although PRM provides an earlier readout than volumetry and sometimes greater sensitivity compared with traditional whole-tumor diffusion statistics, it is not routinely used for patient management; an automated and standardized software for performing the analysis and for the generation of a clinical report document is required for this. We present a semiautomated and seamless workflow for image coregistration, segmentation, and PRM classification of glioblastoma multiforme diffusion-weighted magnetic resonance imaging scans. The software solution can be integrated using local hardware or performed remotely in the cloud while providing connectivity to existing picture archive and communication systems. This is an important step toward implementing PRM analysis of solid tumors in routine clinical practice.

INTRODUCTION

Patients with glioblastoma multiforme (GBM), ~15% of primary brain and central nervous system tumors and 46% of malignant brain and central nervous system tumors, face a dismal prognosis with a 1-year survival rate of 37%, dropping to 15% for a 2-year survival rate (1, 2). The current standard of treatment includes surgical resection followed by radiation therapy with concomitant administration of temozolomide. Despite the use of aggressive therapies, recurrence rate remains very high and patients undergo multiple rounds of chemotherapy and radiation therapy in an attempt to control local tumor growth (3). There remains significant interest in the development of therapies targeting unique oncogenic signaling pathways; therefore, robust methods for quantifying their efficacy are urgently required (4).

Magnetic resonance imaging (MRI) is the standard clinical method to monitor the extent of disease and the efficacy of

treatment in patients with GBM. Determination of therapeutic response using the Macdonald criteria, the current standard of care, relies heavily on measurements of tumor dimensional changes 1 month following the conclusion of a complete treatment protocol, often 10–12 weeks after the commencement of therapy (5–7). This volumetric response is measured on serial contrast-enhanced T1-weighted (T1+C) magnetic resonance images, relying heavily on the radiologist's discernment of often-subtle characteristics of tumor margins. Defining tumor margins is complicated further by pseudoprogression, a phenomenon that occurs in up to two-thirds of patients treated with radiation therapy and concomitant administration of temozolomide within 3 months of completing therapy (7, 8). Treatment with these and other agents damages normal brain parenchyma, producing contrast enhancement and increased T2-weighted or fluid-attenuated inversion recovery (FLAIR) signal beyond the actual margins of the tumor. Current imaging sequences cannot

reliably distinguish pseudoprogression from actual GBM progression. More recently, the Response Assessment in Neuro-Oncology Working Group proposed modifications in the response criteria for GBM to include stratification of nonenhancing lesions based on T2-weighted or FLAIR MRI (7). Although Response Assessment in Neuro-Oncology has advanced the assessment of glioma response to therapy, quantitative imaging approaches remain underutilized in the routine clinical setting.

Diffusion-weighted imaging (DWI) is an MRI technique that is sensitive to the microenvironmental mobility of water in tissues. Resulting apparent diffusion coefficients (ADCs) have been shown to inversely correlate with tumor cellular density in gliomas (9-12) and a variety of other tumor types (13-21). One of the earliest manifestations of a successful cytotoxic therapy is disruption of the cell membrane and overall integrity of tumor cells, resulting in decreased cellular density (22, 23) and thus a corresponding increase in ADCs. Because molecular and cellular changes precede gross tumor volume changes, DWI has the potential to provide an earlier biomarker of treatment response for management of patients with cancer, which has been confirmed in many studies (9, 12, 24-30). Longitudinal comparisons of tumor ADC have traditionally focused on mean tumor values at each time point. However, spatially varying intratumor heterogeneity of response has been observed as a major confounding factor in individual patient assessment (31-33). The continuing development of image-processing algorithms, such as the voxel-based parametric response mapping (PRM), offers improved opportunities for more sensitive characterization of disease and response (10, 34, 35).

PRM is an image analysis approach that uses spatially aligned, longitudinal images to classify response in a voxel-wise manner, resulting in improved sensitivity over volumetric measurements, particularly in the case of spatially dependent heterogeneous changes occurring in underlying imaging metrics during therapy. PRM of apparent diffusion coefficient maps (PRM_{ADC}, previously known as the functional diffusion map) provides an early biomarker of treatment response in high-grade gliomas (34, 36) and maintains spatial context in the form of the classification map. PRM methods rely on accurate image segmentation and coregistration (31, 37), but the workflow remains time-intensive involving multiple custom algorithms. Experienced radiologists generally delineate regions of interest (ROIs) manually. However, this practice is both subjective and extremely time-consuming, particularly when performed on multiple slices spanning the tumor on high-resolution images to construct a volume of interest (VOI) (38). Routine implementation of PRM in clinical practice will require a user-friendly interface and automation to aid in significant clinical adoption.

Herein we have developed and evaluated a semiautomated PRM_{ADC} workflow and compared results with previously published data (12). The presented workflow was designed to enable practical implementation and use of PRM_{ADC} in the time-constrained clinical environment. We also highlight the potential for full automation of this image analysis method. Furthermore, this technology can be accessed through cloud-based servers, providing clinicians with a PRM summary statistical report to be

used in clinical management but without the need for installing or maintaining local software and computing power. Overall, results present a software solution that provides a robust and semiautomated workflow, allowing for the evaluation of glioma therapy response using PRM_{ADC}.

METHODS

Patients and Therapy

Patient imaging data were acquired previously as a prospective study evaluating PRM_{ADC} as an imaging biomarker for glioma treatment response (12). 60 patients with high-grade gliomas undergoing chemo-radiotherapy were enrolled in the study.

Radiotherapy was delivered using 3-dimensional (3D) conformal therapy or intensity-modulated radiotherapy with at least 6-MV photons. Standard technique included a 2.0- to 2.5-cm margin on either the enhancing region on gadolinium-enhanced scans or the abnormal signal on T2-weighted scans to 46–50 Gy, with the gross tumor treated to a final median dose of 70 Gy in 6–7 weeks. 21 of these patients were treated on a phase 2 protocol of high-dose (60 Gy) radiation therapy with concurrent administration of temozolomide, dependent on clinical circumstances. Traditional radiologic response was assessed at week 10 by an experienced neuro-radiologist using the Macdonald criteria.

Imaging

Diffusion and standard anatomical MRI (FLAIR), T2-weighted, and gadolinium-enhanced T1-weighted (T1+C) images were acquired 1 week before and 1, 3, and 10 weeks after the commencement of radiation therapy with follow-up acquisitions every 2–3 months. Diffusion imaging was accomplished using a single-shot spin-echo echo-planar imaging protocol with diffusion weighting in 3 directions. MRI acquisitions were performed using 1 of the following 2 systems:

- (1) 1.5 T MRI (n = 45; General Electric; Waukesha, Wisconsin).
- (2) Achieva 3 T MRI (n = 15; Philips; Best, The Netherlands).

Acquisition parameters were as follows:

- 24 axial slices, 6-mm thick, 22 cm of field of view, 128² matrix (voxel = 17.7 mm³), repetition time = 10 000 milliseconds, echo time = 71–100 milliseconds, and 1 average, with b values of 0 and 1000 s/mm².
- 28 axial slices, 4-mm thick, 24 cm of field of view, 128² matrix (voxel = 14 mm³), repetition time = 2636 milliseconds, echo time = 46 milliseconds, and b values of 0 (1 average) and 1000 s/mm² (2 averages).

Parallel imaging (sensitivity encoding factor 3) was used at 3 T to reduce spatial distortion. The diffusion images for the 3 orthogonal directions were combined to calculate an ADC map.

ADC maps were calculated using the standard mono-exponential model: $ADC = \frac{\ln(S_1/S_2)}{b_2 - b_1}$, where S_1 is the image with b

value $b_1 = 0 \text{ s/mm}^2$ and S_2 is the image with b value $b_2 = 1000 \text{ s/mm}^2$. The diffusion-weighted images for the 3 orthogonal directions were combined to form S_2 .

Semiautomated Tissue Segmentation

The semiautomated segmentation algorithm uses a combination of region-based active contours and level-set approaches (39, 40). The algorithm is initialized with a user-defined seed ROI, consisting of a rough outline of the tumor on a single slice, where the tumor has a relatively large area. Completely automated segmentation is then performed, extending the VOI to cover the full 3D tumor volume. Segmentations of contrast-enhancing tumor using T1+C images were used for analysis.

Seed ROIs were generated by a 2-dimensional binary dilation ($3\times$) of a given slice from a radiologist-drawn VOI around the contrast-enhancing region of the tumor (compare “Manual” and “Seed” example images in Figure 3). For a given image, multiple seed ROIs were generated in this way to test the sensitivity of the segmentation algorithm to seed ROI identification. 737 seed ROIs were generated from 51 patients, each with 2 imaging time points (pretreatment and post-treatment).

For each patient and time point, the seed ROI that yielded the optimal similarity was identified. Reproducibility of the segmentation was explored by applying a 1-voxel shift in each direction of this optimal seed ROI. For this analysis, shifted-seed segmentation volumes were compared with optimal seed segmentation volumes. Direct visual comparison of the segmentation volumes was also performed.

For PRM processing of 27 data sets, a $3\times$ binary dilation on a single central slice of the provided VOI was used as a seed ROI for this algorithm, as mentioned above. For the remaining 15 data sets, seed ROIs were manually drawn on a central slice through the tumor.

Automated Coregistration

An algorithm for nonlinear registration of serially acquired multimodal MRI images was developed which uses a 3-step

process to register the baseline and follow-up anatomical images. The first step is a 3D block-matching algorithm with an intensity-based similarity metric that provides a global affine transformation. The second step uses a normalized mutual information metric and a B-spline interpolator to perform local registration of a down-sampled data set. Down-sampling is performed to increase the computational speed of the coarse, local registration. The control points for the B-spline interpolator are placed in a uniform grid with a spacing equal to 6 voxels. A bending energy penalty term is included to enforce a smooth solution. The final stage repeats the normalized mutual information and the B-spline local registration process with a full-resolution data set and a penalty term on the determinants of the Jacobian of the transformation are enforced to ensure a smooth transformation. The objective of this approach is to spatially align all serial imaging data to the pretreatment T1+C scan, referred to as the reference scan. In brief, serial T1+C images are spatially aligned, and the transformation matrix calculated is used to transform all post-ADC maps to the reference scan.

Automated Parametric Response Mapping

The PRM analysis was performed following previously described methods. In brief, each voxel inside a VOI was categorized by the change in an ADC value (ΔADC) into 1 of 3 classifications: $\Delta\text{ADC} > 55 \times 10^{-5} \text{ mm}^2/\text{s}$ (red, “increased ADC”); $\Delta\text{ADC} < -55 \times 10^{-5} \text{ mm}^2/\text{s}$ (blue, “decreased ADC”); and $-55 \times 10^{-5} \text{ mm}^2/\text{s} < \Delta\text{ADC} < +55 \times 10^{-5} \text{ mm}^2/\text{s}$ (green, “unchanged ADC”). These threshold values were empirically determined as the 95% confidence intervals from normal contralateral brain tissues (34). The percentage fractional tumor volume for each of these categories is quantified and reported as a metric of response ($\text{PRM}_{\text{ADC}+}$, $\text{PRM}_{\text{ADC}-}$, and $\text{PRM}_{\text{ADC}0}$, respectively).

Two separate tests were conducted to demonstrate the proposed workflow using previously published imaging data. First, segmentations on preregistered images were generated using semiautomated algorithms and compared against manual segmentations generated previously by experienced radiologists.

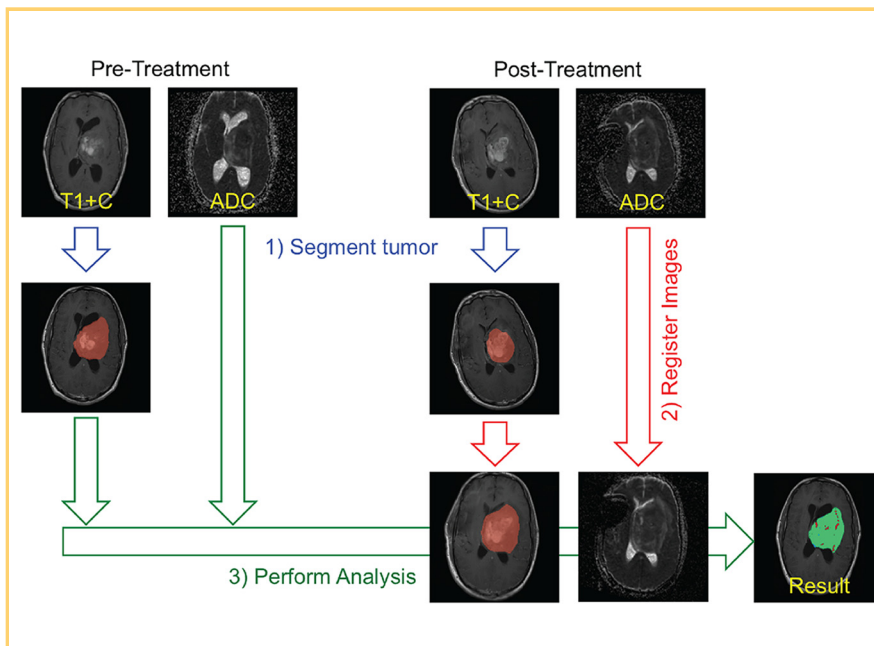

Figure 1. Software workflow is presented for processing and analysis of serial glioma diffusion data for parametric response mapping of apparent diffusion coefficients maps (PRM_{ADC}). Images are first processed to generate an apparent diffusion coefficient (ADC) map and tumor segmentation. Then, follow-up images are spatially aligned with baseline images. Once ADC maps are aligned, they are further processed into a parametric response map, consisting of 3-voxel classifications: increased, decreased and unchanged ADC. Summary statistics for clinical evaluation consist of the tumor-relative volume of each classification as well as mean ADC at each time point.

imbio MR PRM GLIOMA CLASSIFICATION

version 0.9

NAME: **John Doe**
PATIENT ID: **JD456**

SEX: **Male**
AGE: **99**

BASELINE DATE: **January 1, 2000**
FOLLOW-UP DATE: **January 22, 2000**

PRM RESULTS



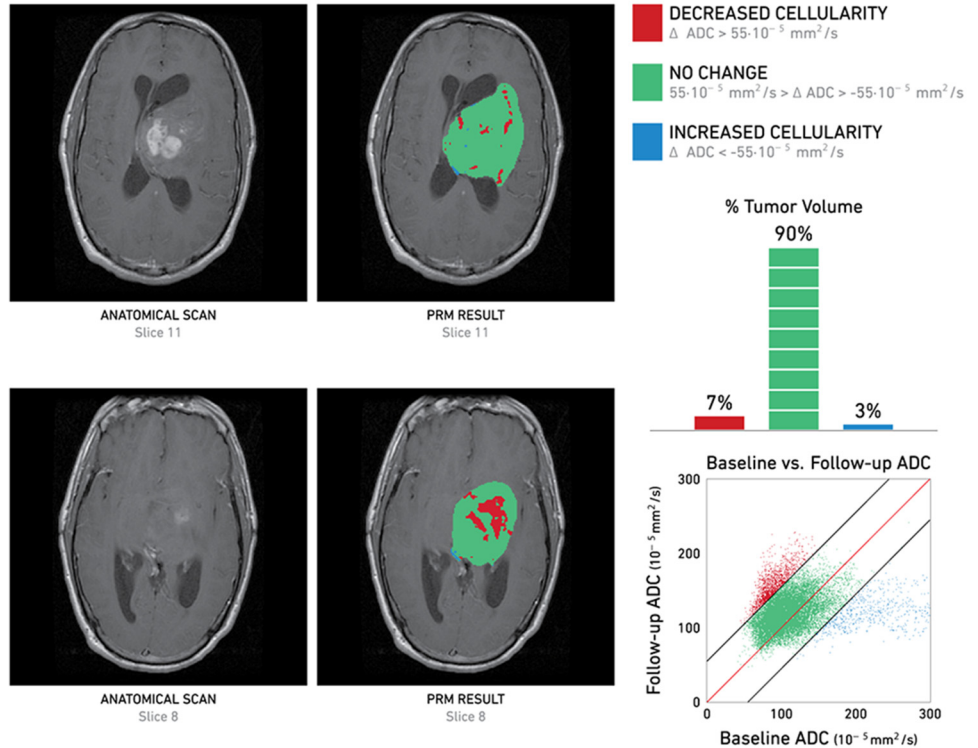

OTHER MEASUREMENTS

TIMEPOINT	MEAN TUMOR ADC	TUMOR VOLUME
Baseline	$110 \cdot 10^{-5} \text{ mm}^2/\text{s}$	5.376 cm^3
Follow-up	$121 \cdot 10^{-5} \text{ mm}^2/\text{s}$	7.618 cm^3

SERIES SENT TO PACS

TYPE OF SERIES	STUDY DATE	STUDY ID	SERIES DESCRIPTION
RGB Overlay	January 22, 2000	12345	MR PRM Glioma Classification v0.9
Baseline Tumor Segmentation	January 1, 2000	67890	Automatic Tumor Segmentation v0.9
Follow-up Tumor Segmentation	January 22, 2000	12345	Automatic Tumor Segmentation v0.9

Report created on May 9, 2016

Imbio software is currently limited by Federal law to investigational use.

Figure 2. Example final report of parametric response mapping (PRM) results from the online software platform. This provides PRM-relative volumes as summary statistics along with key PRM overlays and scatterplot for insight into distribution patterns and spatial context. In addition, measures of mean tumor ADC and tumor volume are provided.

This study used 49 coregistered patient data sets provided by the institution. Second, original imaging data were used directly from the institution's picture archive and communication system (PACS) and processed with the fully semiautomated workflow (segmentation, registration, and PRM). This study used 40 of the previously studied patients because of limitations querying all the required retrospective data from the PACS.

Statistics

Segmentation comparisons were performed using the Dice coefficient of similarity (DCS), with values ranging from 0 (not at all similar) to 1 (exactly the same). Receiver operator curve (ROC) analysis was performed to evaluate the predictive value of PRM_{ADC} for projecting patient 1-year survival post diagnosis.

RESULTS

Semiautomated Workflow

An optimized workflow was developed for the PRM analysis of quantitative diffusion maps for glioma response assessment (Figure 1). First, a semiautomated segmentation algorithm allows for fast and objective delineation of tumor volumes at baseline and follow-up based on contrast-enhancing tumor (T1+C). Next, follow-up T1+C images were automatically coregistered to baseline T1+C. The resulting transformation was then applied to the calculated ADC maps. Individual voxels were then classified based on predetermined thresholds, generating relative volumes for each classification as a summary statistic, as well as a PRM map displayed as a color overlay on anatomical images.

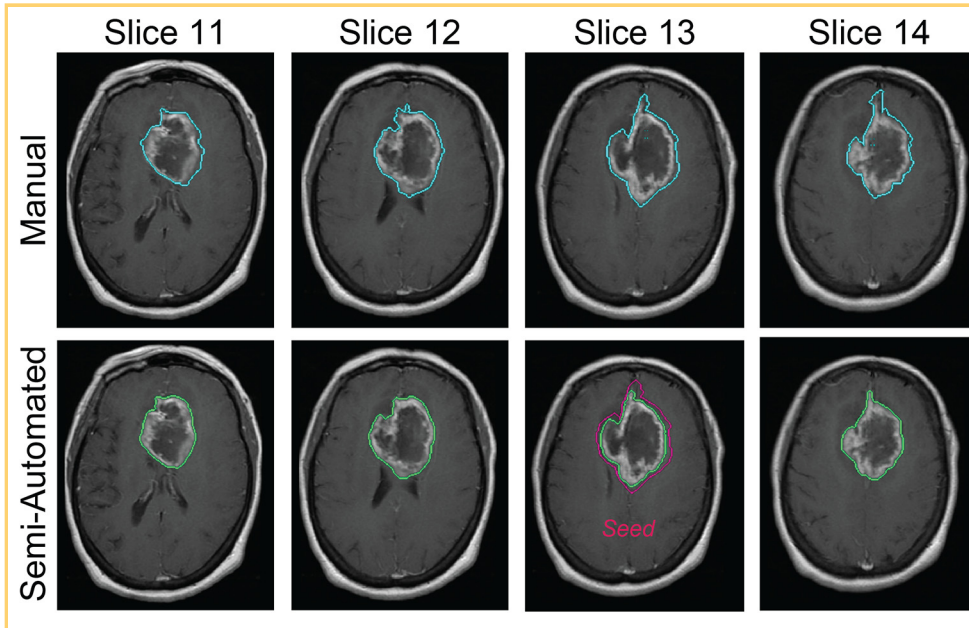

Figure 3. An example of automated segmentation reveals good agreement with the original manual segmentation. Manual segmentations drawn by an experienced radiologist are shown in the top row and semiautomated segmentation results in the second row. Generation of the semi-automated VOI began with the single-slice seed ROI shown in the bottom row (slice 13).

Implementation of this workflow could be accomplished by locally installed software or cloud-based servers with access through a browser, and this workflow includes connectivity to PACS storage. This flexibility will allow users access to PRM algorithms without the need for purchasing expensive, high-performance computers. The output display (ie, PRM report) is designed to maximize the relevant information for the user in a succinct manner that is easy to read (Figure 2). In addition to the PRM_{ADC}-relative volumes, the final generated report presents tumor-central slices with color PRM overlaid, the scatterplot that represents the distribution of ADC values from all voxels contained within the segmented tumor, and mean tumor ADC and tumor volume values from both time points. The output also includes a Digital Imaging and Communications in Medicine series of the full pretreatment T1+C volume with the color PRM results overlaid, downloaded directly to a PACS.

Segmentation Evaluation

Manual delineation of the tumor volume by an experienced radiologist is time-intensive and subjective, often leading to interoperator variation (41). This has motivated the development of semiautomated and fully automated algorithms to provide fast and objective hands-off delineation of tumor volumes. Semiautomated segmentations used in the current PRM platform were consistently well placed, showing good agreement with manual segmentations (Figure 3). The location of a seed ROI (cyan line) for the illustrative example in Figure 3 was accomplished by a 2-dimensional dilation of the manual segmentation (blue line, top row) on slice 13, with the algorithm growing into a 3D VOI for use in quantitative analysis (green line, bottom row). The quality of the segmentation algorithm was found to be sensitive to positioning of the seed ROI (Figure 4). Here, the best agreement per patient between auto-segmentation and manual segmentations is high (mean DCS of 0.703 ± 0.151). These segmentations were found to result from seed ROIs generated in the middle of the tumor, where the area of the tumor was the largest. Comparisons including segmentations from all

individual slice seeds for each patient resulted in a wide variation ($DCS = 0.445 \pm 0.256$). Low DCS found in this analysis was typically found when seed ROIs were positioned at the end of the

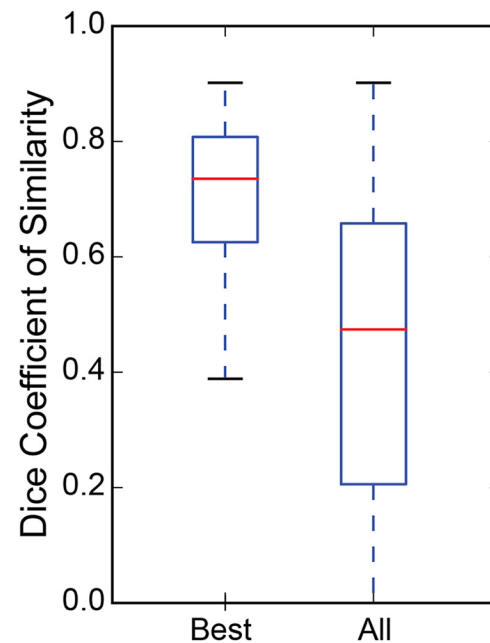

Figure 4. Dice coefficients comparing semiautomated tumor segmentations to radiologist-defined segmentations. Maximum Dice per patient resulted in good agreement between segmentations, left; however, use of all slice ROIs individually as seed regions resulted in poor agreement, right. This indicates that seed ROI positioning is critical for an acceptable segmentation. The seed ROI should be placed in the middle of a tumor, where the tumor area is the largest.

Figure 5. Robustness of semiautomated segmentation was evaluated using Dice coefficients between the best-slice seed segmentation and shifted-seed segmentations (A), showing little variation between segmentations. Resulting volumes were also found to remain consistent with varying segmentation seed (B).



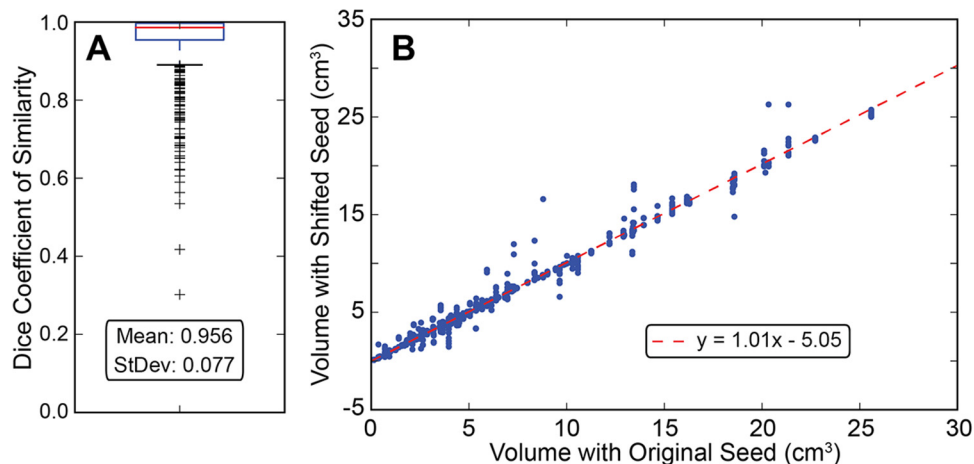

tumor volume, with a relatively low cross-sectional area. Seed positioning on larger cross sections of the tumor produced more stable results. We found an average difference in PRM_{ADC+} of 0.3% ($\pm 4.5\%$) between previous results and our semiautomated results.

Segmentation was further evaluated by applying a 1-voxel shift in each direction to the seed ROI that resulted in maximum DCS per patient. Resulting DCS and volumes were compared against original (maximum DCS) segmentations (Figure 5), showing good agreement between segmentations initiated with original versus shifted seeds ($DCS = 0.96 \pm 0.08$; $R^2_{Vol} = 0.98$).

PRM Benchmarking

PRM results generated by the semiautomated software were benchmarked against previously published results (12). ROC analysis was performed in the previous study to find an optimal PRM_{ADC+} cutoff for prediction of 1-year survival. Subjects used in the ROC analysis were a subset of the original group. Semiautomated segmentation and classification using previously registered images (Figure 6) and the full semiautomated workflow results (Figure 7) both produced ROC characteristics that are comparable to the original analysis. Limited availability of the original imaging data for the full workflow analysis also limited the significance of the findings using that subset; however, our results closely matched those in the same subset of the original results.

DISCUSSION

Standard methods for determining GBM response to treatment currently rely on data obtained after 4 weeks following completion of the initial course of therapy. This approach potentially results in patients receiving weeks of ineffective therapy with associated systemic toxicities, delaying opportunities to improve patient outcomes through personalized, adaptive therapy. These limitations highlight the unmet clinical need for new, clinically translatable methods to assess response treatment efficacy early in the course of therapy. The use of PRM_{ADC} has been limited to research applications due in part to the absence of clinically streamlined software. The goal of the presented work was to develop a semiauto-

mated PRM process for translation into standard clinical practice.

PRM_{ADC} requires 3D segmentation of the tumor volume, a cumbersome, time-consuming, and skill level-dependent process when done manually. Thus, automation of the segmentation pro-



	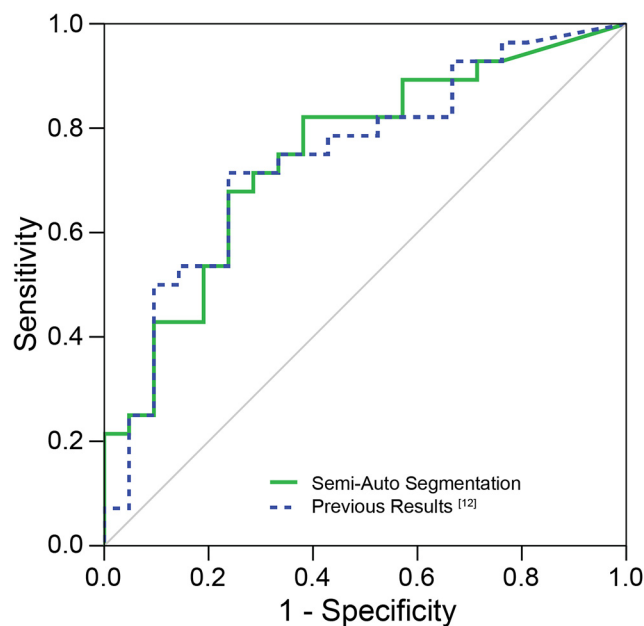 Sensitivity	Specificity	AUC	Cutoff (%)	p-value
Previous Results [12]	0.714	0.762	0.743	4.8	0.004
Semi-Auto Segmentation	0.679	0.762	0.748	4.7	0.003

Figure 6. Receiver operator curve (ROC) analysis was used to compare final PRM_{ADC+} results against the same subjects' previous results ($n = 49$). Semiautomated segmentation was performed on previously coregistered images, followed by automated PRM classification. The ROC statistics are compared between the 2 in the table.



	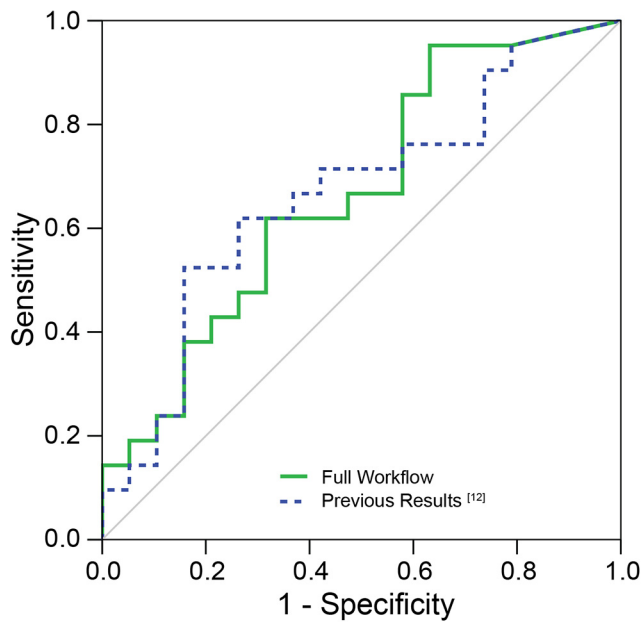 Sensitivity	Specificity	AUC	Cutoff (%)	p-value
Previous Results ^[12]	0.619	0.737	0.667	4.8	0.072
Full Workflow	0.619	0.684	0.667	6.8	0.072

Figure 7. The ROC analysis was used to compare final PRM_{ADC+} results against the same subjects' previous results ($n = 40$). The full workflow was applied to available original imaging data, consisting of semiautomated segmentation, image coregistration, and PRM classification. ROC statistics are compared between the 2 in the table.

cess is critical for achieving consistent results in practical clinical implementation in the time-constrained environment of clinical radiology and patient care. After magnetic resonance images are acquired (DWI and T1+C), they can be automatically uploaded to the software platform, and the only user input necessary for this workflow is to designate the seed ROI for initialization of the segmentation algorithm. Using the presented semiautomated approach, only a rough contouring of the tumor boundaries on a single slice is required. We have shown good agreement between semiautomated and manual segmentations using the segmentation resulting from the best seed slice for each subject ($DCS = 0.704$). This maximum DCS generally resulted from a seed ROI placed on the slice with the largest cross-sectional tumor area (ie, on a tumor-central slice). For comparison, previous studies have determined the mean DCS between manually drawn segmentations of T1+C-enhancing glioma performed by separate readers to be 0.74 (42). The segmentation was also found to be quite robust, with minimal variation resulting from spatial shifts in the seed ROI ($DCS = 0.96 \pm 0.08$). Further development of this workflow is ongoing, which will include a fully automated segmentation

routine, but a robust method for this has not yet been implemented.

Workflow results were compared with previous results as a benchmark (12), first focusing on the segmentation, and then using the full workflow. The ROC results using preregistered images, semiautomated tumor segmentation, and automated PRM classification were consistent with previous results. Although previous analyses used images that were coregistered using an affine transformation, the presented workflow used a nonlinear warping transform to account for the nonrigid nature of these biological tissues. Although modest changes in tumor volume would be expected within the 3-week time frame of this analysis, the difference in coregistration has the potential to affect resulting PRM values and thus their clinical interpretation. Issues relating to image registration have been extensively discussed in the literature; however, they indicate that these deformable image-processing tools can be used effectively to coregister brain MRI data (10, 43). However, PRM_{ADC+} results were not found to differ greatly from previous results. This further confirmed that the semiautomated approach for tumor segmentation provides accurate results leading to minimal PRM differences. The ROC analysis was further used to evaluate the fully semiautomated workflow results (segmentation, registration, and PRM classification), again resulting in good agreement.

Overall, we have shown that the presented approach provides an easy-to-use solution for the clinical evaluation of DWI scans obtained from patients with glioma. The workflow requires minimal operator input (and thus minimal time) from the user and yields results consistent with previously published work. The final report generated for the user displays all information of interest from the analysis in a manner that is easily interpreted. Furthermore, the report also provides information to the user related to any encountered problems with the analysis, which would be apparent in the representative slice overlays and PRM scatterplot. Resulting segmentations and PRM overlays are also available for download in the Digital Imaging and Communications in Medicine standard format. Further development of the user interface and results will depend on direct user input once the software is implemented for routine clinical use.

In summary, the presented work demonstrates a clinically accessible PRM application for the assessment of glioma response to therapy. The streamlined process was shown to provide robust and comparable results to the time-intensive manual evaluation previously reported in the literature. Although evaluated only in the context of glioma response using DWI, this method remains flexible and broadly applicable with easy translation to other cancers and treatments (9, 12, 24–30), as well as other quantitative imaging modalities (35, 36, 43, 44). By providing a robust software platform, this work signifies a substantial advance toward translation of PRM imaging biomarkers into standard clinical practice and is a significant step toward allowing broad clinical adoption of PRM.

ACKNOWLEDGMENTS

Subject data were acquired with support from the National Institutes of Health and National Cancer Institute (P01CA85878, P01CA59827, 1P01CA87634, R24CA83099, R35CA197701, U01CA166104, and P50CA93990). Image post-processing and analysis were performed by Imbio, LLC.

REFERENCES

- Ostrom QT, Gittleman H, Fulop J, Liu M, Blanda R, Kromer C, Wolinsky Y, Kruchko C, Barnholtz-Sloan JS. CBTRUS Statistical Report: primary Brain and Central Nervous System Tumors Diagnosed in the United States in 2008-2012. *Neuro Oncol.* 2015;17(4):iv1-iv62.
- Stupp R, Hegi ME, Mason WP, van den Bent MJ, Taphoorn MJ, Janzer RC, Ludwin SK, Allgeier A, Fisher B, Belanger K, Hau P, Brandes AA, Gijtenbeek J, Marosi C, Vecht CJ, Mokhtari K, Wesseling P, Villa S, Eisenhauer E, Gorlia T, Weller M, Lacombe D, Cairncross JG, Mirimanoff RO, European Organisation for R, Treatment of Cancer Brain T, Radiation Oncology G, National Cancer Institute of Canada Clinical Trials Group. Effects of radiotherapy with concomitant and adjuvant temozolomide versus radiotherapy alone on survival in glioblastoma in a randomised phase III study: 5-year analysis of the EORTC-NCIC trial. *Lancet Oncol.* 2009;10(5):459-466.
- Stupp R, Mason WP, van den Bent MJ, Weller M, Fisher B, Taphoorn MJ, Belanger K, Brandes AA, Marosi C, Bogdahn U, Curschmann J, Janzer RC, Ludwin SK, Gorlia T, Allgeier A, Lacombe D, Cairncross JG, Eisenhauer E, Mirimanoff RO, European Organisation for R, Treatment of Cancer Brain T, Radiotherapy G, National Cancer Institute of Canada Clinical Trials Group. Radiotherapy plus concomitant and adjuvant temozolomide for glioblastoma. *N Engl J Med.* 2005;352(10):987-996.
- Bush NY, Chang SM, Berger MS. Current and future strategies for treatment of glioma. *Neurosurg Rev.* 2016 Apr 16. doi: 10.1007/s10143-016-0709-8. [Epub ahead of print].
- Macdonald DR, Cascino TL, Schold SC, Jr., Cairncross JG. Response criteria for phase II studies of supratentorial malignant glioma. *J Clin Oncol.* 1990; 8(7):1277-1280.
- Pope WB, Hessel C. Response assessment in neuro-oncology criteria: implementation challenges in multicenter neuro-oncology trials. *AJNR Am J Neuroradiol.* 2011;32(5):794-797.
- Wen PY, Macdonald DR, Reardon DA, Cloughesy TF, Sorensen AG, Galanis E, Degroot J, Wick W, Gilbert MR, Lassman AB, Tsien C, Mikkelsen T, Wong ET, Chamberlain MC, Stupp R, Lamborn KR, Vogelbaum MA, van den Bent MJ, Chang SM. Updated response assessment criteria for high-grade gliomas: response assessment in neuro-oncology working group. *J Clin Oncol.* 2010;28(11):1963-1972.
- Brandsma D, Stalpers L, Taal W, Sminia P, van den Bent MJ. Clinical features, mechanisms, and management of pseudoprogression in malignant gliomas. *Lancet Oncol.* 2008;9(5):453-461.
- Chenevert TL, Stegman LD, Taylor JM, Robertson PL, Greenberg HS, Rehemtulla A, Ross BD. Diffusion magnetic resonance imaging: an early surrogate marker of therapeutic efficacy in brain tumors. *J Natl Cancer Inst.* 2000;92(24):2029-2036.
- Ellingson BM, Malkin MG, Rand SD, Connelly JM, Quinsey C, LaViolette PS, Bedekar DP, Schmainda KM. Validation of functional diffusion maps (fDMs) as a biomarker for human glioma cellularity. *J Magn Reson Imaging.* 2010;31(3):538-548.
- Sugahara T, Korogi Y, Kochi M, Ikushima I, Shigematsu Y, Hirai T, Okuda T, Liang L, Ge Y, Komohara Y, Ushio Y, Takahashi M. Usefulness of diffusion-weighted MRI with echo-planar technique in the evaluation of cellularity in gliomas. *J Magn Reson Imaging.* 1999;9(1):53-60.
- Hamstra DA, Galban CJ, Meyer CR, Johnson TD, Sundgren PC, Tsien C, Lawrence TS, Junck L, Ross DJ, Rehemtulla A, Ross BD, Chenevert TL. Functional diffusion map as an early imaging biomarker for high-grade glioma: correlation with conventional radiologic response and overall survival. *J Clin Oncol.* 2008; 26(20):3387-3394.
- Dzik-Jurasz A, Domenig C, George M, Wolber J, Padhani A, Brown G, Doran S. Diffusion MRI for prediction of response of rectal cancer to chemoradiation. *Lancet.* 2002;360(9329):307-308.
- Hamstra DA, Rehemtulla A, Ross BD. Diffusion magnetic resonance imaging: a biomarker for treatment response in oncology. *J Clin Oncol.* 2007;25(26):4104-4109.
- Kim S, Loevner L, Quon H, Sherman E, Weinstein G, Kilger A, Poptani H. Diffusion-weighted magnetic resonance imaging for predicting and detecting early response to chemoradiation therapy of squamous cell carcinomas of the head and neck. *Clin Cancer Res.* 2009;15(3):986-994.
- Sharma U, Danishad KK, Seenu V, Jagannathan NR. Longitudinal study of the assessment by MRI and diffusion-weighted imaging of tumor response in patients with locally advanced breast cancer undergoing neoadjuvant chemotherapy. *NMR Biomed.* 2009;22(1):104-113.
- Bonekamp S, Jolepale P, Lazo M, Gulsun MA, Kiraly AP, Kamel IR. Hepatocellular carcinoma: response to TACE assessed with semiautomated volumetric and functional analysis of diffusion-weighted and contrast-enhanced MR imaging data. *Radiology.* 2011;260(3):752-761.
- Yu JS, Kim JH, Chung JJ, Kim KW. Added value of diffusion-weighted imaging in the MRI assessment of perilesional tumor recurrence after chemoembolization of hepatocellular carcinomas. *J Magn Reson Imaging.* 2009;30(1):153-160.
- Siegel MJ, Jakerst CE, Rajderkar D, Hildebolt CF, Goyal S, Dehdashti F, Wagner Johnston N, Siegel BA. Diffusion-weighted MRI for staging and evaluation of response in diffuse large B-cell lymphoma: a pilot study. *NMR Biomed.* 2014; 27(6):681-691.
- Zelhof B, Pickles M, Liney G, Gibbs P, Rodrigues G, Kraus S, Turnbull L. Correlation of diffusion-weighted magnetic resonance data with cellularity in prostate cancer. *BJU Int.* 2009;103(7):883-888.
- Lee KC, Bradley DA, Hussain M, Meyer CR, Chenevert TL, Jacobson JA, Johnson TD, Galban CJ, Rehemtulla A, Pienta KJ, Ross BD. A feasibility study evaluating the functional diffusion map as a predictive imaging biomarker for detection of treatment response in a patient with metastatic prostate cancer to the bone. *Neoplasia.* 2007;9(12):1003-1011.
- Thoeny HC, Ross BD. Predicting and monitoring cancer treatment response with diffusion-weighted MRI. *J Magn Reson Imaging.* 2010;32(1):2-16.
- Chenevert TL, Sundgren PC, Ross BD. Diffusion imaging: insight to cell status and cytoarchitecture. *Neuroimaging Clin N Am.* 2006;16(4):619-632, viii-ix.
- Galban CJ, Hoff BA, Chenevert TL, Ross BD. Diffusion MRI in early cancer therapeutic response assessment. *NMR Biomed.* 2016 Jan 15. doi: 10.1002/nbm.3458. [Epub ahead of print].
- Chenevert TL, McKeever PE, Ross BD. Monitoring early response of experimental brain tumors to therapy using diffusion magnetic resonance imaging. *Clin Cancer Res.* 1997;3(9):1457-1466.
- Guo AC, Cummings TJ, Dash RC, Provenzale JM. Lymphomas and high-grade astrocytomas: comparison of water diffusibility and histologic characteristics. *Radiology.* 2002;224(1):177-183.
- Le Bihan D. The 'wet mind': water and functional neuroimaging. *Phys Med Biol.* 2007;52(7):R57-R90.
- Lyng H, Haraldseth O, Rofstad EK. Measurement of cell density and necrotic fraction in human melanoma xenografts by diffusion weighted magnetic resonance imaging. *Magn Reson Med.* 2000;43(6):828-836.
- Ross BD, Moffat BA, Lawrence TS, Mukherji SK, Gebarski SS, Quint DJ, Johnson TD, Junck L, Robertson PL, Muraszko KM, Dong Q, Meyer CR, Bland PH, McConnell P, Geng H, Rehemtulla A, Chenevert TL. Evaluation of cancer therapy using diffusion magnetic resonance imaging. *Mol Cancer Ther.* 2003;2(6):581-587.
- Padhani AR, Liu G, Koh DM, Chenevert TL, Thoeny HC, Takahara T, Dzik-Jurasz A, Ross BD, Van Cauteren M, Collins D, Hammoud DA, Rustin GJ, Taouli B, Choyke PL. Diffusion-weighted magnetic resonance imaging as a cancer biomarker: consensus and recommendations. *Neoplasia.* 2009;11(2):102-125.
- Boes JL, Hoff BA, Hylton N, Pickles MD, Turnbull LW, Takahara T, Dzik-Jurasz A, Chamberlain R, Lemasson B, Chenevert TL, Galban CJ, Meyer CR, Ross BD. Image registration for quantitative parametric response mapping of cancer treatment response. *Transl Oncol.* 2014;7(1):101-110.
- Just N. Improving tumour heterogeneity MRI assessment with histograms. *Br J Cancer.* 2014;111(12):2205-2213.
- Woo S, Cho JY, Kim SY, Kim SH. Histogram analysis of apparent diffusion coefficient map of diffusion-weighted MRI in endometrial cancer: a preliminary correlation study with histological grade. *Acta Radiol.* 2014;55(10):1270-1277.
- Moffat BA, Chenevert TL, Meyer CR, McKeever PE, Hall DE, Hoff BA, Johnson TD, Rehemtulla A, Ross BD. The functional diffusion map: an imaging biomarker for the early prediction of cancer treatment outcome. *Neoplasia.* 2006;8(4):259-267.
- Galban CJ, Lemasson B, Hoff BA, Johnson TD, Sundgren PC, Tsien C, Chenevert TL, Ross BD. Development of a multiparametric voxel-based magnetic resonance imaging biomarker for early cancer therapeutic response assessment. *Tomography.* 2015;1(1): 44-52.
- Galban CJ, Chenevert TL, Meyer CR, Tsien C, Lawrence TS, Hamstra DA, Junck L, Sundgren PC, Johnson TD, Galban S, Sebolt-Leopold JS, Rehemtulla A, Ross BD. Prospective analysis of parametric response map-derived MRI biomarkers: identification of early and distinct glioma response patterns not predicted by standard radiographic assessment. *Clin Cancer Res.* 2011;17(14):4751-4760.

37. Boes JL, Bule M, Hoff BA, Chamberlain R, Lynch DA, Stojanovska J, Martinez FJ, Han MK, Kazerooni EA, Ross BD, Galban CJ. The impact of sources of variability on parametric response mapping of lung CT scans. *Tomography*. 2015;1(1):69–77.
38. Vos MJ, Uitdehaag BM, Barkhof F, Heimans JJ, Baayen HC, Boogerd W, Castelijns JA, Elkuizen PH, Postma TJ. Interobserver variability in the radiological assessment of response to chemotherapy in glioma. *Neurology*. 2003;60(5):826–830.
39. Chow DS, Qi J, Guo X, Miloushev VZ, Iwamoto FM, Bruce JN, Lassman AB, Schwartz LH, Lignelli A, Zhao B, Filippi CG. Semiautomated volumetric measurement on postcontrast MR imaging for analysis of recurrent and residual disease in glioblastoma multiforme. *AJNR Am J Neuroradiol*. 2014;35(3):498–503.
40. Guo X, Zhao B, Schwartz L, inventors; Columbia University Invention Report #CU15150, assignee. Methods and systems for segmentation of organs and tumors and objects. US patent 20,150,078,640. April 11, 2013.
41. Kaus MR, Warfield SK, Nabavi A, Black PM, Jolesz FA, Kikinis R. Automated segmentation of MR images of brain tumors. *Radiology*. 2001;218(2):586–591.
42. Menze BH, Jakab A, Bauer S, Kalpathy-Cramer J, Farahani K, Kirby J, Burren Y, Porz N, Slotboom J, Wiest R, Lanczi L, Gerstner E, Weber MA, Arbel T, Avants BB, Ayache N, Buendia P, Collins DL, Cordier N, Corso JJ, Criminisi A, Das T, Delingette H, Demiralp C, Durst CR, Dojat M, Doyle S, Festa J, Forbes F, Geremia E, Glocker B, Golland P, Guo X, Hamamci A, Ifekharuddin KM, Jena R, John NM, Konukoglu E, Lashkari D, Mariz JA, Meier R, Pereira S, Precup D, Price SJ, Raviv TR, Reza SM, Ryan M, Sarikaya D, Schwartz L, Shin HC, Shotton J, Silva CA, Sousa N, Subbanna NK, Szekeley G, Taylor TJ, Thomas OM, Tustison NJ, Unal G, Vasseur F, Wintermark M, Ye DH, Zhao L, Zhao B, Zikic D, Prastawa M, Reyes M, Van Leemput K. The multimodal brain tumor image segmentation benchmark (BRATS). *IEEE Trans Med Imaging*. 2015;34(10):1993–2024.
43. Galban CJ, Chenevert TL, Meyer CR, Tsien C, Lawrence TS, Hamstra DA, Junck L, Sundgren PC, Johnson TD, Ross DJ, Rehemtulla A, Ross BD. The parametric response map is an imaging biomarker for early cancer treatment outcome. *Nat Med*. 2009;15(5):572–576.
44. Chiba Y, Kinoshita M, Okita Y, Tsuboi A, Isohashi K, Kagawa N, Fujimoto Y, Oji Y, Oka Y, Shimosegawa E, Morita S, Hatazawa J, Sugiyama H, Hashimoto N, Yoshimine T. Use of (11)C-methionine PET parametric response map for monitoring WT1 immunotherapy response in recurrent malignant glioma. *J Neurosurg*. 2012;116(4):835–842.