

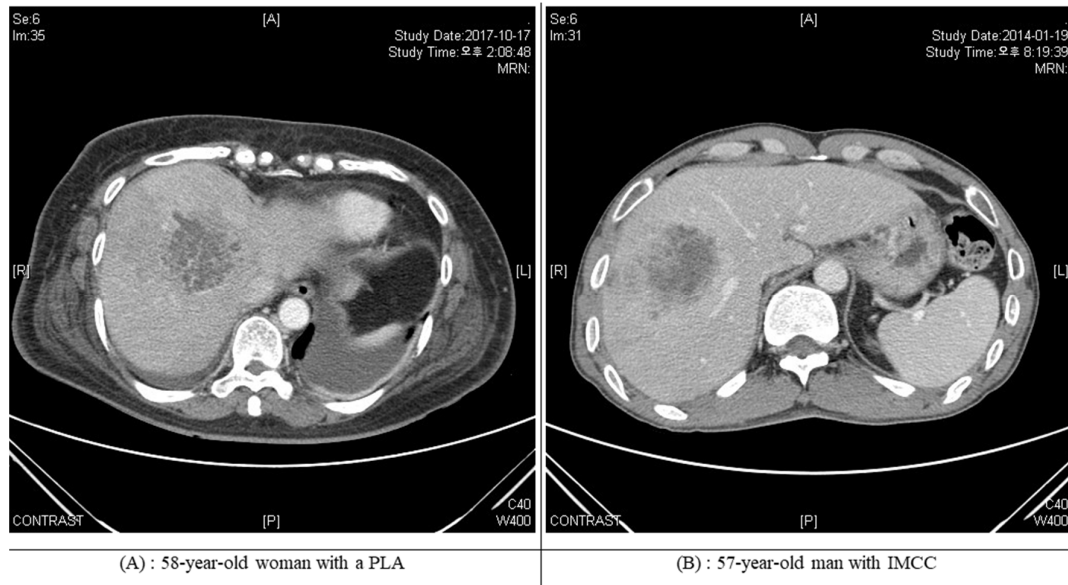


Figure 1. Similar CT images with difficult to distinguish PLA and IMCC. **(A)** 58 year old woman with a PLA. **(B)** 57 year old man with IMCC. CT: Computed tomography; PLA: pyogenic liver abscess; IMCC: intrahepatic mass-forming cholangiocarcinoma.