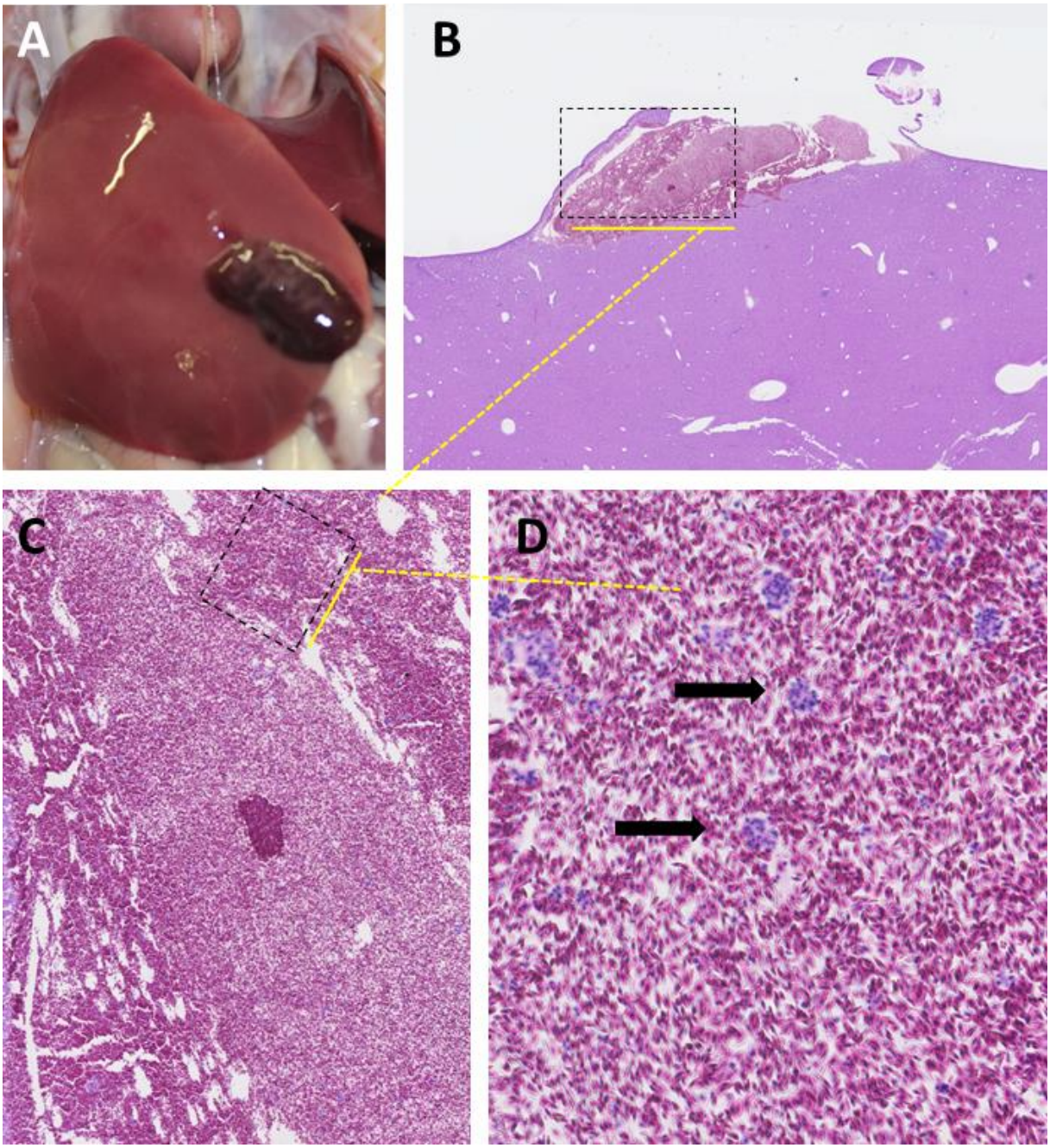


Supplementary Figure 1. Effect of naturally contaminated diet on a 28-days-old broiler chicken, showing: (**A)** macroscopic view of a bleeding area in the liver: **(B**) histological section showing the liver acute hemorrhage localized in the subcapsular region, magnification of 100×; **(C)** insert of the hemorrhagic area; (**D**) focally extensive hemorrhagic area with the presence of polymorphonuclear cells being observed in another insert of the liver hemorrhagic area (see arrows).