



(a)



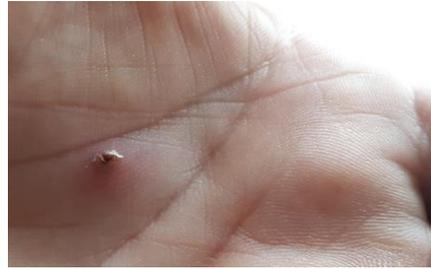

(b)

**Figure S1 a and b:** Ulceroglandular infection with *F. tularensis* originating from an infected brown hare **(a)** and ulcer in the palm of patient 1 **(b)** acquired in Tyrol in 2018.