Ultrasound for the detection of inflammatory abdominal aortic aneurysms: a case and validation series.

Supplementary

Case series: individual ultrasound images

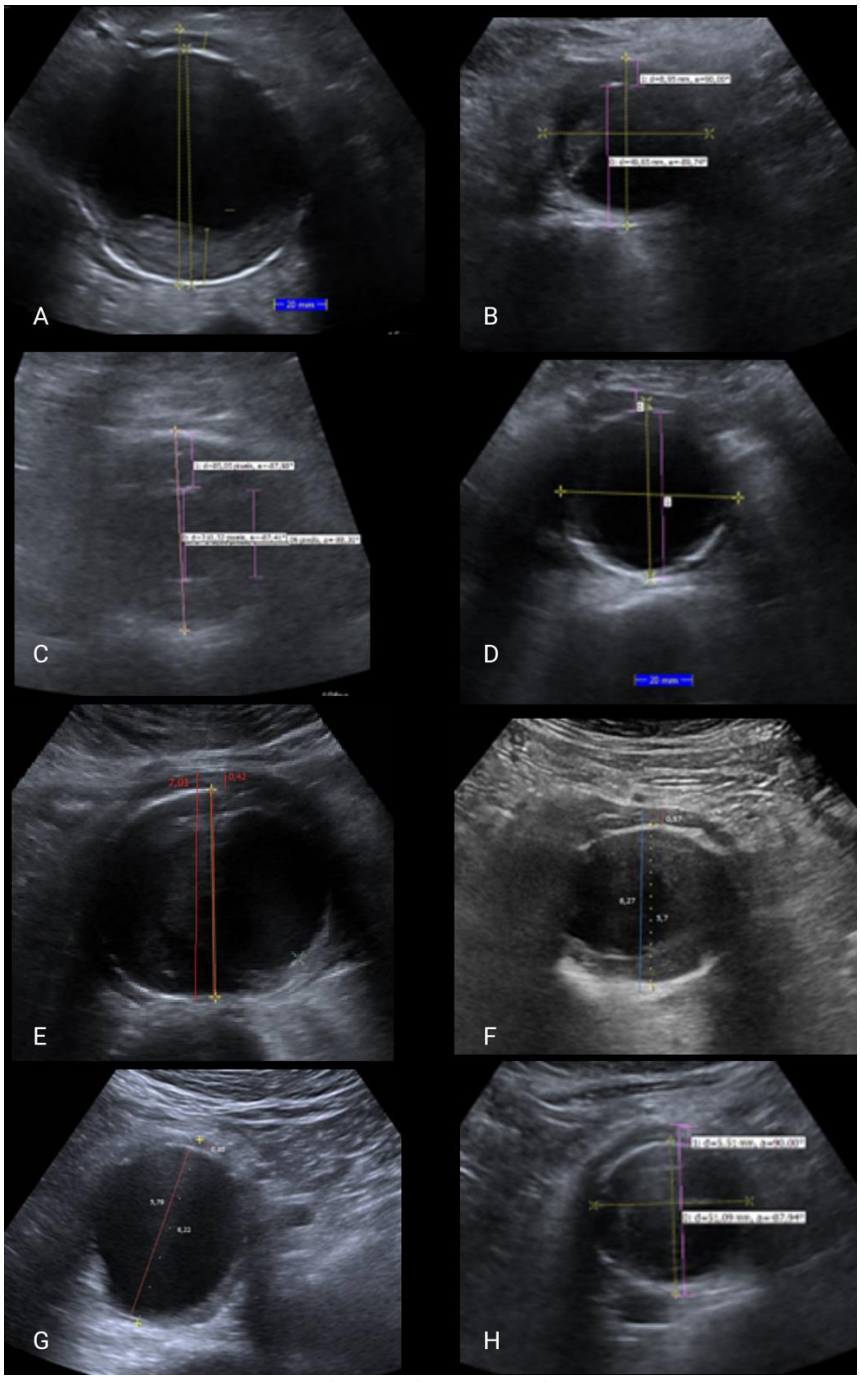


Figure S1a: positive ultrasound imaging in the case series group.

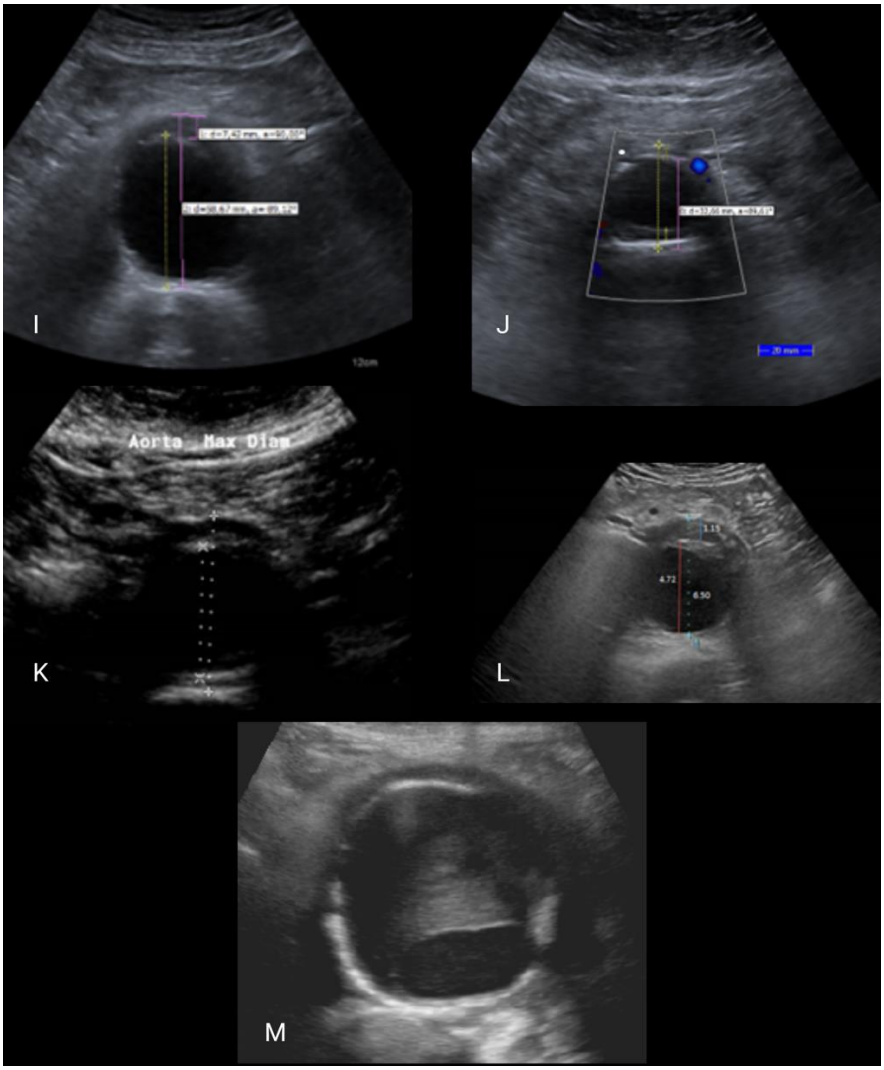


Figure S1b: positive ultrasound imaging in the case series group.

Feasibility series: individual ultrasound images

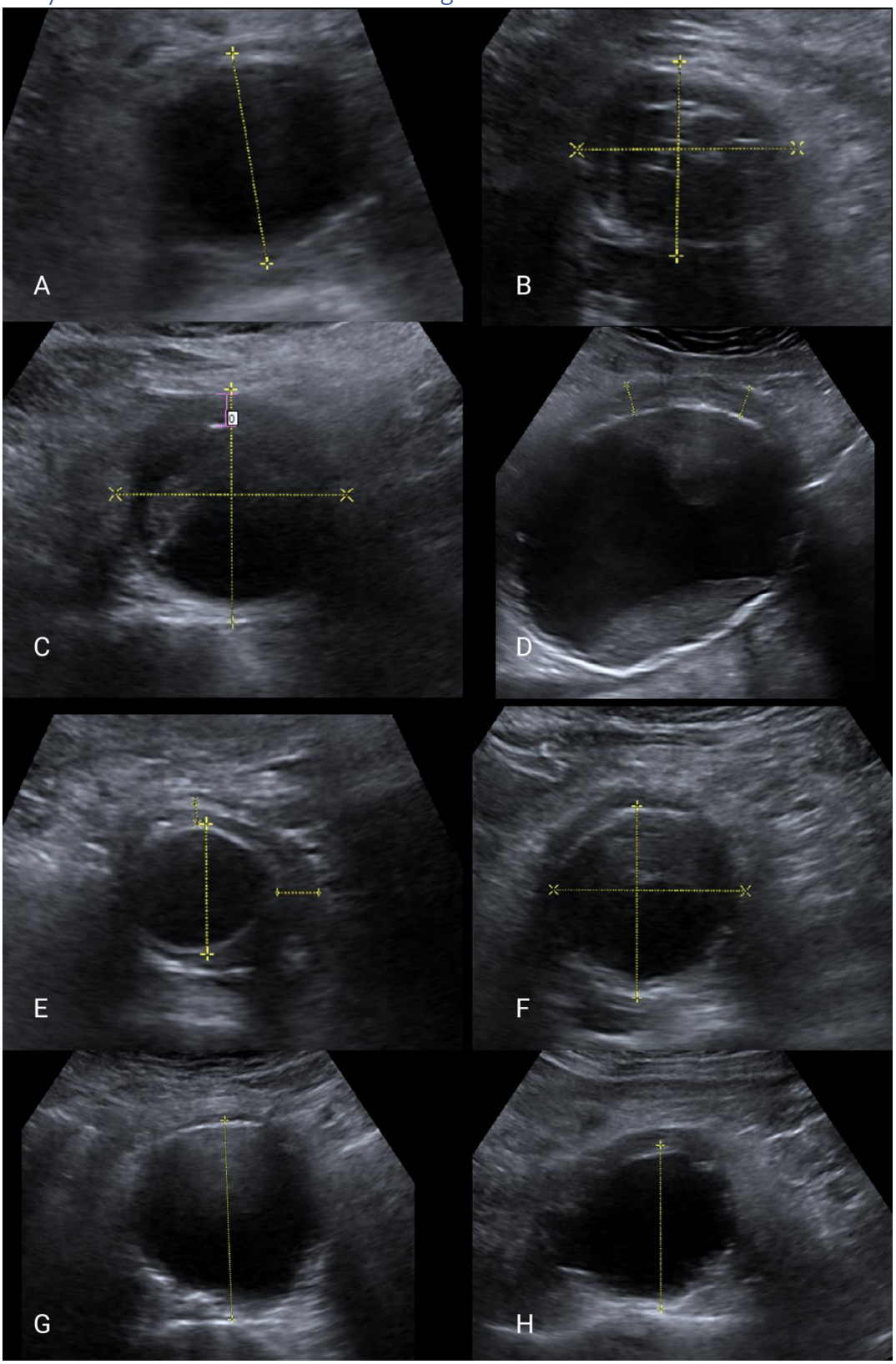


Figure S2: positive ultrasound imaging cases in the AAA group.