

Article



Primary Gastro-Intestinal Lymphoma and Gastro-Intestinal Adenocarcinoma: An Initial Study of CT Texture Analysis as Quantitative Biomarkers for Differentiation

Lin Ding ¹, Sisi Wu ¹, Yaqi Shen ¹, Xuemei Hu ¹, Daoyu Hu ¹, Ihab Kamel ² and Zhen Li ^{1,*}

- ¹ Department of Radiology, Tongji Hospital, Tongji Medical College, Huazhong University of Science and Technology, Wuhan 430000, China; dinglin210@hust.edu.cn (L.D.); wss0331@126.com (S.W.); yq-shen@hust.edu.cn (Y.S.); mayjuly3720@163.com (X.H.); daoyuhu@hust.edu.cn (D.H.)
- ² Russell H. Morgan Department of Radiology and Radiological Science, The Johns Hanking Medical Institutions, Paltimens, MD 21105, USA, ilegen
- The Johns Hopkins Medical Institutions, Baltimore, MD 21105, USA; ikamel@jhmi.edu
- Correspondence: zhenli@hust.edu.cn; Tel.: +86-27-8366-3738

Abstract: Background: To explore the potential role of computed tomography (CT) texture analysis and an imaging biomarker in differentiating primary gastro-intestinal lymphoma (PGIL) from gastro-intestinal adenocarcinoma (GIAC). Methods: A total of 131 patients with surgical pathologically PGIL and GIAC were enrolled in this study. Histogram parameters of arterial and venous phases extracted from contrast enhanced modified discrete cosine transform (MDCT) images were compared between PGIL and GIAC by Mann–Whitney U tests. The optimal parameters for differentiating these two groups were obtained through receiver operating characteristic (ROC) curves and the area under the curve (AUC) was calculated. Results: Compared with GIAC, in arterial phase, PGIL had statistically higher 5th, 10th percentiles (p = 0.003 and 0.011) and statistically lower entropy (p = 0.001). In the venous phase, PGIL had statistically lower mean, median, 75th, 90th, 95th percentiles, and entropy (p = 0.036, 0.029, 0.007, 0.001 and 0.001, respectively). For differentiating PGIL from GIAC, V-median + A-5th percentile was an optimal parameter for combined diagnosis (AUC = 0.746, p < 0.0001), and the corresponding sensitivity and specificity were 81.7 and 64.8%, respectively. Conclusion: CT texture analysis could be useful for differential diagnosis of PGIL and GIAC.

Keywords: gastrointestinal tract; lymphoma; adenocarcinoma; diagnosis; multidetector computed tomography

1. Introduction

Primary gastrointestinal lymphoma (PGIL) is one of the most common sites of extranodal lymphoma, comprising about 30–40% of the patients [1,2]. Gastrointestinal adenocarcinoma (GIAC) is the most common type and constitutes nearly half of malignant lesions detected in the gastrointestinal tract [3,4]. The 5-year overall survival (OS) rate for primary gastric lymphoma is 79.5%, whereas for gastric adenocarcinoma is under 30% in most countries [5,6]. For primary intestinal non-Hodgkin's lymphoma, the 5-year OS is 58%, but for small-bowel adenocarcinoma is 34.9% [7,8]. Differentiating between PGIL and GIAC is of great significance for determining choice of treatment and the subsequent prognosis and the clinical outcome.

Although some diagnostic examinations, including positron emission tomography (PET) [9], endoscopy and magnetic resonance imaging (MRI) [10], can be employed as facilitate diagnosis these two tumors, contrast-enhanced modified discrete cosine transform (MDCT) is still the dominant imaging modality to detect gastrointestinal (GI) neoplasms.

For PGIL, radiotherapy, chemotherapy and immunotherapy currently demonstrate superior response compared to surgical treatment, which is more appropriate for the patients accompanied by complications of lymphoma, perforation and massive bleeding for instance [11,12]. Moreover, these therapies carried a better 5-year survival rate in PGIL



Citation: Ding, L.; Wu, S.; Shen, Y.; Hu, X.; Hu, D.; Kamel, I.; Li, Z. Primary Gastro-Intestinal Lymphoma and Gastro-Intestinal Adenocarcinoma: An Initial Study of CT Texture Analysis as Quantitative Biomarkers for Differentiation. *Life* **2021**, *11*, 264. https://doi.org/ 10.3390/life11030264

Received: 2 February 2021 Accepted: 19 March 2021 Published: 23 March 2021

Publisher's Note: MDPI stays neutral with regard to jurisdictional claims in published maps and institutional affiliations.



Copyright: © 2021 by the authors. Licensee MDPI, Basel, Switzerland. This article is an open access article distributed under the terms and conditions of the Creative Commons Attribution (CC BY) license (https:// creativecommons.org/licenses/by/ 4.0/). than in GIAC [13]. Surgical management of GIAC remains the first choice to avoid tumor progression or metastasis. Differentiating between PGIL and GIAC may avoid invasive surgery, and to prevent further the risk of perforation during chemotherapy and can help monitoring the progress of PGIL treatments. Although the identification of these tumors is characteristically made by pathology after operation or endoscopic-guided biopsy, the diagnosis and staging are typically directed by contrast enhanced computed tomography (CT). The typical appearance of GI adenocarcinoma is concentric lumen narrowing with irregular boundary, complete bowel obstruction, and heterogeneous enhancement; on the other hand, the representative appearance of GI lymphoma is coarse segmental wall thickening with ulceration and necrosis, aneurismal dilatation of gastrointestinal wall [14]. PGIL may have various appearances, which can be explained by the nature of lymphocytes and different ways they develop and spread. Thus, the radiographic appearance of PGIL is variable. It is a challenge for contrast enhanced CT to precisely distinguish these two kinds of neoplasms.

One possible resolution for solving this problem is CT-based texture analysis of the contrast enhanced CT data set. Texture analysis can extract texture information in a quantitative manner, in the way of converting changes in pixel intensity into mathematical form. It can enhance the value of contrast enhanced CT examinations and facilitate in differentiating GI tumors non-invasively. CT texture analysis detects slight differences in pixels, as well as evaluates tumor heterogeneity, which provides the information of the tumor microenvironment indirectly [15]. One recent study demonstrated that CT texture analysis plays an important value in evaluating intestinal tumors [16].

We analyzed the images of both the arterial and venous phase to evaluate this effect. The purpose of our study was to determine whether CT-based texture analysis may be useful in differentiating PGIL from GIAC.

2. Materials and Methods

2.1. Patients Enrolled

This retrospective study was approved by institutional review board of our hospital, and the requirement for informed consent was waived. A total of 182 patients with surgery pathologically confirmed PGIL or GIAC were enrolled from March 2013 to December 2019 in Tongji Hospital, Wuhan, China. Inclusion criteria of PGIL were based on Dawson standards [17]. Patients with PGIL or GIAC were included in our final cohort if they satisfy the following criteria: (1) newly diagnosed as having PGIL or GIAC; (2) aged >18 years; (3) had a definitive histological diagnosis through surgery or endoscopy; (4) no treatment was performed before CT examination; and (5) had an exclusion of other coexistent GI diseases; (6) adequate image acquisition and good image quality. Then, a total of 60 PGILs (38 male, 22 female; average age 50.75; range 24–74 years) and 71 GIACs (41 male, 30 female; average age 56.1; range 21–80 years) patients were enrolled in our study (Figure 1).

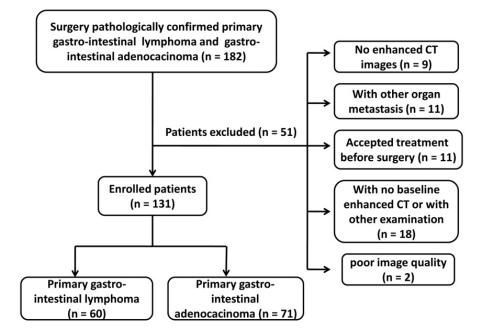

Figure 1. Flowchart of the study population. A total of 182 patients with surgically and pathologically diagnosed primary gastro-intestinal lymphoma (PGIL) or gastro-intestinal adenocarcinoma (GIAC) were enrolled, and finally 60 PGILs and 71 GIACs patients were enrolled in our study.

2.2. Image Acquisition

Patients were required to fast for 6 hours before the procedure and were persuaded into drinking 1500–2000 mL water prior to CT scan. All patients underwent dual phase contrastenhanced CT using a 64-slice MDCT scanner (Discovery CT750 HD, GE Healthcare, USA) in a supine, feet-first position on the CT table. Intravenous contrast media 370 mg I/mL iopromide (Ultravist 370, Bayer Schering Pharma, Berlin, Germany) was administered at a flow rate of 3.5 mL/s, followed by a 20 mL saline flush. The total contrast volume was 1.5 mL/kg. Contrast material was injected through the ante-cubital vein using a dual-head injector (Stellant, Medrad, CO, USA), each with an injection time of 20 s. The time of arterial phase scanning started at 20s after a threshold enhancement of 120 HU was achieved in the abdominal aorta by using a bolus tracking technique (Smartprep, GE Healthcare Technologies). Venous phase scanning was initiated 60s after the completion of arterial phase scanning.

The CT imaging parameters were as follows: automatic tube current; tube voltage,120 kV; rotation time, 0.5 s; detector pitch, 0.984:1; matrix, 512×512 ; table speed, 39.37 mm/rotation; and slice thickness/interval, 1.25 mm. The scan data were reconstructed using field of view (FOV) (50 cm) and STANDARD (STD) reconstruction kernel and 100% ASIR reconstruction algorithms. All images were transferred to the workstation (AW4.7, GE Healthcare) for subsequent quantitative and qualitative analysis.

2.3. Image Analysis

All data sets were measured and analyzed by two abdominal radiologists with more than 5-years-experience who were blinded to the pathological results. All evaluations were performed independently, and any remaining ambiguity was resolved by consensus. Texture analysis was achieved on arterial and venous phases of CT images using advanced software (Fire Voxel, New York University, New York, NY, USA). The region of interest (ROI) was manually delineated along the edge of lesion based on maximal-slice on axial images (slice thickness 1.25 mm), excluding areas of peri-tumor blood vessels, peri-normal intestinal wall, intestinal contents, and adjacent organs. Texture parameters derived from CT images were as follows: A-mean, A-median, A-5th, A-10th, A-25th, A-50th, A-75th,

A-90th and A-95th percentiles, A-kurtosis, A-skewness; A-entropy in arterial phase; Vmean, V-median, V-10th, V-25th, V-50th, V-75th, V-90th and V-95th percentiles, V-kurtosis, V-skewness, V-entropy in the venous phase, respectively.

2.4. Statistical Analysis

Statistical analysis was carried out using IBM SPSS 23.0 software (Chicago, IL, USA) and MedCalc (Medcalc Software, Mariakerke, Belgium). The measurement consistency between two radiologists was tested by using interclass correlation coefficient (ICC). Continuous variables were expressed as mean \pm standard deviation, and categorical variables were expressed as frequency (percentage). Normality was estimated using the Shapiro-Wilk test (P \geq 0.05 indicates normal distribution). In order to differentiate between PGIL and GIAC, continuous variables were compared by the Student t test or Mann-Whitney U test. Bonferroni test were used for post-hoc pairwise comparisons. Receiver operating characteristic (ROC) curves were used to determine the optimal threshold, sensitivity, and specificity of significant parameters for identifying PGIL and GIAC. Binary logistic regression analyses were used to assess the potential determinants for combined diagnosis and obtain model prediction equation. The comparison between the area under the curve (AUC) was assessed by Z test; *p* < 0.05 was considered as statistically significant.

3. Results

3.1. Clinical Features of the Patients with PGIL and Those with GIAC

A total of 131 patients with surgically and pathologically diagnosed PGIL or GIAC were enrolled in this study. The primary mass locations of 60 PGIL were as follows: 35 stomach, 3 duodenum, 10 small intestine, 5 colon and 7 cecus. The primary mass locations of 71 GIAC were as follows: 16 stomach, 24 duodenum, 14 small intestine, 12 colon, 4 cecus and 1 appendix. The maximum diameter of the lesions in each patient varied from 1.0 to 6.55 cm with a mean of 2.49 cm in PGIL and from 1.0 to 4.0 cm with a mean of 1.96 cm in GIAC. The clinical and pathological data were summarized in Table 1. The locations and the pathological classification of PGIL were shown in Table 2.

Table 1. Characteristics of patients with PGIL and GIAC.

	PGIL	GIAC
Number of patients	60	71
Age, y	50.75 (24-74)	56.1 (21-80)
Sex		
Man	38 (63.3%)	41 (57.7%)
Woman	22 (36.7%)	30 (42.3%)
Primary mass location		
Stomach	35 (58.3%)	16 (22.5%)
Duodenum	3 (5%)	24 (33.8%)
Small intestine	10 (16.7%)	14 (19.7%)
Colon	5 (8.4%)	12 (17.0%)
Cecus	7 (11.6%)	4 (5.6%)
Appendix	0 (0%)	1 (1.4%)
Maxium diameter (cm)		
	2.49 (1.0-6.55)	1.96 (1.0-4.0)

PGIL, primary gastrointestinal lymphoma; GIAC, gastrointestinal adenocarcinoma.

Lymphoma Classification	Stomach	Small Intestine	Colon	Total Number
Diffuse large B-cell lymphoma	25 (41.67%)	5 (8.33%)	10 (16.67%)	40 (66.67%)
Mucosa associated lymphoid tissue lymphoma	9 (15%)	3 (5%)	0 (%)	12 (20%)
Burkitt lymphoma	0 (0%)	1 (1.67%)	0 (%)	1 (1.67%)
Extranodal NK/T cell lymphoma	0 (%)	1 (1.67%)	0 (%)	1 (1.67%)
Follicular lymphoma	1 (1.665%)	1 (1.665%)	0 (%)	2 (3.33%)
Mantle cell lymphoma	0 (%)	1 (1.665%)	1 (1.665%)	2 (3.33%)
Peripheral T cell lymphoma	0 (%)	1 (1.665%)	1 (1.665%)	2 (3.33%)

Table 2. The locations and pathological classification of PGIL.

3.2. Histogram of the Comparison of Parameters Between the Patients with PGIL and Those with GIAC

The degree of interobserver agreement was good (ICC >0.705) for all parameters in both arterial and venous phase (Supplementary Tables S1 and S2). As a result, this study chose a measurement value randomly from one radiologist analyzed as the final result. Compared with GIAC, PGIL had statistically higher 5th and 10th percentiles (p = 0.003 and 0.011) in arterial phase and statistically lower entropy (p = 0.001) (Table 3 and Figure 2). In the venous phase, PGIL had statistically lower mean, median, 75th, 90th, 95th percentiles and entropy (p = 0.036, 0.029, 0.007, 0.001 and 0.001, respectively) (Table 4 and Figure 3). However, there were no differences in arterial phase for mean, median, 25th, 50th, 75th, 90th, 95th percentiles, skewness and kurtosis between these two neoplasms (p = 0.681, 0.631, 0.126, 0.501, 0.488, 0.122, 0.055, 0.518 and 0.408, respectively), and in the venous phase for 5th, 10th, 25th, 50th percentiles, skewness and kurtosis between these two neoplasms (p = 0.550, 0.824, 0521, 0.087, 0.785 and 0.280, respectively)

Table 3. Computed tomography texture analysis (CTTA) parameters in differentiating PGIL from GIAC in arterial phase.

Parameter	PGIL	GIAC	p Value
A-mean ^a	60.00 ± 12.40	60.90 ± 17.48	0.681
A-median ^a	60.23 ± 12.65	61.10 ± 17.65	0.631
A-5%th percentile ^a	27.22 ± 15.78	20.31 ± 19.13	0.003 *
A-10%th percentile ^a	34.88 ± 14.64	29.59 ± 18.27	0.011 *
A-25%th percentile ^a	46.94 ± 14.07	44.14 ± 17.63	0.126
A-50%th percentile ^a	59.83 ± 14.57	59.84 ± 17.61	0.501
A-75%th percentile ^a	72.93 ± 16.66	75.62 ± 18.40	0.488
A-90%th percentile ^a	84.44 ± 18.70	89.27 ± 19.78	0.122
A-95%th percentile ^a	91.88 ± 20.83	97.48 ± 20.60	0.055
A-skewness	-0.08 ± 0.18	-0.12 ± 0.24	0.518
A-kurtosis	0.21 ± 0.27	0.29 ± 0.63	0.408
A-entropy	3.82 ± 0.31	4.00 ± 0.13	0.001 *

^a Units of HU for CT value; * represents p < 0.05.

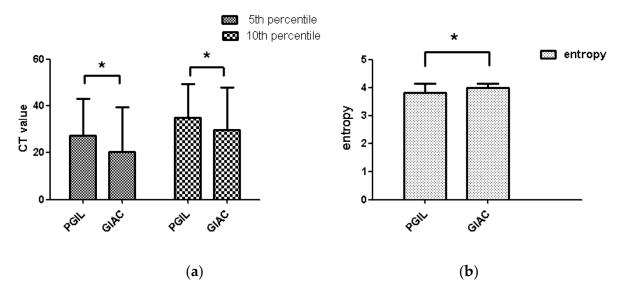

Figure 2. Histogram of the comparison of CTTA parameters between PGIL and GIAC in arterial phase; PGIL, primary gastrointestinal lymphoma; GIAC, gastrointestinal adenocarcinoma; * represents p < 0.05. (a) CT Value, (b) Entropy.

Table 4. CTTA parameters	n differentiating PGIL from	GIAC in the venous phase.
--------------------------	-----------------------------	---------------------------

Parameter	PGIL	GIAC	<i>p</i> Value	
V-mean ^a	68.87 ± 14.84	74.60 ± 16.55	0.036 *	
V-median ^a	69.10 ± 14.85	75.06 ± 16.41	0.029 *	
V-5%th percentile ^a	37.87 ± 27.34	33.04 ± 21.10	0.550	
V-10%th percentile ^a	45.47 ± 25.97	42.13 ± 20.12	0.824	
V-25%th percentile ^a	58.13 ± 23.89	57.33 ± 18.07	0.521	
V-50%th percentile ^a	71.57 ± 22.78	73.73 ± 16.41	0.087	
V-75%th percentile ^a	84.73 ± 22.92	89.49 ± 16.21	0.007 *	
V-90%th percentile ^a	96.37 ± 23.26	103.87 ± 16.69	0.001 *	
V-95%th percentile ^a	103.9 ± 24.52	112.62 ± 17.96	0.001 *	
V-skewness	-0.094 ± 0.211	-0.105 ± 0.233	0.785	
V-kurtosis	0.226 ± 0.463	0.127 ± 0.364	0.280	
V-entropy	3.871 ± 0.275	4.035 ± 0.095	0.001 *	
19				

^a Units of HU for CT value; * represents p < 0.05.

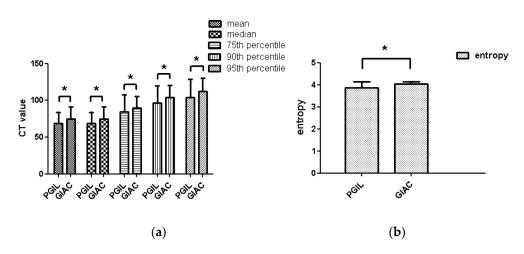

Figure 3. Histogram of the comparison of CTTA parameters between PGIL and GIAC in the venous phase; PGIL, primary gastrointestinal lymphoma; GIAC, gastrointestinal adenocarcinoma; * represents p < 0.05. (a) CT Value, (b) Entropy.

As shown in Table 5, A-5th, A-10th percentiles, A-entropy, V-mean, V-median, V-75th, V-90th, V-95th percentiles and V-entropy generated the higher AUC (AUC = 0.649; 0.628; 0.717; 0.607; 0.611; 0.636; 0.663; 0.671; 0.739, respectively) in differentiating PGIL from GIAC. Moreover, the combination of A-5th+V-median achieved the highest AUC values (0.746, p < 0.0001) (Figure 4), and the corresponding sensitivity and specificity were 81.7% and 64.8%, respectively. Representative cases of PGIL and GIAC were presented in Figures 5 and 6.

Table 5. Effectiveness of CTTA in differentiating PGIL from GIAC.

Parameters	AUC (95% Confidence Interval)	Cut-off	Sensitivity (%)	Specificity (%)	<i>p</i> -Value
A-5th percentile ^a	0.649 (0.560–0.730)	22	70	59.15	0.0023
A-10th percentile ^a	0.628 (0.540-0.711)	33	63.3	64.8	0.0093
A-entropy	0.717 (0.631–0.792)	3.96	68.33	71.83	< 0.0001
V-mean ^a	0.607 (0.517–0.691)	76.05	80.0	47.9	0.0321
V-median ^a	0.611 (0.522–0.695)	76.0	80.0	47.9	0.025
V-75th percentile ^a	0.636 (0.547–0.718)	87.0	73.33	53.52	0.0059
V-90th percentile ^a	0.663 (0.575–0.743)	92.8	58.33	70.42	0.0008
V-95th percentile ^a	0.671 (0.584–0.751)	100	58.33	71.83	0.0004
V-entropy	0.739 (0.656–0.812)	3.93	48.33	78.73	< 0.0001
V-median+ A-5th percentile	0.746 (0.663–0.818)	NS	81.7	64.8	<0.0001
V-median+ A-10th percentile	0.739 (0.650–0.832)	NS	83.3	62.0	<0.0001

Data in parentheses are ranges. "+" present combined diagnosis. Optimal area under the curve (AUC) values are in bold. ^a Units of Hounsfield Unit (HU) for CT value.

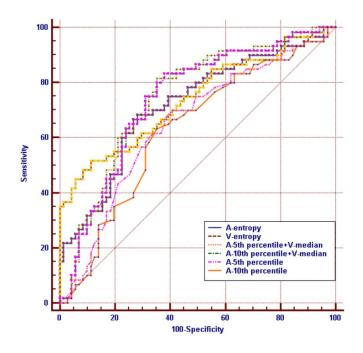

Figure 4. Receiver operating characteristic (ROC) analysis of every significant CTTA parameters. "+" present combined diagnosis. The A-5th+V-median shows the highest diagnosis efficiency, and its AUC is 0.746.

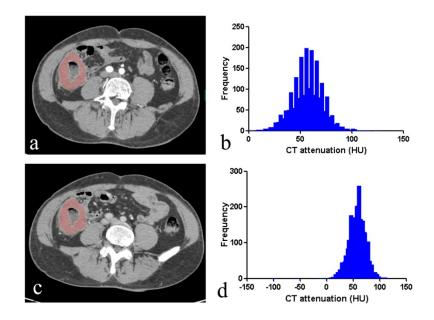

Figure 5. A 65-year-old male with primary intestinal non-Hodgkin lymphoma. CT images in axial arterial phase (**a**) and axial venous phase (**c**) show a coarse segmental wall thickening, with dilation of ileum with mild enhancement. The region of interest (ROI) was manually delineated along the edge of the lesion in arterial phase (**a**) and venous phase (**c**). Histograms of lesion in arterial phase (A-mean, 52.93 HU; A-5% percentile, 38HU; A-skewness, -0.32; A-kurtosis, 0.19; A-entropy, 3.99) (**b**) and venous phase (V-mean, 78.64 HU; V-median, 75HU; V-skewness, -0.13; V-kurtosis, 0.53; V-entropy, 3.89) (**d**) were shown.

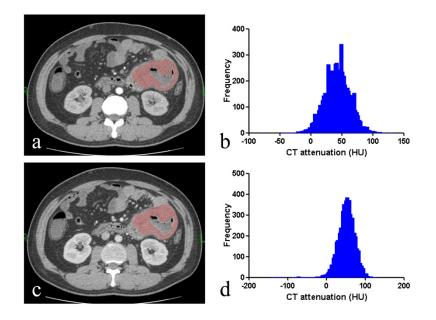

Figure 6. A 39-year-old male with intestinal adenocarcinoma. CT images in axial arterial phase (**a**) and axial venous phase (**c**) show concentric lumen narrowing with irregular edges with heterogenous enhancement. ROI was manually delineated along the edge of the lesion in arterial phase (**a**) and venous phase (**c**). Histograms of lesion in arterial phase (A-mean, 33.11 HU; A-5% percentile, 0HU; A-skewness, 0.002; A- kurtosis, 0.124; A-entropy, 3.959) (**b**) and venous phase (V-mean, 51.83 HU; V-median 55HU; V-skewness, 0.058; V-kurtosis, 0.001; V-entropy, 3.98) (**d**) were shown.

3.3. Prediction of Differentiation PGIL from GIAC

Binary logistic regression analyses were performed. The likelihood ratio from the logistic regression model containing all the predictors were statistically significant (p < 0.05, Table 6), indicating that the model was able to distinguish between patients with PGIL and GIAC.

	р	C F	Wals	36	р	Odds Ratio	95%CI for Odds Ratio	
	В	S.E.	vvais	df	r		Lower	Upper
A-5% percentile	-0.057	0.015	15.163	1	0.000	0.944	0.918	0.972
V-median	0.065	0.017	14.661	1	0.000	1.067	1.032	1.103
Constant	-3.124	1.021	9.360	1	0.002	0.044		

Table 6. Logistic regression predicting likelihood for differentiation PGIL from GIAC.

The model prediction equation was as follows:

$$P = \frac{1}{1 + e^{-(-3.124 + (-0.057) \times A5\% \text{ percentile} + 0.065 \times \text{Vmedian})}}$$
(1)

4. Discussion

Some studies demonstrated that CT texture analysis is useful in evaluating clinical stage, prognosis and the response to therapeutic treatment in many categories of gastrointestinal tumors, such as esophageal cancers [18], gastrointestinal stromal tumors [19,20], and colorectal cancers [21,22]. CT texture analysis contributed complementary prognostic information to interim fluorodeoxyglucose positron emission tomography (FDG-PET) in lymphoma patients [23]. One recent study demonstrated that quantitative parameters obtained in dual-energy spectral computed tomography provided high accuracy for differentiating primary small intestinal lymphoma from small bowel adenocarcinoma [24]. Differentiating PGIL from GIAC before treatment is challenging, and this investigation has demonstrated that it is possible to achieve it by CT texture analysis.

CT provides images with high spatial resolution in a very short time, together with its relative insensitivity to motion and breathing artefacts. Our results also illustrate it has highly consistent interclass correlation coefficient (ICC). The respiratory motion and intestinal peristalsis do not affect seriously the imaging quality and quantitative analysis. On contrast enhanced CT images, texture features reflect the distribution of the contrast agent between the intra- and extra-vascular extracellular space indirectly, which related to the effects of tumor vascular permeability. CT texture analysis is a reliable quantitative biomarker for the gastro-intestinal study [25–27].

In our study, there is no statistical difference in arterial phase for the mean or median CT value, and in the venous phase, the difference value for both mean and median CT attenuation between PGIL and GIAC is less than 6HU, which is statistically significant, reflecting the advantage of percentile and texture analysis. CT texture analysis may be a new quantitative biomarker to detect and provide more information for diagnosis.

Percentile in texture analysis has a good identifiable value, which is similar to the previous studies [16,19]. The reason for percentile in texture analysis been able to discriminate PGIL from GIAC is that CT attenuation corresponds to the degree of tumor enhancement, and higher attenuation demonstrates the degree of tumor enhancement, which may indicates the higher vascularity characterized by more aggressive tumors [21,28]. With regard to contrast-enhanced CT, the higher percentiles often reveal the blood perfusion in the lesion and the lower percentiles often indicate cystic degeneration and tissue necrosis. In the process of enhancement, both GIAC and PGIL showed a delayed enhancement pattern, but adenocarcinoma was more intensive than lymphoma, and with more necrotic composition. In our study, higher percentiles (5th and 10th) in arterial phase and lower percentiles (75th, 90th and 95th) in the venous phase demonstrated statistically significant differences between PGIL and GIAC. This is an interesting discovery in our research. GIAC mainly involve the mucosa, whereas the PGIL mainly involve the submucosa, with distinct arterial blood supply, thus the time and range of enhancement are different. It was reported that small bowel adenocarcinoma usually shows moderate enhancement [29], whereas small intestinal lymphoma tends to be more homogenous and shows less enhancement [30]. Hypoxia and decreased angiogenesis are characteristically related to necrosis which could illustrate the greater heterogeneity and variability captured on contrast-enhanced CT imaging [31]. Tumor heterogeneity was positively correlated with hypoxia in biology. Texture analysis can not only quantify the spatial variations in parametric maps, but also provide supplementary information compared with histogram-based measures of parametric maps [32].

During our study, lower entropy in both arterial and venous phase demonstrated statistically differences between PGIL and GIAC. Some research has demonstrated that entropy can predict the histopathological characteristics of gastric cancers, and has shown to be a promising preoperative prognostic biomarker [28,33]. Entropy, the indicator of inhomogeneity, represents the irregularity of the voxel distribution, which suggests tumor heterogeneity caused by necrosis, angiogenesis, and cellular density [34]. A possible reason may be that lymphoma has less heterogeneity than adenocarcinoma, and the enhancement characteristics in both arterial and venous phase reflect the blood supply. Entropy represents overall tumor complexity and may be the best marker for the heterogeneity of the tumor [35] and has shown to be a promising quantitative biomarker to detect and provide more information for diagnosis.

In our present study, there was no statistically significant difference in skewness and kurtosis between PGIL and GIAC in both arterial and venous phase, reflecting a limited role of them in differentiating PGIL from GIAC. Texture parameters may show different significance depending on the method of analysis and the type of tumor. In a histogram, skewness evaluates the asymmetry of the probability distribution of a real-valued random variable [36]. The possible reason may be the enhancement for PGIL and GIAC is not very obvious, whereas the distribution of them is relatively uniform, and the histomorphology of the GI tract itself has its own characteristics. The skewness and kurtosis are higher order statics, although entropy is the first or second order statics [37]. This may illustrate why skewness and kurtosis perform differently from entropy.

Our study indicated most CT texture analysis parameters had poor AUC values (<0.7), and the combination of A-5th+V-median generated the highest AUC (0.746) and limited accuracy (sensitivity 81.7%, specificity 64.8%) for distinguishing PGIL from GIAC. The existence of tissue necrosis and heterogeneity within these neoplasms, possibly render most CT texture analysis parameters ineffective while these characteristics may also the hallmarks for both PGIL and GIAC. We are interested to find out the sensitivity of the V-mean and the V-median is 80.0%, and the specificity of V-entropy is 88.7%, although the corresponding specificity and sensitivity are not satisfactory and the AUC value is not high overall, but in the actual diagnosis process, we can combine the CT texture analysis parameters with the clinical features for comprehensive diagnosis, rather than solely relying on CT texture analysis literature.

We established a binary regression model prediction equation based on A-5% percentile and V-median. As for the probability, if p < 0.5, PGIL would be more likely diagnosed, and if p > 0.5, GIAC would be considered first. Due to our limited number of patients, multicenter research with a large sample size may improve the regression prediction model equation diagnostic performance.

Two recent reviews summarized several quantitative imaging biomarkers which are useful in evaluating the treatment response and prognosis of gastric cancer, including apparent diffusion coefficient (ADC) from diffusion-weighted magnetic resonance imaging (DW-MRI), quantitative parameters from dynamic contrast-enhanced magnetic

11 of 13

resonance imaging (DCE-MRI), as well as standardized uptake value (SUV) from 18Ffluorodeoxyglucose positron emission tomography/computed tomography (18F-FDG PET/CT) [38,39]. One recent study demonstrated that in patients with diffuse large B-cell lymphoma (DLBCL) of colon, volumetric FDG parameters of non-colon lesions make greater contribution to patient prognosis than FDG uptake of the colon lesion [40].

At present, the gastro-intestinal quantitative studies are difficult and rare. This research could provide a reference value for further studies with large samples and contribute to the development of CT texture analysis, but our study has several restrictions. First of all, the study population was relatively small and scattered, and we need to refine them in our next step. Second, this was a retrospective study, therefore subjective biases existed in patient selection. Third, this preliminary study only utilized the first-order parameters of CT texture analysis, radiomic or machine learning would be involved in the next prospective study of multi-center with a large sample size. By the way, due to some unique physiological characteristics (rapid transit, alkaline content and IgA secretion), small bowel neoplasms are rare and comprise merely 1–3% of all gastrointestinal malignancies [41], and the identification of diagnostic discriminating differences between them may be difficult.

5. Conclusions

CT texture analysis parameters, especially the V-median+A-5th percentile, can be used as a quantitative tool to differentiate PGIL from GIAC.

Supplementary Materials: The following are available online at https://www.mdpi.com/2075-1 729/11/3/264/s1, Table S1: The interobserver agreement between two radiologists of different histogram parameters in both arterial and venous phase for patients with PGIL, Table S2: The interobserver agreement between two radiologists of different histogram parameters in both arterial and venous phase for patients in both arterial and venous phase for patients with PGIL, Table S2: The interobserver agreement between two radiologists of different histogram parameters in both arterial and venous phase for patients with GIAC.

Author Contributions: L.D. was responsible for data collection, writing of the manuscript and manuscript revisions; S.W. was responsible for data analysis and statistical analysis; Y.S., X.H. and D.H. designed the study; I.K. was responsible for manuscript revisions. Z.L. was responsible for project conceptualization and editing of the manuscript and should be considered the guarantor for the article. All authors have read and agreed to the published version of the manuscript.

Funding: This study has received funding by the National Natural Science Foundation of China (No. 81771801, 81801695, 81701657, and 81571642).

Institutional Review Board Statement: This retrospective study was approved by the Institutional Review of Tongji Hospital.

Informed Consent Statement: The requirement for informed consent was waived.

Data Availability Statement: The data presented in this study are available on request from the corresponding author. The data are not publicly available due to ethical.

Acknowledgments: I am greatly indebted Qiuxia Wang and Fangqin Tan for their technical support.

Conflicts of Interest: The authors declare no conflict of interest.

References

- Chang, S.T.; Menias, C.O. Imaging of Primary Gastrointestinal Lymphoma. Semin. Ultrasound CT MRI 2013, 34, 558–565. [CrossRef] [PubMed]
- Bautista-Quach, M.A.; Ake, C.D.; Chen, M.; Wang, J. Gastrointestinal lymphomas: Morphology, immunophenotype and molecular fea-tures. J. Gastrointest. Oncol. 2012, 3, 209–225. [PubMed]
- 3. Schottenfeld, D.; Beebe-Dimmer, J.L.; Vigneau, F.D. The Epidemiology and Pathogenesis of Neoplasia in the Small Intestine. *Ann. Epidemiol.* **2009**, *19*, 58–69. [CrossRef] [PubMed]
- 4. Ugurlu, M.M.; Asoglu, O.; Potter, D.D.; Barnes, S.A.; Harmsen, W.S.; Donohue, J.H. Adenocarcinomas of the Jejunum and Ileum: A 25-Year Experience. J. Gastrointest. Surg. 2005, 9, 1182–1188. [CrossRef] [PubMed]
- Wang, Y.G.; Zhao, L.Y.; Liu, C.Q.; Pan, S.C.; Chen, X.L.; Liu, K.; Zhang, W.H.; Yang, K.; Chen, X.Z.; Hu, J.K. Clinical characteristics and prognostic factors of primary gastric lymphoma: A retrospective study with 165 cases. *Medicine (Baltimore)* 2016, 95, e4250. [CrossRef]

- Nguyen, P.H.; Giraud, J.; Chambonnier, L.; Dubus, P.; Wittkop, L.; Belleannée, G.; Collet, D.; Soubeyran, I.; Evrard, S.; Rousseau, B.; et al. Characterization of Biomarkers of Tumorigenic and Chemoresistant Cancer Stem Cells in Human Gastric Carcinoma. *Clin. Cancer Res.* 2016, 23, 1586–1597. [CrossRef]
- Ibrahim, E.; Ezzat, A.A.; El-Weshi, A.N.; Martin, J.M.; Khafaga, Y.M.; Al Rabih, W.; Ajarim, D.S.; Al-Fouden, M.O.; Zucca, E. Primary intestinal diffuse large B-cell non-Hodgkin's lymphoma: Clinical features, man-agement, and prognosis of 66 patients. *Ann. Oncol.* 2001, 12, 53–58. [CrossRef]
- 8. Young, J.I.; Mongoue-Tchokote, S.; Wieghard, N.; Mori, M.; Vaccaro, G.M.; Sheppard, B.C.; Tsikitis, V.L. Treatment and Survival of Small-bowel Adenocarcinoma in the United States. *Dis. Colon Rectum* **2016**, *59*, 306–315. [CrossRef]
- 9. El-Galaly, T.C.; Villa, D.; Gormsen, L.C.; Baech, J.; Lo, A.; Cheah, C.Y. FDG-PET/CT in the management of lymphomas: Current status and future directions. *J. Intern. Med.* 2018, 284, 358–376. [CrossRef]
- 10. Galia, M.; Albano, D.; Narese, D.; Patti, C.; Chianca, V.; Di Pietto, F.; Mulè, A.; Grassedonio, E.; La Grutta, L.; Lagalla, R.; et al. Whole-body MRI in patients with lymphoma: Collateral findings. *Radiol. Med.* **2016**, *121*, 793–800. [CrossRef]
- 11. Aleman, B.M.; Haas, R.L.; Van Der Maazen, R.W. Role of radiotherapy in the treatment of lymphomas of the gastrointestinal tract. *Best Pract. Res. Clin. Gastroenterol.* 2010, 24, 27–34. [CrossRef]
- 12. Mishima, Y.; Terui, Y.; Yokoyama, M.; Nishimura, N.; Sakajiri, S.; Ueda, K.; Kuboki, Y.; Nakano, K.; Suzuki, K.; Nara, E.; et al. R-CHOP with dose-attenuated radiation therapy could induce good prognosis in gastric dif-fuse large B cell lymphoma. *Exp. Hematol. Oncol.* **2012**, *1*, 30. [CrossRef]
- 13. Gollub, M.J. Imaging of Gastrointestinal Lymphoma. Radiol. Clin. N. Am. 2008, 46, 287–312. [CrossRef]
- 14. Anzidei, M.; Napoli, A.; Zini, C.; A Kirchin, M.; Catalano, C.; Passariello, R. Malignant tumours of the small intestine: A review of histopathology, multidetector CT and MRI aspects. *Br. J. Radiol.* **2011**, *84*, 677–690. [CrossRef]
- 15. Lubner, M.G.; Smith, A.D.; Sandrasegaran, K.; Sahani, D.V.; Pickhardt, P.J. CT Texture Analysis: Definitions, Applications, Biologic Correlates, and Challenges. *Radiographics* **2017**, *37*, 1483–1503. [CrossRef]
- Lu, J.; Hu, D.; Tang, H.; Hu, X.; Shen, Y.; Li, Z.; Peng, Y.; Kamel, I. Assessment of tumor heterogeneity: Differentiation of periampullary neoplasms based on CT whole-lesion histogram analysis. *Eur. J. Radiol.* 2019, 115, 1–9. [CrossRef]
- 17. Dawson, I.M.P.; Cornes, J.S.; Morson, B.C. Primary malignant lymphoid tumours of the intestinal tract. Report of 37 cases with a study of factors influencing prognosis. *BJS* **1961**, *49*, 80–89. [CrossRef]
- Yip, C.; Landau, D.; Kozarski, R.; Ganeshan, B.; Thomas, R.; Michaelidou, A.; Goh, V. Primary Esophageal Cancer: Heterogeneity as Potential Prognostic Biomarker in Patients Treated with Definitive Chemotherapy and Radiation Therapy. *Radiology* 2014, 270, 141–148. [CrossRef]
- 19. Feng, C.; Lu, F.; Shen, Y.; Li, A.; Yu, H.; Tang, H.; Li, Z.; Hu, D. Tumor heterogeneity in gastrointestinal stromal tumors of the small bowel: Volumetric CT texture analysis as a potential biomarker for risk stratification. *Cancer Imaging* **2018**, *18*, 1–8. [CrossRef]
- 20. Choi, I.Y.; Yeom, S.K.; Cha, J.; Cha, S.H.; Lee, S.H.; Chung, H.H.; Lee, C.M.; Choi, J. Feasibility of using computed tomography texture analysis parameters as imaging biomarkers for predicting risk grade of gastrointestinal stromal tumors: Comparison with visual inspection. *Abdom. Radiol.* **2019**, *44*, 2346–2356. [CrossRef]
- Ng, F.; Ganeshan, B.; Kozarski, R.; Miles, K.A.; Goh, V. Assessment of Primary Colorectal Cancer Heterogeneity by Using Whole-Tumor Texture Analysis: Contrast-enhanced CT Texture as a Biomarker of 5-year Survival. *Radiology* 2013, 266, 177–184. [CrossRef] [PubMed]
- 22. Andersen, I.R.; Thorup, K.; Andersen, M.B.; Olesen, R.; Mortensen, F.V.; Nielsen, D.T.; Rasmussen, F. Texture in the monitoring of regorafenib therapy in patients with colorectal liver metas-tases. *Acta Radiol.* **2019**, *60*, 1084–1093. [CrossRef]
- Ganeshan, B.; Miles, K.A.; Babikir, S.; Shortman, R.; Afaq, A.; Ardeshna, K.M.; Groves, A.M.; Kayani, I. CT-based texture analysis potentially provides prognostic information complementary to interim fdg-pet for patients with hodgkin's and aggressive non-hodgkin's lymphomas. *Eur. Radiol.* 2017, 27, 1012–1020. [CrossRef] [PubMed]
- Yang, C.-B.; Yu, N.; Jian, Y.-J.; Yu, Y.; Duan, H.-F.; Zhang, X.-R.; Ma, G.-M.; Guo, Y.; Duan, X. Spectral CT Imaging in the Differential Diagnosis of Small Bowel Adenocarcinoma From Primary Small Intestinal Lymphoma. *Acad. Radiol.* 2019, 26, 878–884. [CrossRef] [PubMed]
- 25. Goh, V.; Sanghera, B.; Wellsted, D.M.; Sundin, J.; Halligan, S. Assessment of the spatial pattern of colorectal tumour perfusion estimated at perfusion CT using two-dimensional fractal analysis. *Eur. Radiol.* **2009**, *19*, 1358–1365. [CrossRef] [PubMed]
- 26. Yardimci, A.H.; Sel, I.; Bektas, C.T.; Yarikkaya, E.; Dursun, N.; Bektas, H.; Afsar, C.U.; Gursu, R.U.; Yardimci, V.H.; Ertas, E.; et al. Computed tomography texture analysis in patients with gastric cancer: A quantitative imaging biomarker for preoperative evaluation before neoadjuvant chemotherapy treatment. *Jpn. J. Radiol.* **2020**, *38*, 553–560. [CrossRef]
- 27. Prezzi, D.; Owczarczyk, K.; Bassett, P.; Siddique, M.; Breen, D.J.; Cook, G.J.R.; Goh, V. Adaptive statistical iterative reconstruction (ASIR) affects CT radiomics quantification in primary colorectal cancer. *Eur. Radiol.* **2019**, *29*, 5227–5235. [CrossRef]
- Giganti, F.; Antunes, S.; Salerno, A.; Ambrosi, A.; Marra, P.; Nicoletti, R.; Orsenigo, E.; Chiari, D.; Albarello, L.; Staudacher, C.; et al. Gastric cancer: Texture analysis from multidetector computed tomography as a potential preoperative prognostic biomarker. *Eur. Radiol.* 2016, 27, 1831–1839. [CrossRef]
- 29. Buckley, J.A.; Fishman, E.K. CT evaluation of small bowel neoplasms: Spectrum of disease. *Radiographics* **1998**, *18*, 379–392. [CrossRef]
- 30. Gore, R.M.; Mehta, U.K.; Berlin, J.W.; Rao, V.; Newmark, G.M. Diagnosis and staging of small bowel tumours. *Cancer Imaging* 2006, *6*, 209–212. [CrossRef]

- Chee, C.G.; Kim, Y.H.; Lee, K.H.; Lee, Y.J.; Park, J.H.; Lee, H.S.; Ahn, S.; Kim, B. CT texture analysis in patients with locally advanced rectal cancer treated with neoadjuvant chemoradiotherapy: A potential imaging biomarker for treatment response and prognosis. *PLoS ONE* 2017, 12, e0182883. [CrossRef]
- 32. Alic, L.; Van Vliet, M.; Van Dijke, C.F.; Eggermont, A.M.M.; Veenland, J.F.; Niessen, W. Heterogeneity in DCE-MRI parametric maps: A biomarker for treatment response? *Phys. Med. Biol.* **2011**, *56*, 1601–1616. [CrossRef]
- 33. Liu, S.; Ji, C.; Zheng, H.; Pan, X.; Zhang, Y.; Guan, W.; Chen, L.; Li, W.; He, J.; Ge, Y.; et al. Application of CT texture analysis in predicting histopathological characteristics of gastric cancers. *Eur. Radiol.* **2017**, *27*, 4951–4959. [CrossRef]
- 34. Li, J.; Lu, J.; Liang, P.; Li, A.; Hu, Y.; Shen, Y.; Hu, D.; Li, Z. Differentiation of atypical pancreatic neuroendocrine tumors from pancreatic ductal adenocarcinomas: Using whole-tumor CT texture analysis as quantitative biomarkers. *Cancer Med.* **2018**, *7*, 4924–4931. [CrossRef]
- 35. Miles, K.A.; Ganeshan, B.; Hayball, M.P. CT texture analysis using the filtration-histogram method: What do the measurements mean? *Cancer Imaging* **2013**, *13*, 400–406. [CrossRef]
- Moon, W.K.; Choi, J.W.; Cho, N.; Park, S.H.; Chang, J.M.; Jang, M.; Kim, K.G. Computer-aided analysis of ultrasound elasticity images for classification of benign and ma-lignant breast masses. *AJR Am. J. Roentgenol.* 2010, 195, 1460–1465. [CrossRef]
- 37. Ganeshan, B.; Miles, K.A. Quantifying tumour heterogeneity with CT. Cancer Imaging 2013, 13, 140–149. [CrossRef]
- Giganti, F.; Tang, L.; Baba, H. Gastric cancer and imaging biomarkers: Part 1—A critical review of DW-MRI and CE-MDCT findings. *Eur. Radiol.* 2019, 29, 1743–1753. [CrossRef]
- 39. Tang, L.; Wang, X.-J.; Baba, H.; Giganti, F. Gastric cancer and image-derived quantitative parameters: Part 2—a critical review of DCE-MRI and 18F-FDG PET/CT findings. *Eur. Radiol.* **2020**, *30*, 247–260. [CrossRef]
- Lim, C.H.; Hyun, S.H.; Moon, S.H.; Cho, Y.S.; Choi, J.Y.; Lee, K.-H. Comparison of the prognostic values of 18F-fluorodeoxyglucose parameters from colon and non-colon sites of involvement in diffuse large B-cell lymphoma of the colon. *Sci. Rep.* 2020, 10, 1–10. [CrossRef]
- 41. North, J.H.; Pack, M.S. Malignant tumors of the small intestine: A review of 144 cases. Am. Surg. 2000, 66, 46–51. [PubMed]