Supplementary Materials

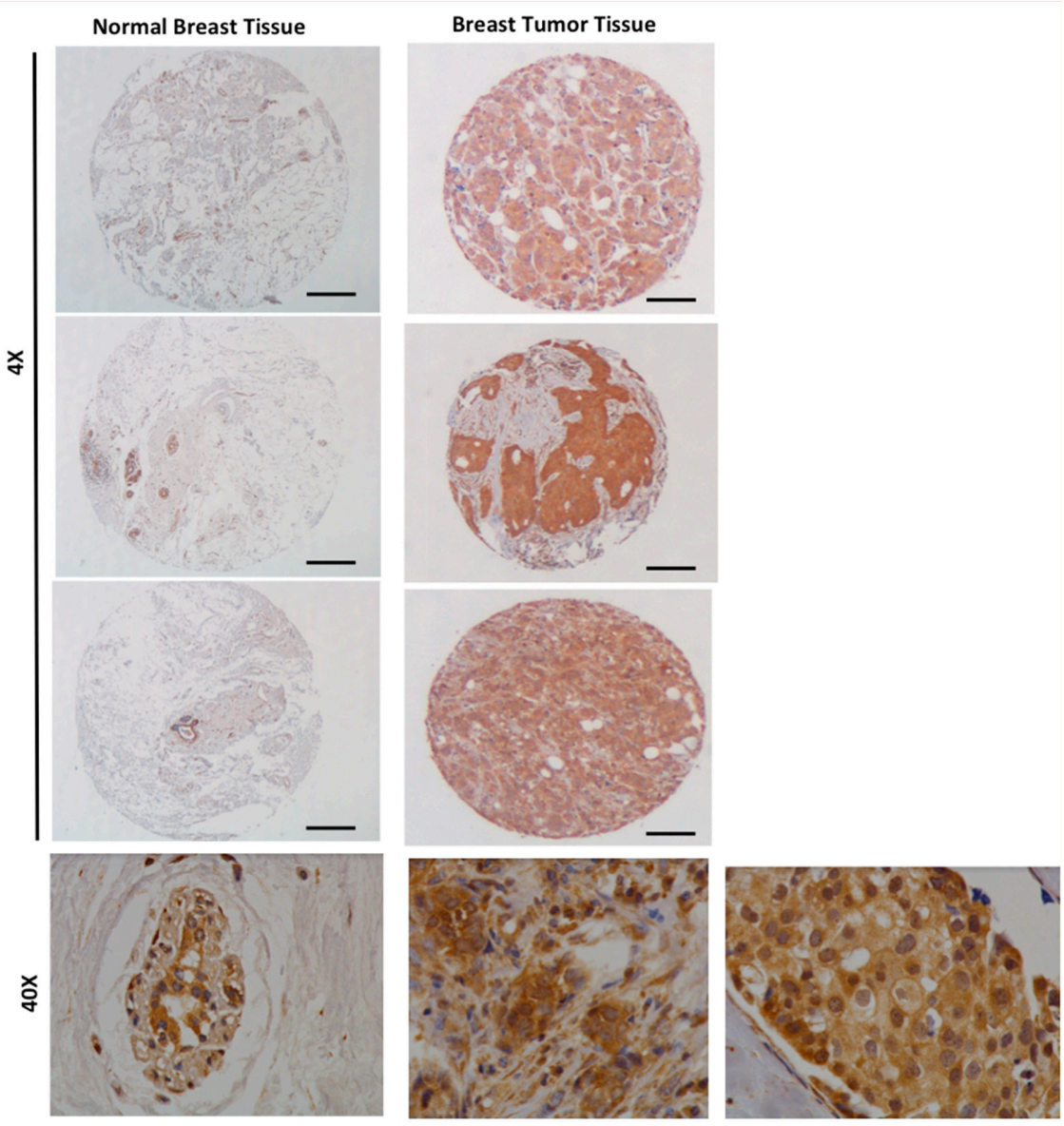


Figure S1. Intensity of CRKL staining in normal breast tissues and breast cancer tissue samples at 4x and 40x magnification. For the normal tissue at 40x magnification only the ductal region which has more intensity is presented. Ductal regions were excluded from the analysis of staining intensity.