



Perspective Informed Consent for Endoscopic Biliary Drainage: Time for a New Paradigm

Marco Spadaccini ^{1,2,*}, Cecilia Binda ³, Alessandro Fugazza ¹, Alessandro Repici ^{1,2}, Ilaria Tarantino ⁴, Carlo Fabbri ³, Luigi Cugia ⁵, Andrea Anderloni ¹ and on behalf of the Interventional Endoscopy & Ultra Sound (I-EUS) Group [†]

- ¹ Digestive Endoscopy Unit, Department of Gastroenterology, Humanitas Clinical and Research Center, IRCCS, 20089 Rozzano, Milan, Italy; alessandro.fugazza@humanitas.it (A.F.); alessandro.repici@hunimed.eu (A.R.); andrea.anderloni@humanitas.it (A.A.)
- ² Department of Biomedical Sciences, Humanitas University, 20090 Pieve Emanuele, Milan, Italy
- ³ Digestive Endoscopy and Gastroenterology Unit, Department of Gastroenterology, AUSL Romagna, Morgagni-Pierantoni Hospital and Bufalini Hospital, 47100 Forli, Forlì-Cesena, Italy; cecilia.binda@gmail.com (C.B.); carlo.fabbri@auslromagna.it (C.F.)
- ⁴ Digestive Endoscopy and Gastroenterology Unit, Department of Gastroenterology, Istituto Mediterraneo per i Trapianti e Terapie ad Alta Specializzazione (IsMeTT/UPMC), 90127 Palermo, Italy; itarantino74@gmail.com
- ⁵ Gastroenterology and Digestive Endoscopy Department, Azienda Ospedaliero Universitaria Sassari, 07100 Sassari, Italy; luigi.cugia@aousassari.it
- * Correspondence: marco.spadaccini@humanitas.it
- + Collaborators of Interventional Endoscopy & Ultra Sound (I-EUS) Group is provided in the Acknowledgments.

Abstract: Endoscopic retrograde cholangiopancreatography (ERCP) is considered as the first option in the management of malignant biliary obstruction. In case of ERCP failure, percutaneous transhepatic biliary drainage (PTBD) has been conventionally considered as the preferred rescue strategy. However, the use of endoscopic ultrasound (EUS) for biliary drainage (EUS-BD) has proved similarly high rates of technical success, when compared to PTBD. As a matter of fact, biliary drainage is maybe the most evident paradigm of the increasing interconnection between ERCP and EUS, and obtaining an adequate informed consent (IC) is an emerging issue. The aim of this commentary is to discuss the reciprocal roles of ERCP and EUS for malignant biliary obstruction, in order to provide a guide to help in developing an appropriate informed consent reflecting the new biliopancreatic paradigm.

Keywords: biliary tract; pancreatobiliary; intervention EUS

1. Introduction

Endoscopic retrograde cholangiopancreatography (ERCP) is considered as the first option in the management of malignant biliary obstruction, with rates of successful deep cannulation ranging from 89% to 92% using conventional techniques [1–3]. Common causes of ERCP failure may include periampullary diverticulum or ampullary distortion due to malignant infiltration [4], nevertheless advanced endoscopic techniques (i.e., double wire-guided technique, pre-cut, transpancreatic papillary septotomy) have shown to improve cannulation rates by up to 97% in such cases [5,6]. Sometimes the papilla remains non-accessible at all because of gastric outlet obstruction (GOO) or surgically altered gastrointestinal (GI) anatomy due to different (benign or malignant) conditions [4,7]. In case of ERCP failure, percutaneous transhepatic biliary drainage (PTBD) has been conventionally considered as the preferred rescue strategy because of its high success rate. However, the significant rate of adverse events (i.e., tube dislodgement/occlusion, cholangitis) significantly contribute to reducing the quality of life of our patients [8,9].

In this regard, endoscopic ultrasound (EUS) for biliary drainage (EUS-BD) was first performed in 2001 by Giovannini et al. [10] and, since then, it has shown rates of technical success comparable to PTBD. Further, lower risks of both adverse events and need for



Citation: Spadaccini, M.; Binda, C.; Fugazza, A.; Repici, A.; Tarantino, I.; Fabbri, C.; Cugia, L.; Anderloni, A.; on behalf of the Interventional Endoscopy & Ultra Sound (I-EUS) Group. Informed Consent for Endoscopic Biliary Drainage: Time for a New Paradigm. *Medicina* 2022, *58*, 331. https://doi.org/10.3390/ medicina58030331

Academic Editor: Gaetano Gallo

Received: 12 December 2021 Accepted: 8 February 2022 Published: 22 February 2022

Publisher's Note: MDPI stays neutral with regard to jurisdictional claims in published maps and institutional affiliations.



Copyright: © 2022 by the authors. Licensee MDPI, Basel, Switzerland. This article is an open access article distributed under the terms and conditions of the Creative Commons Attribution (CC BY) license (https:// creativecommons.org/licenses/by/ 4.0/). reintervention were reported in several studies and a meta-analysis [11–15]. As a matter of fact, biliary drainage is maybe the most evident paradigm of the increasing interconnection between ERCP and EUS [16]. The complementarity between the two techniques nowadays is becoming more and more evident, changing the essence of biliopancreatic endoscopy itself, with implications for different aspects beyond the endoscopic room. Obtaining an adequate informed consent (IC) is for sure one of those aspects. This troublesome, but underestimated issue, is often taken for granted, even if remaining a fundamental legal and ethical principle before any (endoscopic) procedures.

The aim of this commentary is to discuss the reciprocal roles of ERCP and EUS for malignant biliary obstruction, in order to provide a guide to help in developing an appropriate informed consent reflecting the new biliopancreatic paradigm.

2. From General Principles to Our Starting Point

The principle of IC is based on the human right for autonomy and self-determination [17,18]. However, it is not only required by ethical aspects, but also incorporated in legal requirements. A number of legal judgements have been raised from problems in achieving fully-informed consent, and these judgements have clarified the interpretation of consent with particular emphasis on the provision of information [19]. Appropriate IC procedures must include information about the (1) *mechanisms of action*, (2) the balance between *benefits and risks*, and (3) the *alternative treatments*. Moreover, the presentation must be as *clear* as possible [20,21] in order to result first in the patient understanding what the procedure will involve, and then in his/her agreeing (or declining).

Focusing on the management of malignant biliary obstruction (MBO), in order to match these ideal requirements for an optimal IC process, we first had to face several questions [22] to set a steady starting point. At the present, several national and international endoscopy societies shared IC form templates to be signed before different endoscopic procedures (upper endoscopy, colonoscopy, EUS, ERCP, ...) in order to propose a standardized approach to our patients. Even if considering the perspective of a common behavior as the winning strategy for such issue, all the proposed forms show a "technique-based" design. If it is adequate for most pure diagnostic procedures, the advances in interventional endoscopy are rapidly increasing the number of weapons available to the endoscopist to achieve one aim (i.e., to resect a GI lesion, to perform a biliary drainage), thus, as happened in surgery in the last years, we should probably change the way of thinking endoscopy and related IC, moving to a "goal-based" IC, overcoming the concept of "technique-based" ones [19].

For instance, EUS-BD is already considered a treatment option according to the ESGE Guidelines [23,24], as evidence supports an integrated ERCP/EUS approach. Is it still acceptable to re-scheduled a second procedure if the standard ERCP approach fails due to the lack of an explicit IC? As a matter of fact, we do not wake the patient up, ask for the consent and reschedule a patient before using an advanced endoscopic technique (i.e., fistulotomy) if the standard transpapillary drainage fails. We just include that strategy within the ERCP borders, and do it when needed. Why should we not widen those borders? Who fixed them? After all, if we look deep into it, choledocoduodenostomy could be considered as an EUS-guided pre-cut differing from what we are used to do with a needle knife by a couple of centimeters and, possibly, by the type of the stent.

This approach would permit one to provide the best chance to reach our goal in a single endoscopic session, avoiding a second sedation, longer hospital stays, and inconvenient costs [25–28].

With the aim to create a common document addressing this troublesome issue, through a modified Delphi process [29], an ad-hoc commission of the Interventional Endoscopy & Ultra Sound group (I-EUS) created a dedicated IC form focused on the aim of the procedure, namely biliary drainage, more than on technical aspects [22]. Different mechanisms of action, namely ERCP and EUS-guided procedures, with their main risks, were included in an easy-to-understand, illustrated form, in order to obtain a more conscious understanding.

3. Mechanisms of Action

3.1. Endoscopic Retrograde Cholangiopancreatography (ERCP)

At the moment, ERCP is considered as the first option in the management of malignant biliary obstruction. It consists in using a duodenoscope to reach the second portion of the duodenum. The bile duct is then accessed through the papilla and the drainage is obtained by placing a biliary stent to restore the bile flow toward the duodenum [23]. As mentioned above several advanced techniques have been developed, over the past years, to improve cannulation success rates, including precut (papillotomy vs. fistulotomy), the double-guidewire technique, and pancreatic duct access-assisted cannulation [5,30].

3.2. EUS-Guided Rendezvous

When the papilla is accessible, EUS-guided rendezvous (EUS-RV) may be considered as a salvage technique in case deep cannulation cannot be achieved [31]. This approach can be performed using either an extrahepatic or transhepatic access using a linear echoendoscope puncturing the dilated biliary system with a 19-gauge needle, obtaining a cholangiogram, and advancing guidewire downstream through the papilla into the duodenum. Thus, the distal end of the guidewire might be grasped and withdrawn via the accessory channel of the scope and a conventional ERCP is performed. Otherwise, biliary cannulation may be re-attempted using a standard duodenoscope along the guidewire [32].

3.3. EUS-Guided Choledochoduodenostomy

EUS-guided choledochoduodenostomy (EUS-CDS) results in the connection of the duodenum and the dilated common bile duct (CBD) [33]. After failed ERCP, it may be used in patients with distal biliary obstruction. The CBD is identified by a linear echoendoscope and accessed through a 19-gauge needle. A biliary guidewire is then coiled into the biliary tree and the newly created tract is dilated over the guidewire (balloon dilator vs. cystotome) before proceeding to stent placement. If an electrocautery-enhanced (EC) system is being used, access, tract dilation and stent placement are all performed simultaneously. Following initial experiences with plastic stents, the high rates of complications (42.86% vs. 13.08% [34]) suggested the use of metallic ones. Further technical improvements were achieved by providing anchorage across non-adherent luminal structures through using a fully covered lumen-apposing self-expanding metal stent (LAMS). Moreover, as already mentioned, the use of an EC-LAMS may help in reducing stent deployment time [35–37].

3.4. EUS-Guided Hepaticogastrostomy

EUS-guided hepaticogastrostomy (EUS-HGS) is a feasible option when transpapillary or transduodenal forms of biliary drainage are prevented because of GOO and surgically altered GI anatomy. With a linear echoendoscope, a dilated left intrahepatic bile duct is identified from the stomach, and then punctured. Thus, a cholangiogram is performed in order to confirm needle placement, then a guidewire is advanced downstream into the CBD, followed by stent placement through the gastric wall.

3.5. EUS-Guided Gallbladder Drainage

EUS-GBD can be performed to manage a patient with distal MBO as a rescue treatment when neither ERCP nor other EUS-BD techniques are feasible. In order to permit an effective procedure, the biliary obstruction is distal to the cystic duct takeoff, and the cystic duct patency should be confirmed [38–40]. Once the gallbladder is identified by a linear echoendoscope from either duodenal bulb or gastric antrum, it is accessed through a 19-gauge needle (followed by guidewire coiling, tract dilation and stent placement) or directly using electrocautery-enhanced (EC) systems, decreasing the procedure time as mentioned for EUS-CDS.

As already mentioned, from the patient point of view, the complexity and the similarities among the procedures require proper illustrations for a more conscious understanding (Figure 1). Further, this figure was made to clearly report the risk of adverse events (AEs) of the different procedures. As a matter of fact, if AEs have been widely investigated for ERCP, available literature lacks conclusive definitions and classifications of AEs for EUS-guided techniques. For instance, there is still heterogeneity in defining what is "early" and "delayed" in case of adverse events such as bleeding and/or stent migration [41], and only a few studies are able to grade severity of AEs according to a shared score such as ASGE Lexicon [42]. Recent comprehensive reviews [43,44] reported adverse event rates between 10% to 20% for EUS-based treatment approaches, which included bleeding (4.03%), bile leakage (4.03%), pneumoperitoneum (3.02%), stent migration (2.68%), cholangitis (2.43%), abdominal pain (1.51%), and peritonitis (1.26%) [43]. However, simplified data based on the most recent evidences were reported in Figure 1, in order to provide a useful tool, as evidence-based as possible, for counseling support.

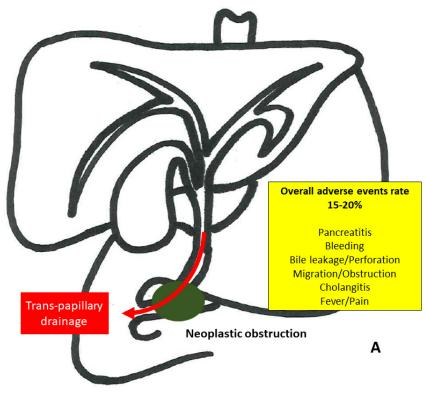

Figure 1. Cont.

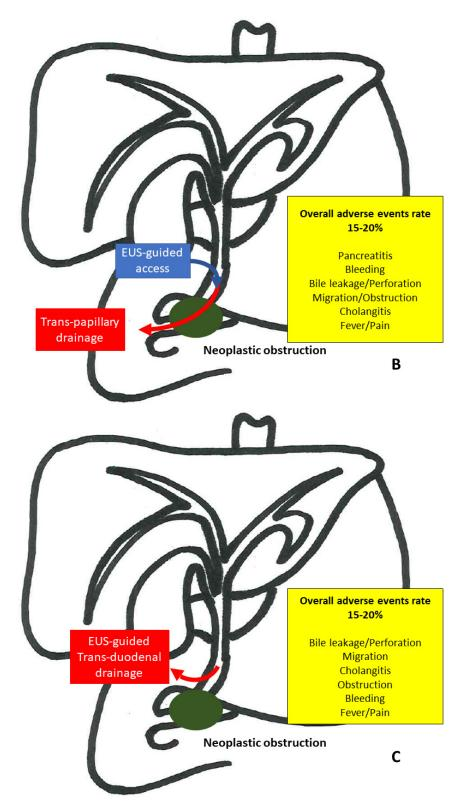

Figure 1. Cont.

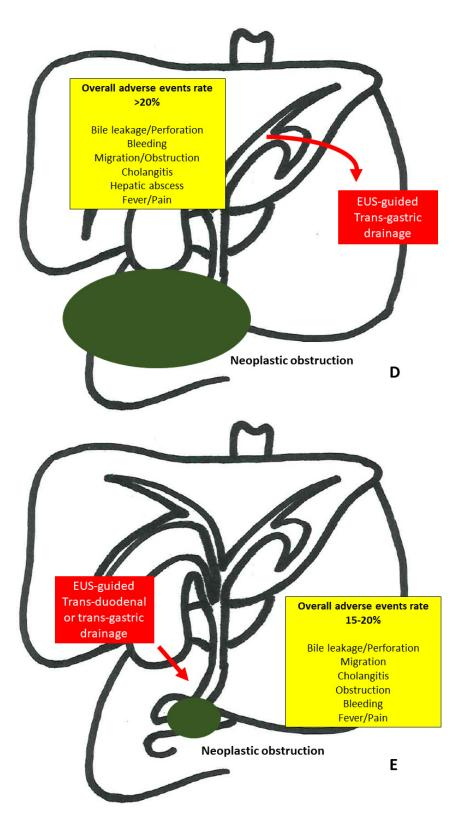

Figure 1. (A) Endoscopic Retrograde Cholangiopancreatography (ERCP); (B) EUS-Guided Rendezvous; (C) EUS-Guided Choledochoduodenostomy; (D) EUS-Guided Hepaticogastrostomy; (E) EUS-Guided Gallbladder Drainage.

If different mechanisms of action and possible risks must be stated explicitly, considering the evolving scenario in interventional EUS, it may still not be the time for reporting in the IC form a unique step-by-step approach because of the risk of being rapidly overcome by more and more recent evidence. Considering the purpose of this commentary, we reported in Figure 2 the behavior we proposed in case of ERCP failure, aware that local expertise have a strong role in choosing the preferred strategy.

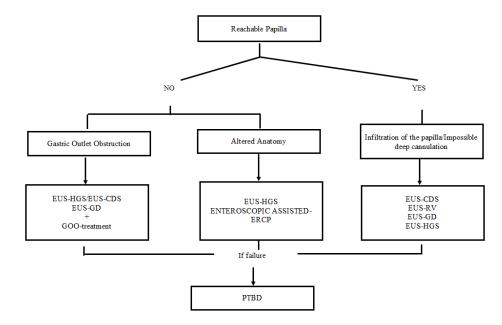

Figure 2. The proposed behavior in case of ERCP failure. EUS-GD may represent a possible rescue strategy in case of the failure of conventional EUS-guided approaches when cystic duct patency has been confirmed. Endoscopic Retrograde Cholangiopancreatography (ERCP); EUS-Guided Rendezvous (EUS-RV); EUS-Guided Choledochoduodenostomy (EUS-CDS); EUS-Guided Hepaticogastrostomy (EUS-HGS); EUS-Guided Gallbladder Drainage (EUS-GD), percutaneous transhepatic biliary drainage (PTBD).

The best EUS-guided technique still needs to be chosen on a patient-based approach, and several studies have already been questioning the role of ERCP as first line treatment in case of MBO, showing similar technical and clinical success when compared to EUS-BD [45–49]. In the future, considering that the risk of procedure-related pancreatitis is theoretically absent in EUS-BD, it may be used as the first line palliative modality in selected cases where the expertise is available.

4. Conclusions and Future Perspective

In the medical field, problems with consent may occur because clinicians sometimes undervalue the need of patients for information, and they may feel pressured into consenting to a procedure or too scared to do it, because of an inadequate dialogue. This can be mainly caused by over-emphasis of either the benefits or the risks of a particular treatment, and shortage of time. This easy to use tool for improving our consent form for biliary drainage may facilitate, but not replace, the role (and the time) of the clinicians who need to consider personally discussing the planned procedure with patients.

Looking at the future, the development of a goal-driven informed consent for biliary drainage may be the forerunner of a different way of thinking for the consent forms in endoscopy, and endoscopy itself, since intricate situations may require manifold approaches. For instance, advanced endoscopic resections (ESD vs. EMR vs. FTR vs. ...), the management of gastric outlet obstruction (dilation vs. stent placement vs. EUS guided gastro-enteric anastomosis) and emergency procedures may only be the most obvious matches for this paradigm. In this regard, in order not to relegate these issues as a matter of bureaucracy, we do not want to chase the reality after it already happened, but take advantage of these insights to delineate the path we are aiming toward. Thus, if, as in this case, our aim is biliary drainage, we can imagine this consent form as the first step toward a multidisciplinary form instructing the patient that, in the context of a hybrid suite, he/she will have the problem solved with the best possible approach (ERCP/EUS/PTBD) by an endoscopist, or an interventional radiologist (or, why not, a hybrid clinicians) in case of ERCP/EUS failure. The steps to be done are many, but the path does not seem so steep anymore.

Author Contributions: Conceptualization, M.S., C.B., A.F., A.R., I.T., C.F., L.C. and A.A.; methodology, M.S., C.B., A.F., A.R., I.T., C.F., L.C. and A.A.; nvestigation, M.S., C.B., A.F., A.R., I.T., C.F., L.C. and A.A.; resources, M.S., C.B., A.F., A.R., I.T., C.F., L.C. and A.A.; data curation, M.S., C.B., A.F., A.R., I.T., C.F., L.C. and A.A.; writing—original draft preparation, M.S., C.B. and A.F.; writing—review and editing, M.S., C.B. and A.F.; supervision, A.R., I.T., C.F., L.C. and A.A. All authors have read and agreed to the published version of the manuscript.

Funding: This research received no external funding.

Institutional Review Board Statement: Not applicable.

Informed Consent Statement: Not applicable.

Data Availability Statement: Not applicable.

Acknowledgments: Interventional Endoscopy & Ultra Sound (I-EUS) Group: Arnaldo Amato, Francesco Auriemma, Fabio Cipolletta, Mauro Lovera, Mauro Manno, Laura Ottaviani, Giacomo Tamanini.

Conflicts of Interest: The authors declare no conflict of interest.

Abbreviations

Endoscopic retrograde cholangiopancreatography (ERCP), gastric outlet obstruction (GOO), gastrointestinal (GI), percutaneous transhepatic biliary drainage (PTBD), endoscopic ultrasound (EUS), endoscopic ultrasound for biliary drainage (EUS-BD), informed consent (IC), malignant biliary obstruction (MBO), Interventional Endoscopy & Ultra Sound group (I-EUS), EUS-guided rendezvous (EUS-RV), EUS-guided choledochoduodenostomy (EUS-CDS), electrocautery-enhanced (EC), lumen-apposing self-expanding metal stent (LAMS), EUS-guided hepaticogastrostomy (EUS-HGS).

References

- Enochsson, L.; Swahn, F.; Arnelo, U.; Nilsson, M.; Löhr, M.; Persson, G. Nationwide, population-based data from 11,074 ERCP procedures from the Swedish Registry for Gallstone Surgery and ERCP. *Gastrointest. Endosc.* 2010, 72, 1175–1184.e1. [CrossRef] [PubMed]
- DeBenedet, A.T.; Elmunzer, B.J.; McCarthy, S.T.; Elta, G.H.; Schoenfeld, P.S. Intraprocedural quality in endoscopic retrograde cholangiopancreatography: A meta-analysis. *Am. J. Gastroenterol.* 2013, 108, 1696–1704. [CrossRef] [PubMed]
- Peng, C.; Nietert, P.J.; Cotton, P.B.; Lackland, D.T.; Romagnuolo, J. Predicting native papilla biliary cannulation success using a multinational Endoscopic Retrograde Cholangiopancreatography (ERCP) Quality Network. *BMC Gastroenterol.* 2013, 13, 147. [CrossRef] [PubMed]
- Balik, E.; Eren, T.; Keskin, M.; Ziyade, S.; Bulut, T.; Buyukuncu, Y.; Yamaner, S. Parameters That May Be Used for Predicting Failure during Endoscopic Retrograde Cholangiopancreatography. J. Oncol. 2013, 2013, 201681. [CrossRef]
- Fugazza, A.; Troncone, E.; Amato, A.; Tarantino, I.; Iannone, A.; Donato, G.; D'Amico, F.; Mogavero, G.; Amata, M.; Fabbri, C.; et al. Difficult biliary cannulation in patients with distal malignant biliary obstruction: An underestimated problem? *Dig. Liver Dis.* 2021, 4. [CrossRef] [PubMed]
- 6. Huang, C.; Kung, J.; Liu, Y.; Tse, A.; Datta, A.; Singh, I.; Eysselein, V.E.; Reicher, S. Use of double wireguided technique and transpancreatic papillary septotomy in difficult ERCP: 4-year experience. *Endosc. Int. Open* **2016**, *4*, E1107–E1110.
- Fugazza, A.; Anderloni, A.; Paduano, D.; Badalamenti, M.; Maselli, R.; Carrara, S.; Gabbiadini, R.; Colombo, M.; Spadaccini, M.; Cappello, A.; et al. Underwater cap-assisted endoscopic retrograde cholangiopancreatography in patients with surgically altered anatomy: A pilot study. *Endoscopy* 2021, 53, 927–931. [CrossRef] [PubMed]
- 8. Nennstiel, S.; Weber, A.; Frick, G.; Haller, B.; Meining, A.; Schmid, R.M.; Neu, B. Drainage-related Complications in Percutaneous Transhepatic Biliary Drainage: An Analysis Over 10 Years. J. Clin. Gastroenterol. 2015, 49, 764–770. [CrossRef]
- Baniya, R.; Upadhaya, S.; Madala, S.; Subedi, S.C.; Shaik Mohammed, T.; Bachuwa, G. Endoscopic ultrasound-guided biliary drainage versus percutaneous transhepatic biliary drainage after failed endoscopic retrograde cholangiopancreatography: A meta-analysis. *Clin. Exp. Gastroenterol.* 2017, 10, 67–74. [CrossRef]

- Giovannini, M.; Moutardier, V.; Pesenti, C.; Bories, E.; Lelong, B.; Delpero, J.R. Endoscopic ultrasoundguided bilioduodenal anastomosis: A new technique for biliary drainage. *Endoscopy* 2001, 33, 898–900. [CrossRef]
- 11. Bapaye, A.; Dubale, N.; Aher, A. Comparison of endosonography-guided vs. percutaneous biliary stenting when papilla is inaccessible for ERCP. *United Eur. Gastroenterol. J.* 2013, 1, 285–293. [CrossRef] [PubMed]
- Khashab, M.A.; Valeshabad, A.K.; Afghani, E.; Singh, V.K.; Kumbhari, V.; Messallam, A.; Saxena, P.; El Zein, M.; Lennon, A.M.; Canto, M.I.; et al. A comparative evaluation of EUS-guided biliary drainage and percutaneous drainage in patients with distal malignant biliary obstruction and failed ERCP. *Dig. Dis. Sci.* 2015, 60, 557–565. [CrossRef] [PubMed]
- 13. Lee, T.H.; Choi, J.H.; Park, H.; Song, T.J.; Kim, D.U.; Paik, W.H.; Hwangbo, Y.; Lee, S.S.; Seo, D.W.; Lee, S.K.; et al. Similar Efficacies of Endoscopic Ultrasound-guided Transmural and Percutaneous Drainage for Malignant Distal Biliary Obstruction. *Clin. Gastroenterol. Hepatol.* **2016**, *14*, 1011–1019.e3. [CrossRef] [PubMed]
- 14. Moole, H.; Bechtold, M.L.; Forcione, D.; Puli, S.R. A meta-analysis and systematic review: Success of endoscopic ultrasound guided biliary stenting in patients with inoperable malignant biliary strictures and a failed ERCP. *Medicine* **2017**, *96*, e5154. [CrossRef] [PubMed]
- Sharaiha, R.Z.; Khan, M.A.; Kamal, F.; Tyberg, A.; Tombazzi, C.R.; Ali, B.; Tombazzi, C.; Kahaleh, M. Efficacy and safety of EUS-guided biliary drainage in comparison with percutaneous biliary drainage when ERCP fails: A systematic review and meta-analysis. *Gastrointest. Endosc.* 2017, *85*, 904–914. [CrossRef] [PubMed]
- 16. Vila, J.J.; Fernández-Urién, I.; Carrascosa, J. EUS and ERCP: A rationale categorization of a productive partnership. *Endosc. Ultrasound* **2021**, *10*, 25–32. [CrossRef]
- 17. Aagaard, L.; Kristensen, K. Off-label and unlicensed prescribing in Europe: Implications for patients' informed consent and liability. *Int. J. Clin. Pharm.* **2018**, *40*, 509–512. [CrossRef]
- 18. James, J.T.; Eakins, D.J.; Scully, R.R. Informed consent, shared-decision making and a reasonable patient's wishes based on a cross-sectional, national survey in the USA using a hypothetical scenario. *BMJ Open* **2019**, *9*, e028957. [CrossRef]
- Kinnersley, P.; Phillips, K.; Savage, K.; Kelly, M.J.; Farrell, E.; Morgan, B.; Whistance, R.; Lewis, V.; Mann, M.K.; Stephens, B.L.; et al. Interventions to promote informed consent for patients undergoing surgical and other invasive healthcare procedures. *Cochrane Database Syst. Rev.* 2013, 7, CD009445. [CrossRef]
- 20. Hanson, M.; Pitt, D. Informed consent for surgery: Risk discussion and documentation. Can. J. Surg. 2017, 60, 69–70. [CrossRef]
- 21. Parzeller, M.; Wenk, M.; Zedler, B.; Rothschild, M. Aufklärung und Einwilligung bei ärztlichen Eingriffen. Dtsch Arztebl Int. 2007, 104, 576.
- 22. Binda, C.; Spadaccini, M.; Cugia, L.; Anderloni, A. EUS and ERCP partnership. Endosc. Ultrasound 2021. ahead of print.
- Dumonceau, J.M.; Tringali, A.; Papanikolaou, I.S.; Blero, D.; Mangiavillano, B.; Schmidt, A.; Vanbiervliet, G.; Costamagna, G.; Devière, J.; García-Cano, J.; et al. Endoscopic biliary stenting: Indications, choice of stents, and results: European Society of Gastrointestinal Endoscopy (ESGE) Clinical Guideline—Updated October 2017. *Endoscopy* 2018, 50, 910–930. [CrossRef] [PubMed]
- Van der Merwe, S.W.; van Wanrooij, R.L.J.; Bronswijk, M.; Everett, S.; Lakhtakia, S.; Rimbas, M.; Hucl, T.; Kunda, R.; Badaoui, A.; Law, R.; et al. Therapeutic endoscopic ultrasound: European Society of Gastrointestinal Endoscopy (ESGE) Guideline. *Endoscopy* 2022, 54, 185–205. [CrossRef] [PubMed]
- Vila, J.J.; Kutz, M.; Goñi, S.; Ostiz, M.; Amorena, E.; Prieto, C.; Rodriguez, C.; Fernandez-Urien, I.; Jimenez, F.J. Endoscopic and anesthetic feasibility of EUS and ERCP combined in a single session versus two different sessions. *World J. Gastrointest. Endosc.* 2011, 3, 57. [CrossRef]
- Gornals, J.B.; Moreno, R.; Castellote, J.; Loras, C.; Barranco, R.; Catala, I.; Xiol, X.; Fabregat, J.; Corbella, X. Single session endosonography and endoscopic retrograde cholangiopancreatography for biliopancreatic diseases is feasible, effective and cost beneficial. *Dig. Liver Dis.* 2013, 45, 578–583. [CrossRef]
- Chu, Y.L.; Wang, X.F.; Gao, X.Z.; Qiao, X.-L.; Liu, F.; Yu, S.-Y.; Zhang, J. Endoscopic ultrasonography in tandem with endoscopic retrograde cholangiopancreatography in the management of suspected distal obstructive jaundice. *Eur. J. Gastroenterol. Hepatol.* 2013, 25, 455. [CrossRef]
- Kawakubo, K.; Kawakami, H.; Kuwatani, M.; Haba, S.; Kudo, T.; Abe, Y.; Kawahata, S.; Onodera, M.; Ehira, N.; Yamato, H.; et al. Safety and utility of single session endoscopic ultrasonography and endoscopic retrograde cholangiopancreatography for the evaluation of pancreatobiliary diseases. *Gut Liver* 2014, *8*, 329–332. [CrossRef]
- Custer, R.L.; Scarcella, J.A.; Stewart, B.R. The Modified Delphi Technique—A Rotational Modification. J. Career Tech. Educ. 1999, 15. Available online: https://eric.ed.gov/?id=EJ590767 (accessed on 13 February 2022). [CrossRef]
- Fung, B.M.; Pitea, T.C.; Tabibian, J.H. Difficult Biliary Cannulation in Endoscopic Retrograde Cholangiopancreatography: An Overview of Advanced Techniques. *Eur. Med. J. Hepatol.* 2021, 1, 73–82. [CrossRef]
- Mallery, S.; Matlock, J.; Freeman, M.L. EUS-guided rendezvous drainage of obstructed biliary and pancreatic ducts: Report of 6 cases. *Gastrointest. Endosc.* 2004, 59, 100–107. [CrossRef]
- Matsubara, S.; Nakagawa, K.; Suda, K.; Otsuka, T.; Isayama, H.; Nakai, Y.; Oka, M.; Nagoshi, S. A Proposed Algorithm for Endoscopic Ultrasound-Guided Rendezvous Technique in Failed Biliary Cannulation. J. Clin. Med. 2020, 9, 3879. [CrossRef] [PubMed]
- Artifon, E.L.A.; Visconti, T.A.C.; Brunaldi, V.O. Choledochoduodenostomy: Outcomes and limitations. *Endosc. Ultrasound* 2019, 8, S72–S78. [CrossRef] [PubMed]

- 34. Khashab, M.A.; Messallam, A.A.; Penas, I.; Nakai, Y.; Modayil, R.J.; De la Serna, C.; Hara, K.; El Zein, M.; Stavropoulos, S.N.; Perez-Miranda, M.; et al. International multicenter comparative trial of transluminal EUS-guided biliary drainage via hepatogastrostomy vs. choledochoduodenostomy approaches. *Endosc. Int. Open* **2016**, *4*, E175–E181. [CrossRef]
- 35. Mussetto, A.; Fugazza, A.; Fuccio, L.; Triossi, O.; Repici, A.; Anderloni, A. Current uses and outcomes of lumen-apposing metal stents. *Ann. Gastroenterol.* **2018**, *31*, 535–540. [CrossRef]
- Binmoeller, K.F.; Shah, J. A novel lumen-apposing stent for transluminal drainage of nonadherent extraintestinal fluid collections. Endoscopy 2011, 43, 337–342. [CrossRef]
- Jacques, J.; Privat, J.; Pinard, F.; Fumex, F.; Valats, J.C.; Chaoui, A.; Cholet, F.; Godard, B.; Grandval, P.; Legros, R.; et al. Endoscopic ultrasound-guided choledochoduodenostomy with electrocautery-enhanced lumen-apposing stents: A retrospective analysis. *Endoscopy* 2019, 51, 540–547. [CrossRef] [PubMed]
- Sobani, Z.A.; Ling, C.; Rustagi, T. Endoscopic Ultrasound-Guided Gallbladder Drainage. Dig. Dis. Sci. 2021, 66, 2154–2161. [CrossRef]
- Dollhopf, M.; Larghi, A.; Will, U.; Rimbaş, M.; Anderloni, A.; Sanchez-Yague, A.; Teoh, A.Y.B.; Kunda, R. EUS-guided gallbladder drainage in patients with acute cholecystitis and high surgical risk using an electrocautery-enhanced lumen-apposing metal stent device. *Gastrointest. Endosc.* 2017, *86*, 636–643. [CrossRef]
- Lisotti, A.; Napoleon, B.; Fabbri, C.; Anderloni, A.; Linguerri, R.; Bacchilega, I.; Fusaroli, P. Treatment of acute cholecystitis in high-risk surgical patients. Systematic review of the literature according to the levels of evidence. *Minerva Gastroenterol.* 2021. [CrossRef]
- 41. Auriemma, F.; Fugazza, A.; Colombo, M.; Spadaccini, M.; Repici, A.; Anderloni, A. Safety issues in endoscopy ultrasound-guided interventions using lumen apposing metal stents: A review of the literature. *Minerva Gastroenterol.* **2021**. [CrossRef] [PubMed]
- Cotton, P.B.; Eisen, G.M.; Aabakken, L.; Baron, T.H.; Hutter, M.M.; Jacobson, B.C.; Mergener, K.; Nemcek, A., Jr.; Petersen, B.T.; Petrini, J.L.; et al. A lexicon for endoscopic adverse events: Report of an ASGE workshop. *Gastrointest. Endosc.* 2010, 71, 446–454. [CrossRef] [PubMed]
- Wang, K.; Zhu, J.; Xing, L.; Wang, Y.; Jin, Z.; Li, Z. Assessment of efficacy and safety of EUS-guided biliary drainage: A systematic review. *Gastrointest. Endosc.* 2016, 83, 1218–1227. [CrossRef] [PubMed]
- Khashab, M.; Jovani, M.; Ichkhanian, Y.; Vosoughi, K. EUS-guided biliary drainage for postsurgical anatomy. *Endosc. Ultrasound* 2019, 8 (Suppl. S1), S57–S66. [CrossRef]
- 45. Bang, J.Y.; Navaneethan, U.; Hasan, M.; Hawes, R.; Varadarajulu, S. Stent placement by EUS or ERCP for primary biliary decompression in pancreatic cancer: A randomized trial (with videos). *Gastrointest. Endosc.* **2018**, *88*, 9–17. [CrossRef]
- Isayama, H.; Nakai, Y.; Kawakami, H.; Ishiwatari, H.; Kitano, M.; Ito, Y.; Yasuda, I.; Kato, H.; Matsubara, S.; Irisawa, A.; et al. Prospective multicenter study of primary EUS guided choledochoduodenostomy using a covered metal stent. *Endosc. Ultrasound* 2019, *8*, 111. [CrossRef]
- 47. Kawakubo, K.; Kawakami, H.; Kuwatani, M.; Kubota, Y.; Kawahata, S.; Kubo, K.; Sakamoto, N. Endoscopic ultrasound guided choledochoduodenostomy vs. transpapillary stenting for distal biliary obstruction. *Endoscopy* **2016**, *48*, 164–169. [CrossRef]
- Park, J.K.; Woo, Y.S.; Noh, D.H.; Yang, J.-I.; Bae, S.Y.; Yun, H.S.; Lee, J.K.; Lee, K.T.; Lee, K.H. Efficacy of EUS guided and ERCP guided biliary drainage for malignant biliary obstruction: Prospective randomized controlled study. *Gastrointest. Endosc.* 2018, 88, 277–282. [CrossRef]
- Paik, W.H.; Lee, T.H.; Park, D.H.; Choi, J.H.; Kim, S.O.; Jang, S.; Uk, K.D.; Hyun, S.J.; Jun, S.T.; Kim, M.H. EUS guided biliary drainage versus ERCP for the primary palliation of malignant biliary obstruction: A multicenter randomized clinical trial. *Am. J. Gastroenterol.* 2018, 113, 987–997. [CrossRef]