

Article

β4 and β6 Integrin Expression Is Associated with the Subclassification and Clinicopathological Features of Intrahepatic Cholangiocarcinoma

Yurie Soejima ^{1,2}, Miho Takeuchi ¹, Takumi Akashi ³, Motoji Sawabe ¹ and Toshio Fukusato ^{2,*}

- ¹ Department of Molecular Pathology, Graduate School of Health Care Sciences, Tokyo Medical and Dental University, Tokyo 113-8510, Japan; soejima.mp@tmd.ac.jp (Y.S.); apmi56230@gmail.com (M.T.); m.sawabe.mp@tmd.ac.jp (M.S.)
- ² General Medical Education and Research Center, Teikyo University, Tokyo 173-8605, Japan
- ³ Department of Diagnostic Pathology, Graduate School of Medical and Dental Sciences, Tokyo Medical and Dental University, Tokyo 113-8510, Japan; akashi.path@tmd.ac.jp
- * Correspondence: fukusato@med.teikyo-u.ac.jp; Tel.: +81-3-3964-1211

Received: 1 March 2018; Accepted: 24 March 2018; Published: 27 March 2018



Abstract: Intrahepatic cholangiocarcinoma (ICC) is a heterogeneous group of cancers of the intrahepatic biliary tract. However, few studies have evaluated integrin expression according to an ICC subgroup. We immunohistochemically investigated $\alpha 6\beta 4$ ($\beta 4$) and $\alpha \nu \beta 6$ ($\beta 6$) integrin expressions in 48 ICCs, and evaluated their relationship with clinical and pathological parameters and ligand expression, as well as transforming growth factor (TGF)- $\beta 1$. $\beta 4$ and $\beta 6$ expressions were detected in 46 (96%) and 35 (73%) ICC cases, respectively. We classified ICC into negative, low ($\beta 4$, 29 cases; $\beta 6$, 36 cases), or high ($\beta 4$, 19 cases; $\beta 6$, 12 cases) integrin expression groups. $\beta 4$ and $\beta 6$ integrin levels were higher in the non-peripheral central localization type ICC than in the peripheral localization type; they were also higher in the periductal-infiltrating or intraductal-growth types than in the mass-forming type ICC; lastly, they were higher in the well-differentiated type than in the poorly-differentiated type ICC. High expression was related to bile duct invasion. In addition, $\beta 4$ and $\beta 6$ expressions were associated with mucin production and the expression of cytoplasmic epithelial membrane antigen, laminin-5, and tenascin-C. TGF- $\beta 1$ was correlated with $\beta 6$ expression and poor overall survival. These results suggest that integrin expression is associated with subclassification and clinicopathological features of ICC through the coincident expression of their ligands and TGF- $\beta 1$.

Keywords: intrahepatic cholangiocarcinoma; integrin; classifications; tenascin; laminin; TGF-B1

1. Introduction

Intrahepatic cholangiocarcinoma (ICC) is the second most common cancer arising in the liver; it comprises 15% of primary liver cancers. Surgical resection is the only potentially curative treatment in patients with ICC, but its resectability remains low (15% at the time of diagnosis), and the outcome of patients after resection has hardly improved, with a median survival time of fewer than three years [1,2]. ICC is defined as cholangiocarcinoma that is located proximally in either the first-order or higher peripheral branches of the right and left hepatic bile duct, which is distinguished from perihilar and distal extrahepatic cholangiocarcinoma [3]. The incidence of ICC has increased in the past three decades, while the incidence of perihilar and distal extrahepatic cholangiocarcinoma has remained stable [2,4].

ICC is a heterogeneous group of cancers of the intrahepatic biliary tract. Several ICC subclassifications have been proposed based on localization, disease extent, gross morphology, histology, biology, and cellular origin, as well as molecular classification [5]. According to anatomical



localization, the large duct type of ICC is located in the first to third-order branches of the right and left hepatic bile ducts, which contain the peribiliary glands, while the peripheral small duct type involves the septal and interlobular bile ducts without the peribiliary glands [6]. Macroscopically, ICC is classified into mass-forming (MF), periductal-infiltrating (PI), intraductal-growth (IG), and mixed MF and PI (MF+PI) types [7,8]. Komuta et al. classified ICCs into muc-ICCs with mucin-production, and mixed ICCs with focal hepatocytic differentiation and ductular features, according to their similarity to the various cholangiocyte phenotypes of different site origins in the biliary tree [9]. Liau et al. divided ICCs into the bile duct and cholangiolar subtypes based on cholangiocytic differentiation and coincident mutational analysis [10]. Hayashi et al. classified ICCs into Type 1 or Type 2 based on mucin productivity and immunophenotypes, and showed their relationships to genetic changes and clinicopathological significance [11]. However, these subclassifications require refinement to provide useful information for the diagnosis and treatment of ICC.

Integrins are cell surface receptors that connect the cytoskeleton to the extracellular matrix (ECM) and regulate cell adhesion and movement. Integrins comprise a family of transmembrane glycoproteins composed of α and β subunits, forming 24 $\alpha\beta$ heterodimeric members that are widely distributed and interact with many ligands, including tenascin and laminin. Integrins are known to be important at every stage of cancer, including tumor cell migration, invasion, proliferation, and survival; they also contribute to tumor progression and metastasis [12].

The α 6 β 4 (β 4) integrin is a biliary-type integrin that is expressed on normal and proliferating biliary epithelia and cholangiocarcinomas, but not on hepatocytes and hepatocellular carcinoma (HCC) [13]. β 4 integrin, which is a receptor for laminin, may also play key roles in tumor cell invasion and tumor development. The high expression of α 6 β 4 integrin has recently been associated with bile duct invasion and lymph node metastasis, as well as overall survival (OS) in patients with ICC [14], but the relationship between β 4 expression and ICC subclassification has not yet been fully described.

The $\alpha v \beta 6$ ($\beta 6$) integrin is a receptor for the extracellular matrix proteins, including fibronectin, vitronectin, and tenascin. It is expressed exclusively on epithelial cells, and typically only during tissue remodeling, which occurs in inflammation and cancer. However, $\beta 6$ is not expressed in normal adult epithelia [15]. $\beta 6$ is reportedly up-regulated in cholangiocarcinoma, and is a highly specific immunohistochemical marker for cholangiocarcinoma [16]. In addition, $\beta 6$ integrin serves as an immunohistochemical marker for lymph node metastasis and promotes the invasion in cholangiocarcinoma [17]; however, the $\beta 6$ integrin expression status in subgroups of ICC remains unknown.

In our previous study, we evaluated the expressions of the $\alpha\nu\beta6$, $\alpha6\beta4$, and $\alpha3\beta1$ integrins and their ligands, fibronectin and laminin, in cholangiolocellular carcinoma (CLC), cholangiocarcinoma, and HCC. Our results revealed the significant down-regulation of the $\alpha\nu\beta6$, $\alpha6\beta4$, and $\alpha3\beta1$ integrins in CLC in contrast to their high expressions in cholangiocarcinoma, as well as the distinct immunolocalization of fibronectin and laminin in CLC [18]. These results suggest that integrin expression may be of diagnostic value and a useful tool for defining the clinical and pathological entities of CLC and cholangiocarcinoma.

However, few studies have reported the expression of these integrins and ligands in ICC subgroups. The present study immunohistochemically investigated the expressions of β 4 and β 6 integrins and their ligands, laminin-5 and tenascin-C, in 48 ICCs, and evaluated their relationships with clinical and pathological parameters. Furthermore, we investigated the transforming growth factor (TGF)- β 1, which is known to be activated by the β 6 integrin and induce cancer-associated myofibroblasts that are positive for α -smooth muscle actin (SMA) [19,20]. The results suggested that integrin expression is associated with the subclassification and clinicopathological features of ICC through their ligands, laminin-5 and tenascin-C, and TGF- β 1.

2. Results

2.1. Relationships between β 4 and β 6 Integrin Expressions and Clinicopathological Features in Patients with Intrahepatic Cholangiocarcinoma (ICC)

Positive immunohistochemical staining for β 4 and β 6 integrins were observed in 46 (96%) and 35 (73%) of 48 ICCs, respectively. The localization of β 4 and β 6 expressions were classified as cell membrane, basal lamina, or cytoplasmic patterns (Figure 1A–C) [18]. In some cases, mixed expression patterns were observed simultaneously. β 4 and β 6 expression levels were classified into negative to low (29 and 36 cases; 60.4% and 75%, respectively) and high (19 and 12 cases; 39.6% and 25%, respectively) groups.

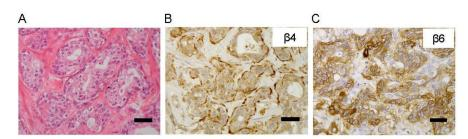

Figure 1. Expressions of β 4 and β 6 integrin in intrahepatic cholangiocarcinoma. Hematoxylin and eosin staining (**A**). The expressions of the β 4 and β 6 integrins are shown in the basal lamina (**B**), cell membranes, and cytoplasm (**C**). Scale bar, 50 µm. Original magnification, ×200.

The correlations between β 4 and β 6 integrin expressions and the localization, macroscopic type, growth type, bile duct invasion, and differentiation of ICC were statistically significant (Table 1). β 4 and β 6 integrin expression levels were higher in the non-peripheral central localization type ICC than in the peripheral localization type (p = 0.033 and 0.0092, respectively) (Figure 2A); higher in the periductal-infiltrating or intraductal-growth types than in the mass-forming type (p = 0.0022 and 0.028, respectively) (Figure 2B); higher in the infiltrative-growth type than in the expansive-growth types (p = 0.015 and 0.065, respectively), and lower in the poorly-differentiated type than in the well-differentiated types (p = 0.023 and 0.0068, respectively). High expression was related to bile duct invasion (p = 0.0053 and 0.0026, respectively). β 4 and β 6 integrin expressions were both high in 10 cases; β 4 only was high in nine cases, β 6 only was high in two cases, and there was a negative to low expression of both in 27 cases. β 4 or β 6 integrin expressions were not significantly correlated with overall survival (p = 0.42 and 0.47, respectively, Supplemental Figure S1).

Table 1. Correlation between $\beta 4$ and $\beta 6$ expressions and clinicopathological characteristics in intrahepatic cholangiocarcinoma.

		Number of Cases $(n = 48)$	β4 integrin Expression			β6 integrin Expression		
			Negative-Low (n = 29)	High (<i>n</i> = 19)	<i>p</i> -Value	Negative-Low (n = 36)	High (<i>n</i> = 12)	<i>p</i> -Value
Gender	Male	36	23	13	0.39	26	10	0.36
	Female	12	6	6		10	2	
Age (mean) (years)			71.5 (51–84)	69.1 (39–84)	0.42	70.4 (39–84)	71.1 (51–82)	0.83
Tumor size (mean) (mm)			60.2 (20–220)	56.7 (18–140)	0.78	61.9 (18–220)	49.4 (23–100)	0.20
Localization	Peripheral	38	26	12	0.033 *	32	6	0.0092 **
	Non-peripheral	10	3	7		4	6	
Macroscopic type	MF	42	29	13	0.0022 ***	34	8	0.028 *
	MF+PI, IG+PI, PI	6	0	6		2	4	
Histological differentiation	Well	6	3	3	0.023 *	2	4	0.0068 **
	Moderate	29	14	15		21	8	
	Poor	13	12	1		13	0	

		Number of Cases (<i>n</i> = 48)	β4 integrin Expression			β6 integrin Expression		
			Negative-Low (n = 29)	High (<i>n</i> = 19)	p-Value	Negative-Low $(n = 36)$	High (<i>n</i> = 12)	p-Value
Growth type	Expansive	23	18	5	0.015 *	20	3	0.065
	Infiltrative	25	11	14		16	9	
HBV	+	6	5	1	0.22	6	0	0.15
	-	42	24	18		30	12	
	+	8	6	2	0.31	6	2	0.68
HCV	_	40	23	17		30	10	
	+	7	4	3	0.58	7	0	0.11
Cirrhosis	_	41	25	16		29	12	
Serosa invasion	+	24	12	12	0.14	16	8	0.18
	-	24	17	7		20	4	
Portal vein invasion	+	39	23	16	0.49	27	12	0.056
	_	9	6	3		9	0	
Hepatic vein invasion	+	21	10	11	0.11	14	7	0.24
	_	27	19	8		22	5	
Hepatic artery invasion	+	4	2	2	0.52	3	1	0.74
	_	44	27	17		33	11	
	+	26	11	15	0.0053 **	15	11	0.0026 **
Bile duct invasion	_	22	18	4		21	1	
Intrahepatic	+	21	10	11	0.11	13	8	0.065
metastasis	-	27	19	8		23	4	
Lymph node	+	14	6	8	0.11	9	5	0.93
metastasis	-	34	23	11		27	7	
Alcian blue stain	$\leq 10\%$	12	11	1	0.011 *	12	0	0.018 *
	>10%	36	18	18		24	12	
77.61	Luminal pattern	11	10	1	0.018 *	10	1	0.16
EMA	Cytoplasmic pattern	37	19	18		26	11	
Laminin-5	≤25%	22	21	1	<0.001 ***	n.d.	n.d.	
	>25%	26	8	18		n.d.	n.d.	
	≤25%	30	n.d.	n.d.		26	4	0.016 *
Tenascin-C	>25%	18	n.d.	n.d.		10	8	

Table 1. Cont.

MF: mass-forming type, PI: periductal-infiltrating type, IG: intraductal-growth type, HBV: hepatitis B virus, HCV: hepatitis C virus, EMA: epithelial membrane antigen, n.d.: no data; +: positive; -: negative; * p < 0.05; ** p < 0.01; *** p < 0.005.

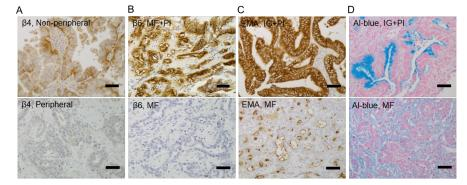

Figure 2. The expressions of $\beta4$ and $\beta6$ integrin in association with the localization and macroscopic types of intrahepatic cholangiocarcinoma. $\beta4$ and $\beta6$ integrin expression levels are higher in the non-peripheral central localization type than in the peripheral localization type intrahepatic cholangiocarcinoma (ICC) (**A**), and higher in the intraductal-growth and periductal-infiltrating types (IG+PI) than in the mass-forming type (MF) intrahepatic cholangiocarcinoma (**B**). A cytoplasmic epithelial membrane antigen (EMA)-positive pattern and Alcian blue (Al-blue)-positive intracytoplasmic dense mucus staining were observed in the high-integrin expression groups, including IG+PI, while a luminal EMA positive pattern and faint Alcian blue-positive mucus staining were evident in the low-integrin expression groups, including the MF group (**C**,**D**). Scale bar, 50 μ m. Original magnification, $\times 200$.

Classification of the β 6 expression levels as negative or positive revealed a significantly high incidence of lymph node metastasis in the positive expression group (p = 0.045) (Supplemental Table S1).

2.2. Correlations between \u00b34 and \u00b36 Integrin Expressions and EMA-Positive Patterns or Mucus Production in ICC

The expression patterns of epithelial membrane antigen (EMA) in normal bile ducts are closely related to duct size. Smaller bile ducts show a luminal membranous pattern, while larger ducts show a cytoplasmic pattern [21]. In the ICC cases, 37 (77%) and 11 (23%) of the cases showed predominantly cytoplasmic and luminal patterns, respectively. The expressions of β 4 and β 6 were stronger in the ICCs with cytoplasmic EMA-positive patterns than in those with luminal EMA-positive patterns (*p* = 0.018 and 0.16, respectively) (Table 1, Figure 2C). Alcian blue-positive mucus staining was more frequently detected in the cases with high β 4 or β 6 integrin expression than in the cases with low expression (*p* = 0.011 and 0.018, respectively) (Table 1, Figure 2D).

2.3. Relationships between *β*4 and *β*6 Integrin Expressions and Laminin-5 or Tenascin-C Expressions in ICC

The expressions of laminin-5, a ligand for β 4, and tenascin-C, a ligand for β 6, were observed in both the cytoplasm of tumor cells and the stroma within tumor tissues, but were predominantly observed within tumor cells. Laminin-5 and tenascin-C expressions were considered positive when more than 25% of the tumor cells or areas showed positive staining regardless of the intensity. Twenty-six and 18 cases were positive for laminin-5 and tenascin-C expressions, respectively. Therefore, β 4 expression was significantly associated with laminin-5 expression within tumors (p < 0.001) (Table 1 and Figure 3B), but not in the invasive front portions of tumors, while $\beta 6$ expression was significantly associated with tenascin-C expression in the tumor cells, or both tumor cells and the stroma (p = 0.016) (Table 1 and Figure 3A), but not in the stroma within tumor tissues alone. Furthermore, immunofluorescence staining was performed to confirm the relationship between the expressions of β 4 and laminin-5, and β 6 and tenascin-C, respectively. β 6 was shown in the basal lamina, cell membrane, and cytoplasm, while tenascin-C was shown in the cytoplasm of the tumor cells. The expressions of $\beta 6$ and tenascin-C were shown with similar localization within ICC (Figure 3C). β 4 was shown in the basal lamina, cell membrane, and cytoplasm of the tumor cells, while laminin-5 was shown in the cytoplasm. In the merged images, the expressions of β 4 and laminin-5 were observed at almost the same sites in ICC, but the coincident expression and different intracellular localizations of the two molecules was also apparent (Figure 3D).

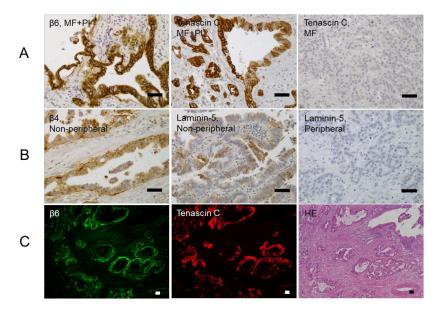

Figure 3. Cont.

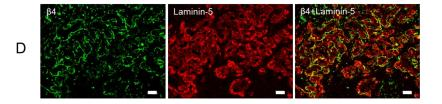

Figure 3. The relationship between $\beta4$ or $\beta6$ expression and laminin-5 or tenascin-C expression. Based on immunohistochemistry, the expression levels of $\beta6$ and tenascin-C are higher in intraductal-growth (IG) or periductal-infiltrating (PI) type intrahepatic cholangiocarcinomas than in the mass-forming (MF) type (**A**). $\beta4$ and laminin-5 expression levels are higher in non-peripheral central localization type than in the peripheral localization type (**B**). Based on immunofluorescence staining, $\beta6$ is located in the basal lamina, cell membrane, and cytoplasm (**C**, green). The intense expression of tenascin-C is shown in the cytoplasm of the tumor cells (**C**, red). The similar localization of $\beta6$ and tenascin-C is shown in intrahepatic cholangiocarcinoma. The tumor cells are confirmed by hematoxylin and eosin staining (**C**). Based on double immunofluorescence staining, the expression of $\beta4$ is located in the basal lamina, cell membrane, and cytoplasm (**D**, green). The dense expression of $\beta4$ is located in the basal lamina, cell membrane, and cytoplasm (**D**, green). The dense expression of laminin-5 is shown in the cytoplasm of the tumor cells (**D**, red). In the merged images, there is coincident expression, but a different intracellular localization of $\beta4$ and laminin-5 are observed in intrahepatic cholangiocarcinoma (**D**, yellow). Scale bar, 50 µm.

2.4. Relationships between Laminin-5 and Tenascin-C Expressions and Clinicopathological Features in Patients with ICC

Laminin-5 expression was significantly correlated with the macroscopic type, the growth type, hepatic vein invasion, and lymph node metastasis in ICC (Table 2). Laminin-5 expression levels were higher in the periductal-infiltrating or intraductal-growth types than in the mass-forming types (p = 0.019), and were also higher in the infiltrative-growth types than in the expansive-growth types (p = 0.045). High expression was related to hepatic vein invasion (p = 0.034) and lymph node metastasis (p = 0.029). Tenascin-C expression levels were significantly higher in the infiltrative-growth types than in the expansive growth types than in the expansive growth types than in the expansive growth types (p = 0.031) (Table 2).

		N 1 (6	Laminin-5 Expression			Tenascin-C Expression		
		Number of Cases (<i>n</i> = 48)	$\leq 25\%$ (<i>n</i> = 22)	>25% (<i>n</i> = 26)	<i>p</i> -Value	$\leq 25\%$ (<i>n</i> = 30)	>25% (<i>n</i> = 18)	<i>p</i> -Value
Gender	Male	36	17	19	0.74	21	15	0.25
	Female	12	5	7		9	3	
Age (mean) (years)			72.5 (59–84)	68.9 (39–84)	0.21	72.5 (53–84)	67.3 (39–83)	0.084
Tumor size (mean) (mm)			64.6 (20–220)	53.9 (18–140)	0.37	56.9 (20–150)	61.9 (18–220)	0.68
Localization	Peripheral	38	18	20	0.48	25	13	0.29
Localization	Non-peripheral	10	4	6		5	5	
N	MF	42	22	20	0.019 *	27	15	0.40
Macroscopic type	MF+PI, IG+PI, PI	6	0	6		3	3	
	Well	6	3	3	0.74	3	3	0.15
Histological differentiation	Moderate	29	12	17		16	13	
differentiation	Poor	13	7	6		11	2	
Consult to a	Expansive	23	14	9	0.045 *	18	5	0.031 *
Growth type	Infiltrative	25	8	17		12	13	
с · ·	+	24	10	14	0.56	14	10	0.55
Serosa invasion	-	24	12	12		16	8	
	+	39	18	21	0.61	24	15	0.55
Portal vein invasion	_	9	4	5		6	3	

Table 2. Correlation between laminin-5 and tenascin-C expressions and clinicopathological characteristics in intrahepatic cholangiocarcinoma.

			Laminin-5 Expression			Tenascin-C Expression		
		Number of Cases $(n = 48)$	$\leq 25\%$ (<i>n</i> = 22)	>25% (<i>n</i> = 26)	<i>p</i> -Value	$\leq 25\%$ (<i>n</i> = 30)	>25% (<i>n</i> = 18)	<i>p</i> -Value
Hepatic vein	+	21	6	15	0.034 *	12	9	0.50
invasion	-	27	16	11		18	9	
Hepatic artery	+	4	2	2	0.63	2	2	0.48
invasion	-	44	20	24		28	16	
	+	26	10	16	0.27	14	12	0.18
Bile duct invasion	-	22	12	10		16	6	
Intrahepatic	+	21	7	14	0.59	11	10	0.20
metastasis	-	27	15	22		19	8	
Lymph node	+	14	3	11	0.029 *	7	7	0.21
metastasis	-	34	19	15		23	11	

Table 2. Cont.

MF: mass-forming type, PI: periductal-infiltrating type, IG: intraductal-growth type; +: positive; -: negative; * p < 0.05.

The expression level of laminin-5 was significantly correlated with OS (p = 0.015), while tenascin-C expression was not correlated (p = 0.090) (Figure 4).

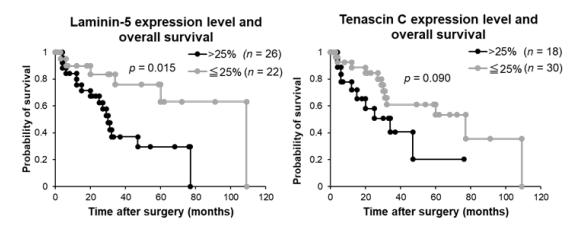

Figure 4. Laminin-5 and tenascin-C expression levels and overall survival analysis of patients with intrahepatic cholangiocarcinoma.

2.5. Relationships between β6 Integrin Expression and TGF-β1 and α-SMA Expressions in ICC

TGF- β 1 expression was observed in the cytoplasm of tumor cells and normal septal bile duct epithelium, while strong expression of α -SMA was observed in the stroma of ICC (Figure 5). TGF- β 1 and α -SMA expressions were considered definitely positive when more than 25% of the tumor cells or stroma of the ICC showed positive staining. Twenty-two and 41 cases were positive for TGF- β 1 and α -SMA expressions, respectively. β 6 integrin expression was significantly correlated with TGF- β 1 expression (r = 0.36, p = 0.013), but was not correlated with SMA (r = -0.040, p = 0.94). Moreover, TGF- β 1 expression was associated with portal vein invasion (p = 0.022), intrahepatic metastasis (p = 0.049), and OS rate (p = 0.0062), but was not associated with lymph node metastasis (p = 0.31) in patients with ICC (Supplemental Table S2, Figure 5).

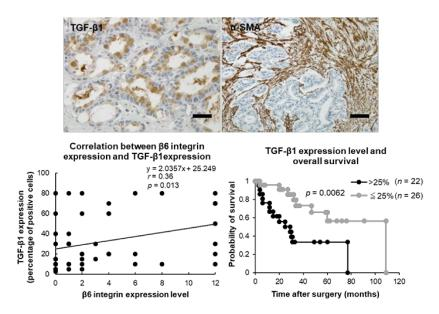

Figure 5. Expressions of transforming growth factor (TGF)- β 1 and α -smooth muscle actin (SMA) in intrahepatic cholangiocarcinoma. TGF- β 1 is shown in the cytoplasm of tumor cells, while α -SMA is shown in the stroma of intrahepatic cholangiocarcinoma. TGF- β 1 expression is correlated with β 6 integrin expression levels and overall survival rate. Scale bar, 50 µm.

3. Discussion

In the present study, $\beta 4$ and $\beta 6$ integrin expression levels were higher in the non-peripheral central localization type ICC than in the peripheral localization type ICC. The levels were also higher in the periductal-infiltrating or intraductal-growth types than in the mass-forming types of ICC; and in the infiltrative-growth than in the expansive-growth type ICC. In addition, high expressions of β 4 and $\beta 6$ were associated with mucin production and the expression of cytoplasmic EMA. These results suggest that the subgroup of ICC with high integrin expression may partly resemble the large bile duct type defined by Aishima et al. [22], the bile duct type defined by Liau et al. [10], and the muc-ICC defined by Komuta et al. [9], as indicated by the non-peripheral central localization around the intrahepatic large bile ducts, periductal infiltration, and mucin production, as well as the cytoplasmic expression of EMA. However, further histopathological, immunohistochemical, and molecular evaluations are needed for concise comparative evaluations among these subclassifications. In our previous study of normal liver tissues, luminal EMA expression was observed in cholangioles, bile ductules, and peripheral small bile ducts, while cytoplasmic EMA expression was observed in larger bile ducts [21]. In addition, frequent expressions of β4 and β6 integrins were detected in the biliary epithelium of septal and larger bile ducts, while faint or no positive staining for both integrins was observed in the bile ductular epithelium of normal liver tissues [18]. These results indicated a close relationship between EMA immunolocalization or integrin expression and cholangiocyte phenotypes at different sites of the biliary tree. The subgroup of ICC with low or negative β 4 and β 6 integrin expression in the present study was characterized by peripheral localization, mass-forming gross types, poor mucin production, and luminal expression of EMA, indicating partial resemblance to the peripheral small bile duct type defined by Aishima et al. [22], the cholangiolar type identified by Liau et al. [10], and the mixed-ICC type described by Komuta et al. [9]. These results suggest that integrin expression is associated with ICC subclassification, as defined by the cholangiocyte phenotypes at different sites of the biliary tree.

Using an integrated genomic analysis, Sia et al. recently identified inflammation and proliferation types among 119 cases of ICC [23]. The proliferation type was characterized by the activation of the rat sarcoma viral oncogene homolog (*RAS*), *MAPK*, and *c-MET*, in which mutations in *KRAS* and

BRAF resulted in a poor prognosis. However, the relationship between this molecular classification and previously described ICC subclassifications remains to be fully elucidated. In addition, genetic heterogeneity, including population level and intratumoral level, makes the identification of targeted genes and targeted therapy for ICC more complex [24,25]. Molecular or genetic analysis was not performed in the present study. In future studies, the relationship between integrin expression and molecular classification should be clarified.

The present study also showed that high β 4 and β 6 integrin expressions were related to the infiltrative growth and bile duct invasion of ICC. Additionally, β 6-positive ICC, including the low expression group, was significantly associated with lymph node metastasis, indicating the close relationship between integrin expression and clinicopathological features in ICC, although integrin β 4 and β 6 expression levels were not significantly correlated with OS in the present study. The number of cases examined seems insufficient for survival analysis because metastasis, invasive growth, and histological grade are known as prognostic factors of ICC. In a study of $\alpha 6\beta 1$ and $\alpha 6\beta 4$, Ding et al. reported that $\alpha 6$ overexpression was significantly correlated with larger tumors, multiple nodules, microvascular/bile duct invasion, and lymphatic metastasis, and an lower OS rate in ICC patients; they indicated that high $\alpha 6$ expression enhanced the activation of extracellular signal-regulated kinases (ERK1/2) and protein kinase B (AKT) signals, inducing ICC cell metastasis and invasion [14]. Li et al. reported that $\beta 6$ is up-regulated in cholangiocarcinoma, not only in ICC, and is also associated with tumor cell invasion and lymph node metastasis via a Rac1-dependent signal. Li et al. showed the diagnostic value of $\beta 6$ overexpression, but did not show survival data [17]. Furthermore, in our previous study, ITGB4 and ITGB6 mRNA levels in cholangiocarcinoma cell lines were high in HuCCT1; however, almost no expression of either molecule was observed in HuH28, which is known to grow slowly [18,26]. Partly supporting our present data, these previous reports also indicated that integrin expression is associated with the biological behaviors of cholangiocarcinoma, including ICC, but not with tumor differentiation grade. The molecular mechanisms of their associations require investigation in future studies. In tumors other than ICC, β 4 integrin is involved in the progression of breast, lung, colon, and prostate cancers [27-30]; $\beta 6$ is up-regulated in various cancers, modulates tumor cell invasion, and may promote cancer progression and metastasis [31–33].

Laminin-5, a ligand of $\beta4$, is an ECM protein belonging to the laminin family that is mainly expressed in the basement membrane and has been reported in HCC as well as other cancers. Its expression is significantly correlated with cancer metastasis and poor prognosis [34]. Tenascin, a glycoprotein ligand of $\beta6$, is found in the ECM of normally developing embryonic tissues, and is involved in fetal development and oncogenesis, as well as in malignant tumor cell invasion and metastasis [35]. Aishima et al. reported the expression of laminin gamma 2 chain and tenascin, and demonstrated their prognostic significance in ICC [36,37]. In the present study, in particular, laminin-5 expression was significantly correlated with clinicopathological features of ICC including OS. We investigated the coincident expressions of $\beta4$ and its ligand, laminin-5, and $\beta6$ and its ligand, tenascin-C, in ICC, and demonstrated a significant association between integrin and its ligand expression in subgroups of ICC, suggesting a close interaction between integrin and its ligand in the biological behaviors of ICC.

TGF- β 1 expression was correlated with β 6 integrin expression as reported thus far. TGF- β 1 is known to be activated by β 6, stimulate myofibroblast proliferation, and promote fibrosis in cancer [38]. However, the expression of α -SMA was not correlated with β 6 integrin expression in our present study. α -SMA positive stroma in ICCs was too abundant for a quantitative correlation analysis, because 85% of cases were definitely positive. An investigation of early fibrotic reactions may be required to evaluate the correlation between β 6 integrin expression and cancer-associated α -SMA-positive myofibroblasts.

Taken together, the results of the present study showed, for the first time, the different levels of β 4 and β 6 integrin expression in ICC subgroups, and suggested that integrin expression is associated with the subclassification and clinicopathological features of ICC through the coincident expression of laminin-5 and tenascin-C, as well as of TGF- β 1.

4. Materials and Methods

4.1. Patients and Tissue Samples

Tissue samples from 48 patients with ICC were obtained by surgical resection at Tokyo Medical and Dental University Hospital between 2007–2014. Tissue samples were fixed in a 10% formalin solution, and embedded in paraffin for histological diagnosis and immunohistochemistry analysis. The patients included 36 men and 12 women ranging from 39 to 84 years of age (mean, 70.5 years). Five patients were positive for the serum hepatitis B surface antigen (HBsAg), and seven were positive for the anti-hepatitis C virus (HCV) antibody; one was positive for both, and 35 were negative for both. The largest tumor diameters ranged from 18 mm to 220 mm (mean, 58.8 mm). CLCs and mixed cholangiohepatocellular carcinomas were excluded from the analysis. ICC was grossly classified into three groups: mass-forming (MF), periductal-infiltrating (PI), and intraductal-growth (IG), as well as mixed types (MF+PI and IG+PI). Based on surgical findings and macroscopic examination, the tumors were defined as peripheral localization types involving the septal and interlobular bile ducts, or as non-peripheral central localization types involving the first to third-order branches of the right and left hepatic bile ducts. The histological differentiation grades for ICC were assigned according to World Health Organization classifications [39]. The surrounding non-tumorous liver tissues showed normal liver in 30 patients, chronic hepatitis in 11 patients, and cirrhotic change in seven patients. The diagnosis of ICC was confirmed by immunohistochemical results that were positive for cytokeratin 7 and negative for hepatocyte marker (Hep Par-1), in addition to the histological findings.

Patient follow-up was completed on 31 March 2017. The median follow-up period was 32.2 months (range: 1–109 months). All of the patients that were followed at Tokyo Medical and Dental University Hospital were monitored postoperatively using chest-computed tomography (CT) and abdominal contrast-enhanced CT every 1 to 12 months, depending on the postoperative time. OS was defined as the period from surgery to death or the last observation point.

This study was approved by the ethics committee of Tokyo Medical and Dental University (No. M2000-2081; 8 May 2015).

4.2. Immunohistochemistry

Immunohistochemistry analysis was performed using monoclonal and polyclonal antibodies (Supplemental Table S3). Paraffin-embedded tissue sections that were 4 μ m in thickness were deparaffinized with xylene and rehydrated with graded ethanol. Antigen retrieval was performed, as indicated in Supplemental Table S3. Endogenous peroxidase was quenched with 3% H₂O₂ in distilled water for 5 min. The slides were incubated with primary antibodies for 30 min at room temperature, followed by incubation with the secondary antibody and detection using an EnVision FLEX (Agilent Technologies, Santa Clara, CA, USA) according to the manufacturer's protocol, and counterstained with hematoxylin.

4.3. Immunofluorescence Analysis

Immunofluorescence staining for $\beta 6$ integrin and tenascin-C was performed on formalin-fixed, paraffin-embedded tissue sections (4 µm thick) of selected cases with representative histopathological types and immunohistochemical results. Tissue sections were blocked using the streptavidin/biotin blocking kit (Vector laboratories, Burlingame, CA, USA) for 15 min at room temperature, respectively, and incubated with anti- $\beta 6$ antibody for 60 min at room temperature. The slides were washed with 0.1% Tween phosphate-buffered saline (PBS), and incubated with the biotinylated anti-mouse IgG (Vector). After being washed with 0.1% Tween PBS, the slides were incubated with the DyLight 488-labeled streptavidin (Vector) (green color), and diluted 1:100 in PBS for 5 min at room temperature. Furthermore, serial tissue sections of the same selected cases were stained for immunofluorescence analysis of tenascin-C, using an anti-tenascin antibody as the primary antibody, and DyLight 549-labeled streptavidin (Vector) for red immunofluorescence detection.

For double immunofluorescence of β 4 integrin and laminin-5, rabbit polyclonal anti- β 4 antibody was used as the primary antibody, and biotinylated anti-rabbit IgG (Vector) was used as the secondary antibody in the first layer of the staining with green DyLight 488-labeling, and mouse monoclonal anti-laminin-5 antibody was used as the primary antibody and biotinylated anti-mouse IgG (Vector) was used as the secondary antibody in the second layer with red DyLight 549-labeling; these were then applied on the same tissue sections. The fixation, antigen retrieval, blocking, and washing steps were conducted as described above. Immunofluorescence was visualized using the Keyence BZ-X710 microscope (Keyence, Osaka, Japan).

4.4. Evaluation of Immunohistochemical Staining

The intensity of $\beta4$ and $\beta6$ integrin expressions was semi-quantitatively scored as 0 (negative), 1 (weak), 2 (moderate), or 3 (strong). The percentages of cells or areas positive for $\beta4$ or $\beta6$ were semi-quantitatively scored into five categories: 0 (<1%), 1 (1–25%), 2 (26–50%), 3 (51–75%), or 4 (76–100%). The relationships between $\beta4$ or $\beta6$ integrin expressions and clinicopathological parameters were evaluated by using a final score, which was calculated by multiplying the scores of staining intensities by the scores for the percentages of positive cells. Based on the final score, the cases were grouped as negative (a score of 0), low (1–4), and high (5–12). Mucin production was assessed by using Alcian blue staining (pH 2.5), and defined as positive for >10% positivity within glandular lumens or cytoplasm. Epithelial membrane antigen (EMA) expression patterns were categorized as dominantly luminal or cytoplasmic in the positive areas. The percentages of positive cells and stromal areas for laminin-5, tenascin-C, TGF- $\beta1$, and α -SMA were scored into five categories: 0 (<1%), 1 (1–25%), 2 (26–50%), 3 (51–75%), and 4 (76–100%). Negative was defined as category 0, focally positive was defined as category 1, and definitely positive was defined as >25% (more than two in the category) of tumor cells or areas positive for cytoplasmic and stromal staining.

4.5. Statistical Analysis

The correlations among the clinicopathological findings; mucin production; EMA, laminin-5 and tenascin-C expressions; β 4 and β 6 integrin expression, and laminin-5, tenascin-C, and TGF- β 1 expression in ICC were assessed using Fisher's exact or χ^2 and Student's *t*-tests. Survival analysis based on the Kaplan–Meier method and log-rank tests were used to assess the survival data. The correlations between TGF- β 1 and α -SMA expressions and β 6 integrin expression in ICC were analyzed based on Spearman's rank correlation coefficient. Data are presented as means \pm standard deviations. *p* values < 0.05 were considered significant.

5. Conclusions

The present study showed, for the first time, the different levels of β 4 and β 6 integrin expression in ICC subgroups, and suggested that integrin expression is associated with the subclassification and clinicopathological features of ICC through the coincident expression of laminin-5 and tenascin-C, as well as of TGF- β 1.

Supplementary Materials: Supplementary materials can be found at www.mdpi.com/1422-0067/19/4/1004/s1.

Acknowledgments: This work was supported by JSPS KAKENHI Grant Number JP15K19175.

Author Contributions: Yurie Soejima conceived and designed the research study, analyzed the data, and wrote the manuscript; Miho Takeuchi performed the preparation and staining of the histological specimens; Motoji Sawabe confirmed the pathological data; Takumi Akashi contributed the collection of materials; and Toshio Fukusato wrote and edited the manuscript.

Conflicts of Interest: The authors declare no conflict of interest.

References

- Bridgewater, J.; Galle, P.R.; Khan, S.A.; Llovet, J.M.; Park, J.W.; Patel, T.; Pawlik, T.M.; Gores, G.J. Guidelines for the diagnosis and management of intrahepatic cholangiocarcinoma. *J. Hepatol.* 2014, 60, 1268–1289. [CrossRef] [PubMed]
- 2. Buettner, S.; van Vugt, J.L.; IJzermans, J.N.; Groot Koerkamp, B. Intrahepatic cholangiocarcinoma: Current perspectives. *Onco Targets Ther.* **2017**, *10*, 1131–1142. [CrossRef] [PubMed]
- 3. Esnaola, N.F.; Meyer, J.E.; Karachristos, A.; Maranki, J.L.; Camp, E.R.; Denlinger, C.S. Evaluation and management of intrahepatic and extrahepatic cholangiocarcinoma. *Cancer* **2016**, *122*, 1349–1369. [CrossRef] [PubMed]
- 4. Njei, B. Changing pattern of epidemiology in intrahepatic cholangiocarcinoma. *Hepatology* **2014**, *60*, 1107–1108. [CrossRef] [PubMed]
- 5. Wei, M.; Lu, L.; Lin, P.; Chen, Z.; Quan, Z.; Tang, Z. Multiple cellular origins and molecular evolution of intrahepatic cholangiocarcinoma. *Cancer Lett.* **2016**, *379*, 253–261. [CrossRef] [PubMed]
- 6. Nakanuma, Y.; Sato, Y.; Harada, K.; Sasaki, M.; Xu, J.; Ikeda, H. Pathological classification of intrahepatic cholangiocarcinoma based on a new concept. *World J. Hepatol.* **2010**, *2*, 419–427. [CrossRef] [PubMed]
- Sakamoto, Y.; Kokudo, N.; Matsuyama, Y.; Sakamoto, M.; Izumi, N.; Kadoya, M.; Kaneko, S.; Ku, Y.; Kudo, M.; Takayama, T.; et al. Liver Cancer Study Group of J. Proposal of a new staging system for intrahepatic cholangiocarcinoma: Analysis of surgical patients from a nationwide survey of the Liver Cancer Study Group of Japan. *Cancer* 2016, 122, 61–70. [CrossRef] [PubMed]
- 8. Vijgen, S.; Terris, B.; Rubbia-Brandt, L. Pathology of intrahepatic cholangiocarcinoma. *Hepatobiliary Surg. Nutr.* **2017**, *6*, 22–34. [CrossRef] [PubMed]
- 9. Komuta, M.; Govaere, O.; Vandecaveye, V.; Akiba, J.; Van Steenbergen, W.; Verslype, C.; Laleman, W.; Pirenne, J.; Aerts, R.; Yano, H.; et al. Histological diversity in cholangiocellular carcinoma reflects the different cholangiocyte phenotypes. *Hepatology* **2012**, *55*, 1876–1888. [CrossRef] [PubMed]
- Liau, J.Y.; Tsai, J.H.; Yuan, R.H.; Chang, C.N.; Lee, H.J.; Jeng, Y.M. Morphological subclassification of intrahepatic cholangiocarcinoma: Etiological, clinicopathological, and molecular features. *Mod. Pathol.* 2014, 27, 1163–1173. [CrossRef] [PubMed]
- Hayashi, A.; Misumi, K.; Shibahara, J.; Arita, J.; Sakamoto, Y.; Hasegawa, K.; Kokudo, N.; Fukayama, M. Distinct Clinicopathologic and Genetic Features of 2 Histologic Subtypes of Intrahepatic Cholangiocarcinoma. *Am. J. Surg. Pathol.* 2016, 40, 1021–1030. [CrossRef] [PubMed]
- 12. Pan, L.; Zhao, Y.; Yuan, Z.; Qin, G. Research advances on structure and biological functions of integrins. *Springerplus* **2016**, *5*, 1094. [CrossRef] [PubMed]
- 13. Volpes, R.; van den Oord, J.J.; Desmet, V.J. Integrins as differential cell lineage markers of primary liver tumors. *Am. J. Pathol.* **1993**, *142*, 1483–1492. [PubMed]
- 14. Ding, Y.B.; Deng, B.; Huang, Y.S.; Xiao, W.M.; Wu, J.; Zhang, Y.Q.; Wang, Y.Z.; Wu, D.C.; Lu, G.T.; Wu, K.Y. A high level of integrin α6 expression in human intrahepatic cholangiocarcinoma cells is associated with a migratory and invasive phenotype. *Dig. Dis. Sci.* **2013**, *58*, 1627–1635. [CrossRef] [PubMed]
- 15. Breuss, J.M.; Gallo, J.; DeLisser, H.M.; Klimanskaya, I.V.; Folkesson, H.G.; Pittet, J.F.; Nishimura, S.L.; Aldape, K.; Landers, D.V.; Carpenter, W.; et al. Expression of the β 6 integrin subunit in development, neoplasia and tissue repair suggests a role in epithelial remodeling. *J. Cell Sci.* **1995**, *108 Pt 6*, 2241–2251. [PubMed]
- Patsenker, E.; Wilkens, L.; Banz, V.; Osterreicher, C.H.; Weimann, R.; Eisele, S.; Keogh, A.; Stroka, D.; Zimmermann, A.; Stickel, F. The αvβ6 integrin is a highly specific immunohistochemical marker for cholangiocarcinoma. *J. Hepatol.* 2010, *52*, 362–369. [CrossRef] [PubMed]
- Li, Z.; Biswas, S.; Liang, B.; Zou, X.; Shan, L.; Li, Y.; Fang, R.; Niu, J. Integrin β6 serves as an immunohistochemical marker for lymph node metastasis and promotes cell invasiveness in cholangiocarcinoma. *Sci. Rep.* 2016, *6*, 30081. [CrossRef] [PubMed]
- Soejima, Y.; Inoue, M.; Takahashi, Y.; Uozaki, H.; Sawabe, M.; Fukusato, T. Integrins αvβ6, α6β4 and α3β1 are down-regulated in cholangiolocellular carcinoma but not cholangiocarcinoma. *Hepatol. Res.* 2014, 44, E320–E334. [CrossRef] [PubMed]

- 19. Khan, Z.; Marshall, J.F. The role of integrins in TGFβ activation in the tumour stroma. *Cell Tissue Res.* **2016**, 365, 657–673. [CrossRef] [PubMed]
- 20. Otranto, M.; Sarrazy, V.; Bonte, F.; Hinz, B.; Gabbiani, G.; Desmouliere, A. The role of the myofibroblast in tumor stroma remodeling. *Cell Adhes. Migr.* **2012**, *6*, 203–219. [CrossRef] [PubMed]
- 21. Maeno, S.; Kondo, F.; Sano, K.; Takada, T.; Asano, T. Morphometric and immunohistochemical study of cholangiolocellular carcinoma: Comparison with non-neoplastic cholangiole, interlobular duct and septal duct. *J. Hepatobiliary Pancreat Sci.* **2012**, *19*, 289–296. [CrossRef] [PubMed]
- Aishima, S.; Oda, Y. Pathogenesis and classification of intrahepatic cholangiocarcinoma: Different characters of perihilar large duct type versus peripheral small duct type. *J. Hepatobiliary Pancreat Sci.* 2015, 22, 94–100. [CrossRef] [PubMed]
- 23. Sia, D.; Hoshida, Y.; Villanueva, A.; Roayaie, S.; Ferrer, J.; Tabak, B.; Peix, J.; Sole, M.; Tovar, V.; Alsinet, C.; et al. Integrative molecular analysis of intrahepatic cholangiocarcinoma reveals 2 classes that have different outcomes. *Gastroenterology* **2013**, *144*, 829–840. [CrossRef] [PubMed]
- 24. Xie, D.; Ren, Z.; Fan, J.; Gao, Q. Genetic profiling of intrahepatic cholangiocarcinoma and its clinical implication in targeted therapy. *Am. J. Cancer Res.* **2016**, *6*, 577–586. [PubMed]
- 25. Walter, D.; Doring, C.; Feldhahn, M.; Battke, F.; Hartmann, S.; Winkelmann, R.; Schneider, M.; Bankov, K.; Schnitzbauer, A.; Zeuzem, S.; et al. Intratumoral heterogeneity of intrahepatic cholangiocarcinoma. *Oncotarget* **2017**, *8*, 14957–14968. [CrossRef] [PubMed]
- 26. Kusaka, Y.; Tokiwa, T.; Sato, J. Establishment and characterization of a cell line from a human cholangiocellular carcinoma. *Res. Exp. Med.* **1988**, *188*, 367–375. [CrossRef]
- 27. Lu, S.; Simin, K.; Khan, A.; Mercurio, A.M. Analysis of integrin β4 expression in human breast cancer: Association with basal-like tumors and prognostic significance. *Clin. Cancer Res.* **2008**, *14*, 1050–1058. [CrossRef] [PubMed]
- 28. Stewart, R.L.; West, D.; Wang, C.; Weiss, H.L.; Gal, T.; Durbin, E.B.; O'Connor, W.; Chen, M.; O'Connor, K.L. Elevated integrin α6 β4 expression is associated with venous invasion and decreased overall survival in non-small cell lung cancer. *Hum. Pathol.* **2016**, *54*, 174–183. [CrossRef] [PubMed]
- Tai, Y.L.; Lai, I.R.; Peng, Y.J.; Ding, S.T.; Shen, T.L. Activation of focal adhesion kinase through an interaction with β4 integrin contributes to tumorigenicity of colon cancer. *FEBS Lett.* 2016, 590, 1826–1837. [CrossRef] [PubMed]
- Yoshioka, T.; Otero, J.; Chen, Y.; Kim, Y.M.; Koutcher, J.A.; Satagopan, J.; Reuter, V.; Carver, B.; de Stanchina, E.; Enomoto, K.; et al. β4 Integrin signaling induces expansion of prostate tumor progenitors. *J. Clin. Investig.* 2013, 123, 682–699. [CrossRef] [PubMed]
- Cantor, D.I.; Cheruku, H.R.; Nice, E.C.; Baker, M.S. Integrin αvβ6 sets the stage for colorectal cancer metastasis. *Cancer Metastasis Rev.* 2015, 34, 715–734. [CrossRef] [PubMed]
- Berghoff, A.S.; Kovanda, A.K.; Melchardt, T.; Bartsch, R.; Hainfellner, J.A.; Sipos, B.; Schittenhelm, J.; Zielinski, C.C.; Widhalm, G.; Dieckmann, K.; et al. αvβ3, αvβ5 and αvβ6 integrins in brain metastases of lung cancer. *Clin. Exp. Metastasis* 2014, *31*, 841–851. [CrossRef] [PubMed]
- Zhuang, Z.; Zhou, R.; Xu, X.; Tian, T.; Liu, Y.; Liu, Y.; Lian, P.; Wang, J.; Xu, K. Clinical significance of integrin αvβ6 expression effects on gastric carcinoma invasiveness and progression via cancer-associated fibroblasts. *Med. Oncol.* 2013, *30*, 580. [CrossRef] [PubMed]
- Bergamini, C.; Sgarra, C.; Trerotoli, P.; Lupo, L.; Azzariti, A.; Antonaci, S.; Giannelli, G. Laminin-5 stimulates hepatocellular carcinoma growth through a different function of α6β4 and α3β1 integrins. *Hepatology* 2007, 46, 1801–1809. [CrossRef] [PubMed]
- 35. Tucker, R.P.; Chiquet-Ehrismann, R. Tenascin-C: Its functions as an integrin ligand. *Int. J. Biochem. Cell Biol.* **2015**, *65*, 165–168. [CrossRef] [PubMed]
- Aishima, S.; Matsuura, S.; Terashi, T.; Taguchi, K.; Shimada, M.; Maehara, Y.; Tsuneyoshi, M. Aberrant expression of laminin gamma 2 chain and its prognostic significance in intrahepatic cholangiocarcinoma according to growth morphology. *Mod. Pathol.* 2004, 17, 938–945. [CrossRef] [PubMed]
- Aishima, S.; Taguchi, K.; Terashi, T.; Matsuura, S.; Shimada, M.; Tsuneyoshi, M. Tenascin expression at the invasive front is associated with poor prognosis in intrahepatic cholangiocarcinoma. *Mod. Pathol.* 2003, 16, 1019–1027. [CrossRef] [PubMed]

- 38. Morikawa, M.; Derynck, R.; Miyazono, K. TGF-β and the TGF-β Family: Context-Dependent Roles in Cell and Tissue Physiology. *Cold Spring Harb. Perspect. Biol.* **2016**, *8*, a021873. [CrossRef] [PubMed]
- Nakanuma, Y.; Curabo, M.P.; Franceschi, S. Intrahepatic cholangiocarcinoma. In WHO Classification of Tumours of the Digestive System, 4th ed.; Bosman, F.T., Carneiro, F., Hruban, R.H., Theise, N.D., Eds.; IARC: Lyon, France, 2010; pp. 217–224.



© 2018 by the authors. Licensee MDPI, Basel, Switzerland. This article is an open access article distributed under the terms and conditions of the Creative Commons Attribution (CC BY) license (http://creativecommons.org/licenses/by/4.0/).