OPEN ACCESS International Journal of Molecular Sciences ISSN 1422-0067 www.mdpi.com/journal/ijms

Case Report

A Case of Stage III c Ovarian Clear Cell Carcinoma: The Role for Predictive Biomarkers and Targeted Therapies

Munmun Rahman¹, Kentaro Nakayama^{1,*}, Tomoka Ishibashi¹, Masako Ishikawa¹, Mohammed Tanjimur Rahman¹, Hiroshi Katagiri¹, Atsuko Katagiri¹, Kouji Iida¹, Yoshihiro Kikuchi² and Kohji Miyazaki¹

¹ Department of Obstetrics and Gynecology, Shimane University School of Medicine, Izumo, Shimane 6938501, Japan; E-Mails: munmun_dmc@yahoo.com (M.R.); tomo0314@med.shimane-u.ac.jp (T.I.); pcbashi4@yahoo.co.jp (M.I.); tanjim_dmc@yahoo.com (M.T.R.); jimipin999_lessismore@yahoo.co.jp (H.K.); atsuko_shimane@yahoo.com (A.K.); iida@med.shimane-u.ac.jp (K.I.); miyazaki @shimane-u.ac.jp (K.M.)

- ² Department of Gynecology, Ohki Memorial Kikuchi Cancer Clinic for Women, Tokorozawa, Saitama 3591133, Japan; E-Mail: qwl04765@nifty.ne.jp
- * Author to whom correspondence should be addressed; E-Mail: kn88@med.shimane-u.ac.jp; Tel.: +81-853-20-2268; Fax: +81-853-20-2264.

Received: 17 February 2013; in revised form: 11 March 2013 / Accepted: 12 March 2013 / Published: 15 March 2013

Abstract: Ovarian cancer treatment presently does not reflect molecular differences in histologic subtype. Ovarian clear cell carcinoma (OCCC) exhibits several differences in terms of molecular pathogenesis and tumor behavior from the more common, chemosensitive, serous carcinomas, which makes OCCC a candidate for targeted therapies. A 53-year-old Japanese woman was diagnosed with stage IIIc ovarian clear cell adenocarcinoma with marked chemoresistance to conventional regimens. She demonstrated a partial response to a multikinase inhibitor. The tumor was resistant to PI3K/mTOR pathway inhibitors despite harboring a *PIK3CA* mutation. The present case suggests a role for targeted therapies in the treatment of OCCC and a need for the identification of biomarkers that will predict response to targeted therapies.

Keywords: ovarian clear cell carcinoma; biomarkers; PIK3CA; mTOR inhibitor

Unlike the more common serous ovarian cancers, ovarian clear cell carcinoma (OCCC) is more frequently resistant to conventional platinum/taxane chemotherapy, which worsens its prognosis [1,2]. Therefore, a need exists for subtype specific therapies. Current clinical trials evaluating targeted therapies, however, are not histological type-specific. Here we describe a case of stage IIIc chemoresistant ovarian clear cell adenocarcinoma, in which a multikinase angiogenesis inhibitor achieved a partial response. This patient was a participant in a previously reported preclinical study [3,4].

2. Case History

A 53-year-old postmenopausal woman was referred from her primary care provider for suspected ovarian cancer. She had a prior history of endometriosis. The physical examination revealed massive ascites and palpable disease in the pouch of Douglas. The CA125 level was 604 ng/mL. A preoperative MRI showed a $9.8 \times 9.0 \times 84$ mm, irregular, right adnexal mass and ascites (Figure 1). Subsequently, she underwent a primary debulking surgery which included a total abdominal hysterectomy, bilateral salpingoophorectomy, omentectomy, pelvic lymph node dissection, and low anterior colon resection. She was optimally cytoreducted in microscopic level. The histopathological findings revealed stage IIIc right ovarian carcinoma (clear cell type). There was also evidence of transition to clear cell carcinoma from within areas of endometriosis (Figure 2). There were metastases to the surface of the left ovary, mesenteric lymph nodes and omentum. The tumor carried both a *PIK3CA* and an *ARID1A* mutation [3,4].

Figure 1. Enhanced magnetic resonance imaging (MRI) showing an irregular right adnexal mass, ascites. (A) Preoperative sagittal and T2-weighted images; (B) Preoperative axial and T2-weighted images.

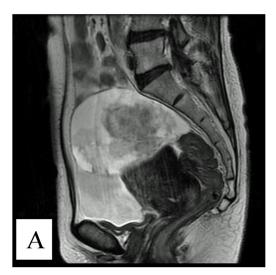

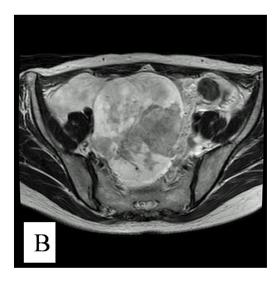

Figure 2. (A) Histopathological evidence of the transition from endometriosis to clear cell carcinoma; (B) The typical hobnail cells of clear cell adenocarcinoma; (C) High expression of hypoxia inducible factor 1 α (HIF1 α) observed in the ovarian clear cell carcinoma cell nucleus.

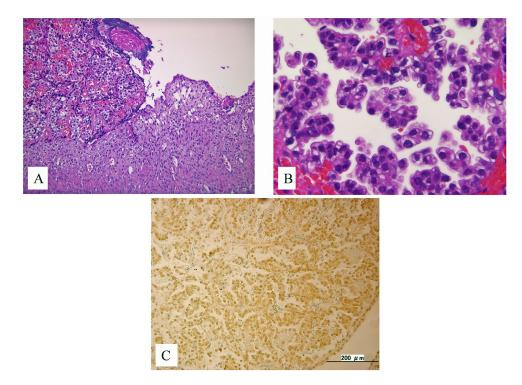

She was scheduled for six cycles of adjuvant chemotherapy with irinotecan and cisplatin. Her disease free interval was three months. She recurred with a single diaphragmatic lesion measuring >4 cm adjacent to the left lobe of liver. She underwent a secondary debulking surgery and received three cycles of carboplatin and paclitaxel followed by liposomal doxorubicin for three cycles as well as liposomal doxorubicin combined with gemcitabine, all with progression as evidenced by a rising CA125, re-accumulation of ascites, and the development of new metastatic lesions (metastasis to a supradiaphragmatic lymph node, liver, and splenic hilum).

The patient was deemed a candidate for targeted/biologic therapy. Following a written consent process she was treated with the combination of bevacizumab, oxaliplatin, gemcitabine and sorafenib at Ohki Memorial Kikuchi Cancer Clinic for Women. As the targeted agents had not been approved by the Japanese Ministry of Health, Labour, and Welfare for the treatment of ovarian cancer, the patient bore the cost of her medications.

During the first cycle, the patient experienced an acute ischemic stroke, likely the result of cancer-associated venous thromboembolism (Trousseau syndrome), from the elaboration of excessive tissue factor [5]. She responded well to treatment and regained a sufficiently good functional status to resume chemotherapy. Following three additional cycles, she demonstrated a partial response in terms of a decrease in CA125 and a reduction in ascites (Figure 3). She was unable to receive her fifth cycle as she developed grade 3 acral erythema of the hands and feet, attributable to sorafenib. She was switched to the combination of bevacizumab, ixabepilone, and doxorubicin; however, both her tumor deposits and ascites increased. She was then started on temsirolimus, oxaliplatin and nab-paclitaxel with no response. She eventually died of her disease two years following her diagnosis.

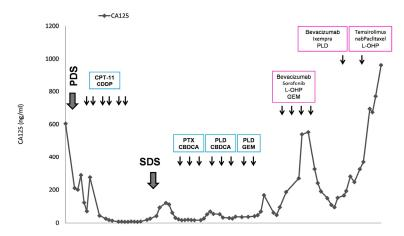

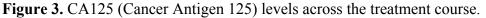

3. Discussion

Ovarian clear cell carcinoma (OCCC), akin to a type I ovarian cancer [6], has a unique morphology characterized by glycogen containing clear cells and "hobnail" cells (Figure 2B). These tumors have recently been shown to arise from atypical endometriosis in about 49% of cases [7] (Figure 2A).

The genetic evaluation of the present case identified mutations of both *ARID1A* and *PIK3CA* (Table 1) as previously reported [3,4]. A somatic inactivating mutation of *ARID1A* (50% of cases) and an activating mutation of *PIK3CA* (33%–37% of cases) are the most common molecular genetic changes identified in OCCC [6]. In addition, single nucleotide polymorphism (SNP) array analysis has identified frequent amplification of the *ZNF217* (zinc finger protein 217) locus and deletion of the *CDKN2A/2B* locus in OCCC [6]. These changes distinguish OCCC from the more common, chemosensitive serous carcinomas, which more frequently harbor alterations in *P53* [6]. Despite the identification of these differences in molecular pathogenesis and tumor behavior, therapeutic approaches to ovarian cancer are, for the most part, non-targeted. Early disease is generally treated with a detailed staging laparotomy, whereas advanced disease is treated with optimal tumor debulking followed by adjuvant platinum/taxane chemotherapy. While the initial response to platinum/taxane chemotherapy in serous carcinomas approaches 80%, OCCC are in most cases chemoresistant [1,2]. There exists a significant need to develop therapies targeting the unique biology of OCCC.

ARID1A	Mutation
PPP2R1A	Wildtype
PIK3CA	Mutation
KRAS	Wildtype
HIF1α	High expression

Table 1. Investigated molecular profile of the current case.

Currently a variety of novel targeted agents have been tested in the phase II setting in ovarian cancer patients with multiple prior chemotherapy regimens [8–10]. None of these trials, however, target specific histological types. In the present case, combination therapy with sorafenib did demonstrate a partial response with a decline in the CA125 level of a heavily pretreated patient. The preclinical study also demonstrated a remarkable antitumor effect of sorafenib in OCCC [11].

Sorafenib is a multikinase inhibitor that targets the mitogen-activated protein kinase (MAPK) or Ras/Raf/ERK pathway and also inhibits other kinases (VEGFR, PDGFR) [8]. Briefly Figure 4 illustrates the molecular targets of sorafenib and other biological agents used for the treatment of the present case.

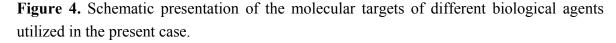

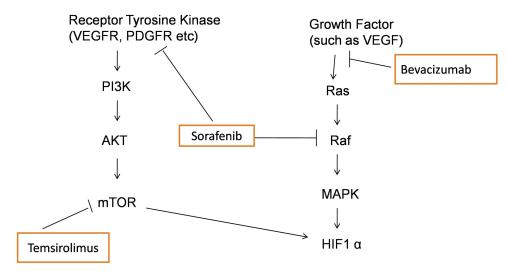

Temsirolimus, the specific small molecule inhibitor of the mammalian target of rapamycin (mTOR), inhibits the PI3K/mTOR signaling pathway by binding to the mTORC1 complex (mTOR and FK506 binding protein 12) [12,13]. Mutations in the p110a subunit of PI3K (PIK3CA) are often responsible for activation of the PI3K/mTOR pathway, though alterations in several other molecules including RTKs, Ras, and PTEN are also involved in the activation of this pathway [14]. Preclinical and clinical studies suggest that PIK3CA mutations predict the response to PI3K and mTOR inhibitors [12]. Our patient, however, did not respond to the mTOR inhibitor, temsirolimus, despite having a PIK3CA mutation. This is similar to our previous in vitro study showing that a PIK3CA mutation does not sensitize OCCC cells to PI3K/mTOR inhibitors [4]. This discrepancy between the studies may be due to differences in organ and subtype-specific oncogenic pathways. Though mTOR inhibitors, including temsirolimus, are being tested in different clinical trials of ovarian cancer, the inclusion criteria do not specify histology or a requirement of genetic mutation; therefore it is unlikely that these trials will yield data on predictive biomarkers for treatment selection in OCCC. Recently, we also reported that loss of ARID1A expression may affect chemosensitivity in ovarian clear cell carcinoma [15]. The present case also had an ARID1A mutation, which may have explained the lack of relationship between PIK3CA mutation and sensitivity to temsirolimus.

PIK3CA mutation alone may be insufficient to target therapy in OCCC. Activation of the Ras/MAPK pathway is likely important in OCCC as MAPK pathway genes are enriched in panels of OCCC signature genes [16]. Both HIF1 α and HNF1B pathways activate the Ras/Raf pathway in OCCC, although other mechanisms, including activating mutations in RAF cannot be excluded [11]. The present case had high expression of HIF1 α with immunohistochemistry (Figure 2C), which likely explained the activation of the Ras pathway in this case as no *Ras* mutation was identified. Moreover,

phosphorylation of 4E-BP1, a downstream gene in the mTOR pathway, is regulated not only by mTORC1, but also by Ras signaling, suggesting that crosstalk occurs between the PI3K/mTOR pathway and the MAPK pathway [14]. Thus, activation of Ras signaling in OCCC may be the basis of the anti-tumor effect of mTOR inhibitors.

4. Conclusions

The findings of this case illustrate a potential role for targeted therapies in OCCC. Molecular profiling, including *PIK3CA* mutation, warrants further investigation in the application of targeted PI3K/mTOR inhibitors in OCCC. The Japanese Gynecologic Oncology Group (JGOG) is already conducting translational research to identify biomarkers which predict sensitivity of OCCC to the mTOR inhibitor, everolimus, (JGOG3021). Further exploration is necessary to establish the most useful clinical biomarkers for OCCC and randomized prospective trials of targeted therapies need to be conducted in the context of histology subtypes and signaling pathway mutations.

Conflict of Interest

The authors declare no conflict of interest.

References

- 1. Itamochi, H.; Kigawa, J.; Terakawa, N. Mechanisms of chemoresistance and poor prognosis in ovarian clear cell carcinoma. *Cancer Sci.* **2008**, *99*, 653–658.
- Sugiyama, T.; Kamura, T.; Kigawa, J.; Terakawa, N.; Kikuchi, Y.; Kita, T.; Suzuki, M.; Sato, I.; Taguchi, K. Clinical characteristics of clear cell carcinoma of the ovary: A distinct histologic type with poor prognosis and resistance to platinum-based chemotherapy. *Cancer* 2000, *88*, 2584–2589.
- Jones, S.; Wang, T.L.; Shih, I.-M.; Mao, T.L.; Nakayama, K.; Roden, R.; Glas, R.; Slamon, D.; Diaz, L.A., Jr.; Vogelstein, B.; *et al.* Frequent mutations of chromatin remodeling gene ARID1A in ovarian clear cell carcinoma. *Science* 2010, *330*, 228–231.
- Rahman, M.; Nakayama, K.; Rahman, M.T.; Nakayama, N.; Ishikawa, M.; Katagiri, A.; Iida, K.; Nakayama, S.; Otsuki, Y.; Shih, I.-M.; *et al.* Clinicopathologic and biological analysis of PIK3CA mutation in ovarian clear cell carcinoma. *Hum. Pathol.* 2012, *43*, 2197–2206.
- Uno, K.; Homma, S.; Satoh, T.; Nakanishi, K.; Abe, D.; Matsumoto, K.; Oki, A.; Tsunoda, H.; Yamaguchi, I.; Nagasawa, T.; *et al.* Tissue factor expression as a possible determinant of thromboembolism in ovarian cancer. *Br. J. Cancer* 2007, *96*, 290–295.
- 6. Kurman, R.J.; Shih, I.-M. Molecular pathogenesis and extraovarian origin of epithelial ovarian cancer—Shifting the paradigm. *Hum. Pathol.* **2011**, *42*, 918–931.
- Lalwani, N.; Prasad, S.R.; Vikram, R.; Shanbhogue, A.K.; Huettner, P.C.; Fasih, N. Histologic, molecular, and cytogenetic features of ovarian cancers: Implications for diagnosis and treatment. *Radiographics* 2011, *31*, 625–646.
- 8. Han, E.S.; Lin, P.; Wakabayashi, M. Current status on biologic therapies in the treatment of epithelial ovarian cancer. *Curr. Treat. Options Oncol.* **2009**, *10*, 54–66.

- 9. Markman, M. Antiangiogenic drugs in ovarian cancer. *Expert Opin. Pharmacother.* 2009, 10, 2269–2277.
- Behbakht, K.; Sill, M.W.; Darcy, K.M.; Rubin, S.C.; Mannel, R.S.; Waggoner, S.; Schilder, R.J.; Cai, K.Q.; Godwin, A.K.; Alpaugh, R.K. Phase II trial of the mTOR inhibitor, temsirolimus and evaluation of circulating tumor cells and tumor biomarkers in persistent and recurrent epithelial ovarian and primary peritoneal malignancies: A gynecologic oncology group study. *Gynecol. Oncol.* 2011, *123*, 19–26.
- Matsumura, N.; Mandai, M.; Okamoto, T.; Yamaguchi, K.; Yamamura, S.; Oura, T.; Baba, T.; Hamanishi, J.; Kang, H.S.; Matsui, S.; *et al.* Sorafenib efficacy in ovarian clear cell carcinoma revealed by transcriptome profiling. *Cancer Sci.* 2010, *101*, 2658–2663.
- Janku, F.; Wheler, J.J.; Westin, S.N.; Moulder, S.L.; Naing, A.; Tsimberidou, A.M.; Fu, S.; Falchook, G.S.; Hong, D.S.; Garrido-Laguna, I.; *et al.* PI3K/AKT/mTOR inhibitors in patients with breast and gynecologic malignancies harboring PIK3CA mutations. *J. Clin. Oncol.* 2012, *30*, 777–782.
- Takano, M.; Kikuchi, Y.; Kudoh, K.; Goto, T.; Furuya, K.; Kikuchi, K.; Kita, T.; Fujiwara, K.; Shiozawa, T.; Aoki, D. Weekly administration of temsirolimus for heavily pretreated patients with clear cell carcinoma of the ovary: A report of six cases. *Int. J. Clin. Oncol.* 2011, *16*, 605–609.
- Shoji, K.; Oda, K.; Kashiyama, T.; Ikeda, Y.; Nakagawa, S.; Sone, K.; Miyamoto, Y.; Hiraike, H.; Tanikawa, M.; Miyasaka, A.; *et al.* Genotype-dependent efficacy of a dual PI3K/mTOR inhibitor, NVP-BEZ235, and an mTOR inhibitor, RAD001,in endometrial carcinomas. *PLoS One* 2012, 7, e37431.
- Katagiri, A.; Nakayama, K.; Rahman, M.T.; Rahman, M.; Katagiri, H.; Nakayama, N.; Ishikawa, M.; Ishibashi, T.; Iida, K.; Kobayashi, H.; *et al.* Loss of ARID1A expression is related to shorter progression-free survival and chemoresistance in ovarian clear cell carcinoma. *Mod. Pathol.* 2012, 25, 282–288.
- Yamaguchi, K.; Mandai, M.; Oura, T.; Matsumura, N.; Hamanishi, J.; Baba, T.; Matsui, S.; Murphy, S.K.; Konishi, I. Identification of an ovarian clear cell carcinoma gene signature that reflects inherent disease biology and the carcinogenic processes. *Oncogene* 2010, 29, 1741–1752.

© 2013 by the authors; licensee MDPI, Basel, Switzerland. This article is an open access article distributed under the terms and conditions of the Creative Commons Attribution license (http://creativecommons.org/licenses/by/3.0/).