



Article

A Comparison of Clinical Outcomes between Endoscopic Resection and Surgical Resection in Ampullary Tumors

Jung-Soo Pyo ¹, Byoung Kwan Son ²,*, Hyo Young Lee ², Il Hwan Oh ² and Kwang Hyun Chung ²

- Department of Pathology, Daejeon Eulji University Hospital, Eulji University School of Medicine, Daejeon 35233, Korea; jspyo@eulji.ac.kr
- Department of Internal Medicine, Nowon Eulji University Hospital, Eulji University School of Medicine, Seoul 01830, Korea; 2hyo0@eulji.ac.kr (H.Y.L.); 20180121@eulji.ac.kr (I.H.O.); kh.chung@eulji.ac.kr (K.H.C.)
- * Correspondence: sbk1026@eulji.ac.kr; Tel.: +82-2-970-8204; Fax: +82-2-970-8621

Received: 7 September 2020; Accepted: 16 October 2020; Published: 18 October 2020



Abstract: Background and objectives: This study aimed to elucidate the clinical outcomes of endoscopic resection (ER) through comparison with surgical resection (SR) through a meta-analysis. Materials and Methods: This meta-analysis was performed using 32 studies. The complete resection and recurrence rates of treatment for ampullary tumors were investigated and compared between ER and SR. In addition, complications, including pancreatitis, cholangitis, cholecystitis, perforation, and papillary stenosis, and mortality of ER and SR, respectively, were estimated. Results: The rates of complete resection were 0.812 (95% confidence interval, CI, 0.758–0.856) and 0.929 (95% CI 0.739–0.984) in ER and SR, respectively. Recurrence rates were 0.145 (95% CI 0.107-0.193) and 0.126 (95% CI 0.057-0.257) in ER and SR, respectively. There were no significant differences in complete resection and recurrence rates between ER and SR in the meta-regression tests (p = 0.164 and p = 0.844, respectively). The estimated rates of pancreatitis, cholangitis/cholecystitis, perforation, and papillary stenosis were 12.8%, 4.4%, 5.2%, and 4.3% in ER and 9.9%, 5.6%, 2.3%, and 5.6% in SR, respectively. There was no significant difference in complications between ER and SR. The mortality rate of SR was slightly higher than that of ER (0.041, 95% CI 0.015–0.107 vs. 0.031, 95% CI 0.005–0.162). Our results show that ER had no significant differences in terms of complete resection and recurrence rates compared to SR, regardless of tumor behaviors. Conclusions: By comparing the complication and mortality rates between ER and SR, the safety of ER was proven.

Keywords: ampullary tumor; endoscopic resection; surgical resection; meta-analysis

1. Introduction

The ampulla of Vater is located in the junction of the common bile duct and the main pancreatic duct. Various tumors, including benign and malignant tumors, can occur in the ampulla of Vater and are infrequently compared to other gastrointestinal neoplasms [1–3]. Adenomas of the papilla of Vater have the potential for malignant transformation [4,5]. In addition, ampullary adenomas may be admixed with the malignant lesion in the deep portion. Although surgical resection (SR) can have the possibility of complete resection, SR has higher morbidity and mortality compared to endoscopic resection (ER) [6,7]. In previous studies, ER showed a wide range of complete resection from 9.1% to 98.4% [8–32]. The various factors can impact on variable rates. ERs were applied to the various lesions, including malignant tumors. The decision of appropriate treatment modality may be important in the treatment of ampullary tumors. The endoscopic biopsy from the superficial portion of the lesion

Medicina **2020**, 56, 546

cannot guarantee the concordance of histologic diagnoses between biopsied and resected specimens due to the lack of an evaluation of the deep portion. Discordance of histologic diagnoses can occur and cause inappropriate treatment and lower complete resection rates.

In the gastrointestinal tract, endoscopic submucosal dissection or mucosal resection is applied to various adenomas, especially low-grade dysplasia. However, ampullary tumors differ in anatomical and functional importance compared to other gastrointestinal tract tumors. The endoscopic approach can be appropriate with initial treatment for benign ampullary tumors rather than invasive treatment. However, a detailed comparison between ER and SR is not available in individual studies. This study aimed to elucidate the clinical outcomes of ER through comparison with surgical resection (SR).

2. Materials and Methods

2.1. Published Study Search and Selection Criteria

Relevant articles were obtained by searching the PubMed database through 15 August 2020. The search was performed using the following keywords: "Ampulla of Vater" AND "ampullectomy OR papillectomy." The titles and abstracts of all returned articles were screened for exclusion. Review articles were also screened to find additional eligible studies. The search results were primarily included or excluded according to the following criteria: (1) studies of endoscopic or surgical resections in human ampullary tumors were included; (2) case reports or non-original articles were excluded; and (3) all articles were English-language publications. Finally, eligible studies must includ information for rates of complete resection, recurrence, and complications after the procedure.

2.2. Data Extraction

The following data were collected from the full texts of eligible studies: the first author's name, study location, year of publication, procedures, information on the tumor, number of patients analyzed, rates of complete resection and recurrence, and complications after the procedure [8–39]. Any disagreements were resolved by consensus.

2.3. Statistical Analyses

For the meta-analysis, all data were analyzed using the Comprehensive Meta-Analysis software package (Biostat, Englewood, NJ, USA). The rates of complete resection, recurrence, and complication by procedures were investigated. In addition, comparisons of complete resection and recurrence rates between ER and SR were performed. The complications, including pancreatitis, cholangitis/cholecystitis, perforation, and papillary stenosis, were estimated using a meta-analysis. The values were pooled using a random effect model for interpretation due to performing by various operators in various populations. Heterogeneity between eligible studies was assessed using Q and I2 statistics and presented using p-values. In addition, the statistical difference between subgroups was confirmed through a meta-regression test. Sensitivity analysis was conducted to assess the heterogeneity of eligible studies and the impact of each study on the combined effect. To consider publication bias, Egger's test was used. If significant publication bias was found, the fail-safe N and trim-fill tests were performed to confirm the degree of publication bias. A p-value of < 0.05 was considered significant.

3. Results

3.1. Selection and Characteristics of Studies

In total, 269 reports were identified in the literature search, and 32 reports were finally included in the meta-analysis. Due to non-original articles, 135 reports were excluded. Among the remaining reports, 92 were excluded due to a lack of sufficient information. In addition, 20 reports were excluded due to being articles in a language other than English (n = 19) or a non-human study (n = 1).

Medicina 2020, 56, 546 3 of 10

The analyzed number of patients was 1752. In detail, 1486 and 266 patients underwent ER and SR (Figure 1), respectively. The characteristics of the eligible studies are shown in Table 1.

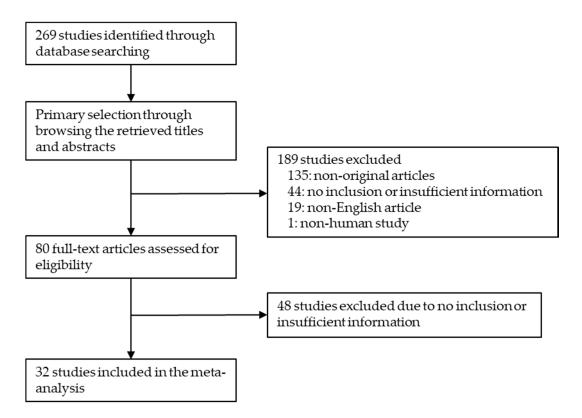

Figure 1. Flow chart of the study search and selection methods.

Table 1. Main characteristics of the eligible studies.

First Author, Year	Location	Procedure	Subgroups	Diagnosis	No
Bohnacker 2005	Germany	EP	Extraductal growth	Mixed	<i>7</i> 5
			Intraductal growth	Mixed	31
Boix 2009	Japan	EP	Extraductal or minimal intraductal growth	Mixed	18
			Extensive intraductal growth	Mixed	3
Bucher 2007	Switzerland	SA	Ü	Adenocarcinoma	4
Ceppa 2013	USA	EA		Benign	68
		SA		Mixed	41
De Palma 2015	Italy	ESP		Mixed	27
Demetriades 2006	Greece	SA		Mixed	20
Gao 2016	China	TDA		Adenocarcinoma	22
Grobmyer 2008	USA	SA		Mixed	29
Harano 2011	Japan	EP		Mixed	28
Hong 2018	Korea	TDA	Laparoscopic TDA	Adenocarcinoma	4
			Open TDA	Adenocarcinoma	22

Medicina **2020**, *56*, *546*

 Table 1. Cont.

Einst Anthon Von	Location	Procedure	Cook amazona	Diamaia	No
First Author, Year			Subgroups	Diagnosis	
Hyun 2017	Korea	EP		Mixed	50
Irani 2009	USA	EP		Mixed	102
Ismail 2014	Finland	EP		Benign	35
				FAP	16
			. 201- 1-212	Malignancy	10
Ito 2012	Japan	EP	with biliary and pancreatic sphincterotomy without biliary	Mixed	16
		EP	and pancreatic sphincterotomy	Mixed	12
Jeanniard-Malet 2011	France	EA		Mixed	42
Kang 2017	Korea	EP		Mixed	104
Kim 2011	Korea	EP		Benign	22
		TDA		Mixed	21
Kim 2013	Korea	EP		Mixed	57
		SA		Mixed	34
Kim 2017	Korea	TDA		Mixed	21
		EP		Benign	10
Lai 2015	Taipei	TDA		Mixed	15
Laleman 2013	Belgium	EP		Non-FAP	12
	O	EP		FAP	79
Lee 2016 (a)	Korea	EP	wire-guided	Mixed	22
. ,		EP	conventional	Mixed	23
Lee 2016 (b)	Korea	TDA		Adenocarcinoma	18
Patel 2011	USA	EA		Mixed	38
Petrone 2013	Italy	ESP		Adenocarcinoma	14
Sahar 2019	USA	EP		Mixed	161
Salmi 2012	France	EA		Mixed	61
				Non-adenomatous	19
				Adenoma	29
				Malignancy	13
Soma 2015	Japan	EP		Adenoma	12
van der Wiel 2019	Netherlands	EA	confined to the papillae	Adenoma	56
			lateral spreading adenoma	Adenoma	20
			intraductal extending adenoma	Adenoma	11
Will 2013	Germany	EP		Mixed	54
Winter 2010	USA	TDA		Mixed	15
Yamamoto 2019	Japan	EA	En bloc	Mixed	125
	*		Piecemeal	Mixed	11

No, number of patients; EP, endoscopic papillectomy; SA, surgical ampullectomy; EA, endoscopic ampullectomy; ESP, endoscopic snare papillectomy; TDA, transduodenal ampullectomy; FAP, familial adenomatous polyposis.

Medicina 2020, 56, 546 5 of 10

3.2. Complete Resection and Recurrence after Resection of Ampullary Tumors

First, the complete resection of ampullary tumors was estimated and compared between ER and SR. The estimated rates of complete resection were 0.812 (95% confidence interval, CI, 0.758–0.856) and 0.929 (95% CI 0.739–0.984) in ER and SR, respectively (Table 2). However, there was no significant difference of complete resection rates between ER and SR (p=0.164 in a meta-regression test). In addition, the recurrence rates after ER and SR were 0.145 (95% CI 0.107–0.193) and 0.126 (95% CI 0.057–0.257), respectively. Although the recurrence rate was slightly higher in ER than in SR, there was no statistical difference in a meta-regression test (p=0.844). In the primary assessment of publication bias, significant bias was found in the complete resection rate of SR (p=0.018 in Egger's test). However, there was no significant publication bias in the secondary assessment through fail-safe N and trim-fill tests.

Subgroup	Number of Subsets	Fixed Effect (95% CI)	Heterogeneity Test (p-Value)	Random Effect (95% CI)	Egger's Test (p-Value)	Meta- Regression * (p-Value)
Complete resection						
Endoscopic resection	25	0.796 (0.769, 0.820)	< 0.001	0.812 (0.758, 0.856)	0.302	0.164
Surgical resection	4	0.841 (0.740, 0.908)	0.026	0.929 (0.739, 0.984)	0.018	
Recurrence						
Endoscopic resection	20	0.143 (0.117, 0.173)	0.006	0.145 (0.107, 0.193)	0.966	0.844
Surgical resection	9	0.157 (0.099, 0.238)	0.019	0.126 (0.057, 0.257)	0.208	

Table 2. The estimated rates of complete resection and recurrence after treatment of ampullary tumor.

CI, Confidence interval. * Comparison between the results of endoscopic and surgical resection.

3.3. Complications and Mortality Rates after Resection of Ampullary Tumors

Complications, including pancreatitis, cholangitis/cholecystitis, perforation, and papillary stenosis, were evaluated by treatment modalities (Table 3). In ER, the complication rates of pancreatitis, cholangitis/cholecystitis, perforation, and papillary stenosis were 0.128 (95% CI 0.109–0.151), 0.044 (95% CI 0.025–0.077), 0.052 (95% CI 0.038–0.071), and 0.043 (95% CI 0.027–0.068), respectively. In SR, the complication rates of pancreatitis, cholangitis/cholecystitis, perforation, and papillary stenosis were 0.099 (95% CI 0.052–0.179), 0.056 (95% CI 0.008–0.307), 0.023 (95% CI 0.001–0.277), and 0.056 (95% CI 0.008–0.307), respectively. However, there was no significant difference in complications between ER and SR. The mortality rate was slightly higher in SR compared to ER (0.041, 95% CI 0.015–0.107 vs. 0.031, 95% CI 0.005–0.162; Figure 2).

	AT 1		TT		г /	3.5.	
Subgroup	Number of Subsets	of Fixed Effect Tes		Random Effect (95% CI)	Egger's Test (p-Value)	Meta- Regression (p-Value)	
Pancreatitis							
Endoscopic resection	31	0.127 (0.108, 0.147)	0.661	0.128 (0.109, 0.151)	0.246	0.444	
Surgical resection	3	0.099 (0.052, 0.179)	0.995	0.099 (0.052, 0.179)	0.857		
Cholangitis/ Cholecystitis							
Endoscopic resection	16	0.050 (0.033, 0.075)	0.066	0.044 (0.025, 0.077)	0.113	0.853	
Surgical resection	1	0.056 (0.008, 0.307)	1.000	0.056 (0.008, 0.307)	-		
Perforation							
Endoscopic resection	23	0.052 (0.038, 0.071)	0.775	0.052 (0.038, 0.071)	0.038	0.552	
Surgical resection	1	0.023 (0.001, 0.277)	1.000	0.023 (0.001, 0.277)	-		
Papillary stenosis							
Endoscopic resection	10	0.043 (0.027, 0.068)	0.847	0.043 (0.027, 0.068)	0.417	0.798	
Surgical resection	1	0.056 (0.008, 0.307)	1.000	0.056 (0.008, 0.307)	-		

Table 3. The estimated rates of complications after treatment of ampullary tumor.

CI, Confidence interval * Comparison between the results of endoscopic and surgical resection.

Medicina 2020, 56, 546 6 of 10

A

Study name	Statistics for each study				Event	ate and	95% CI		
	Event rate	Lower limit	Upper limit	p-Value					
Boix 2009_Extraductal growth	0.500	0.284	0.716	1.000	1	1	1	-	- 1
Boix 2009_Intraductal growth	0.125	0.007	0.734	0.198			-	-	.
Ceppa 2013	0.007	0.000	0.105	0.001					
De Palma 2015	0.018	0.001	0.230	0.005			•		- 1
Hyun 2017	0.010	0.001	0.138	0.001			•		- 1
Kang 2017	0.019	0.005	0.074	0.000					- 1
Patel 2011	0.013	0.001	0.175	0.002			- •		
Will 2013	0.009	0.001	0.129	0.001	- 1	- 1		- 1	
	0.031	0.005	0.162	0.000		- 1	-	- 1	
					-1.00	-0.50	0.00	0.50	1.00

В

Study name	Statistics for each study					Event r	ate and	95% C	<u>_</u>
	Event rate	Lower limit	Upper limit	p-Value					
Bucher 2007	0.250	0.034	0.762	0.341	-1		-■	-	.
Ceppa 2013	0.012	0.001	0.164	0.002			- •		
Demetriades 2006	0.024	0.001	0.287	0.009			•	-	
Gao 2016	0.022	0.001	0.268	0.008			• -	-	
Grobmyer 2008	0.034	0.005	0.208	0.001			- ≢-		
Lai 2016	0.031	0.002	0.350	0.017			 - -	-	
	0.041	0.015	0.107	0.000			•		
					-1.00	-0.50	0.00	0.50	1.00

Figure 2. Forest plots for the estimated mortality rates in: endoscopic resection (**A**); and surgical resection (**B**).

4. Discussion

In the current meta-analysis, the number of included patients of each study was from 3 to 161, indicating that there are fewer patients than studies in other fields. Therefore, the small number of included patients can lead to interpretation errors for the therapeutic effects. To the best of our knowledge, the present study is the first meta-analysis to compare the clinical outcomes and complications of ER and SR in ampullary tumors.

The indications or contraindications of ER for ampullary tumors have not been established yet. The complete resection and associated complications can be affected by various factors, including tumor behaviors, tumor extent, or operator experience. These factors should be considered in deciding the treatment modality. Compared to SR, ER has the potential risk of incomplete resection [8,11,40]. As described above, the investigations for sufficient patients are needed to guarantee a comparison of the therapeutic effect or complications of ER and SR. However, the cumulative information cannot be obtained from each individual study. In addition, because some studies have various patient groups, such as benign and malignant tumors, a detailed analysis is needed. The therapeutic effect of treatment for the ampullary tumors can be evaluated by complete resection or recurrence rates. The resection margin is essential in assessing the complete resection. Evaluation of the resection margin can frequently be limited due to confounding variables and artifacts in ER. Notably, in ER specimens, the complete resection rate can be underestimated due to limitations of pathologic examination. However, handling and evaluating SR specimens is easier for resection margins and can affect complete resection rates. The evaluation of complete resection and recurrence is more difficult in ER than in SR. In the

Medicina **2020**, 56, 546 7 of 10

current study, although the complete resection rate was higher in the SR group than in the ER group, there was no statistical significance between SR and ER groups in the meta-regression test.

Ampullary tumors have various extents according to tumor behaviors, such as benignity and malignancy. We evaluated the therapeutic effects of benign and malignant ampullary tumors. However, because the previously diagnosed malignant tumors cannot be treated by ER, the comparison of therapeutic effects is limited. In addition, the direct comparison of therapeutic effect for malignant ampullary tumors between ER and SR is not available in the current study. The rates of complete resection were 0.643 (95% CI 0.376–0.843) and 0.779 (95% CI 0.660–0.864) in ER for malignant and benign tumors, respectively. The therapeutic effects of ER for malignant tumors were lower than those for benign tumors. Of course, the rate of complete resection of SR was higher than that of ER for malignant tumors. However, the recurrence rate after resection of malignant ampullary tumors was higher in SR than in ER (0.259, 95% CI 0.086–0.565 vs. 0.222, 95% CI 0.009–0.902). Malignant tumors have infiltrative lesions into the stroma and cannot form a mass. That is, SR cannot guarantee the complete resection of ampullary tumors. Because SR for ampullary tumors cannot guarantee complete resection, ER for benign ampullary tumors is considered the first line of treatment rather than SR.

Each study reported the trials of various endoscopic treatments [8–32]. However, the results of the new trials have limitations due to the small number of patients. The different guidelines for various lesions were applied in eligible studies, and the therapeutic effects of ER and SR can be variable according to the reports [8–39]. In the current study, the overall information for the therapeutic effect and complication of ER was obtained through a meta-analysis. The results of the previous biopsy can be important in the decision of treatment modality. Based on previous studies, ER, which is less invasive, has been reported as a reliable treatment modality for benign ampullary tumors [8,9,41,42]. On the other hand, SR requires general anesthesia and laparotomy. Despite the advantage of ER, there are important considerations in deciding the treatment modality. Firstly, it is difficult to confirm the diagnosis of benign adenoma in the ampulla of Vater. Second, due to insufficient biopsy, a discrepancy of pathologic diagnoses between biopsied and resected specimens can occur. In previous references, carcinomas were detected in 25–43% of cases after resection from ampullary adenomas [41,43]. If the malignant tumor is proven in the previous biopsy, ER may be a contraindication in treatment modality. Therefore, the incidental rate of malignancy (discrepancy of pathologic diagnosis between biopsied and resected specimens) may be higher in ER than in SR. However, if endoscopic biopsied specimens are obtained from superficial mucosa, the infiltrative lesion may not be evaluated. Because of the discordant rate of diagnoses between biopsied and resected specimens of ampullary tumors, the first recommendation of SR is not reliable. The development of new instruments, including endoscopic ultrasonography (EUS), can be useful for increasing the accuracy of diagnosis in the pretreatment evaluation. The increasing accuracy of diagnosis in the previous biopsy led to the exclusion of the contraindicated cases of ER, meaning that the therapeutic effect of ER can be better. Basically, the comparison of the therapeutic effect between ER and SR may be difficult because comparison for the same lesions is impossible.

The frequency of complications can differ according to the treatment modality. We compared the complications of pancreatitis, cholangitis/cholecystitis, perforation, and papillary stenosis. In addition, the complications from only surgical resection should be considered. For example, wound infection can occur after SR, and the rate was estimated as 14.3%. Because hemorrhage may differ in amount and extent according to the treatment modality, it was not considered in the current study.

There were some limitations in the current meta-analysis. First, the recurrence rate can be affected by the follow-up period. However, the subgroup analysis based on the follow-up period could not be performed due to variable follow-up periods. Second, post-procedural pancreatitis can be increased by ER [12]. To diminish pancreatitis, pancreatic duct stents can be applied after the papillectomy [12]. However, the detailed analysis for post-procedural pancreatitis could not be performed according to the application of pancreatic duct stents. Third, the accuracy of the previous biopsy may be important in deciding the treatment modality. However, from previous studies, the low diagnostic

Medicina 2020, 56, 546 8 of 10

accuracy of endoscopic biopsies might be not sufficient in differentiating between benign adenomas and carcinomas [43–45]. Stratification by the previous findings of the biopsied specimen is needed for comparison of complete resection between ER and SR. Fourth, in the present study, the advantages and disadvantages of surgical resection were not handled due to insufficient information. In addition, the comparisons by detailed subgroups, such as age, fitness, surgical fitness, sex, and body mass index, could not performed.

5. Conclusions

The complete resection and recurrence rates of ER were, respectively, 81.2% and 14.5%. Although the complete resection and recurrence of SR were respectively higher and lower than those of ER, there was no statistical difference in complete resection and recurrence rates between ER and SR. Through comparing the complication and mortality rates between EP and SA, the safety of EP was proven. Based on our results, if there is a possibility of the benign ampullary tumor, ER can be firstly considered as a treatment option.

Author Contributions: Conceptualization, J.-S.P. and B.K.S.; Supervision, B.K.S.; Methodology, J.-S.P.; Software, J.-S.P. and B.K.S.; Writing—original draft preparation, J.-S.P.; and Writing—review and editing, H.Y.L., I.H.O., K.H.C., and B.K.S. All authors have read and agreed to the published version of the manuscript.

Funding: This research received no external funding.

Conflicts of Interest: The authors declare no conflict of interest.

References

- 1. Baggenstoss, A.H. Major duodenal papilla. Variations of pathologic interest and lesions of the mucosa. *Arch. Path.* **1938**, *26*, 853–868.
- 2. Neugut, A.I.; Jacobson, J.S.; Rella, V.A. Prevalence and incidence of colorectal adenomas and cancer in asymptomatic persons. *Gastrointest. Endosc. Clin. N. Am.* **1997**, *7*, 387–399. [CrossRef]
- 3. Benhamiche, A.M.; Jouve, J.L.; Manfredi, S.; Prost, P.; Isambert, N.; Faivre, J. Cancer of the ampulla of Vater: Results of a 20-year population-based study. *Eur. J. Gastroenterol. Hepatol.* **2000**, *12*, 75–79. [CrossRef] [PubMed]
- 4. Chathadi, K.V.; Khashab, M.A.; Acosta, R.D.; Chandrasekhara, V.; Eloubeidi, M.A.; Faulx, A.L.; Fonkalsrud, L.; Lightdale, J.R.; Salztman, J.R.; Shaukat, A.; et al. The role of endoscopy in ampullary and duodenal adenomas. *Gastrointest. Endosc.* **2015**, *82*, 773–781. [CrossRef]
- 5. Scarpa, A.; Capelli, P.; Zamboni, G.; Oda, T.; Mukai, K.; Bonetti, F.; Martignoni, G.; Iacono, C.; Serio, G.; Hirohashi, S. Neoplasia of the ampulla of Vater. Ki-ras and p53 mutations. *Am. J. Pathol.* **1993**, 142, 1163–1172.
- Cahen, D.L.; Fockens, P.; de Wit, L.T.; Offerhaus, G.J.; Obertop, H.; Gouma, D.J. Local resection or pancreaticoduodenectomy for villous adenoma of the ampulla of Vater diagnosed before operation. *Br. J. Surg.* 1997, 84, 948–951. [CrossRef]
- 7. Tsuji, S.; Itoi, T.; Sofuni, A.; Mukai, S.; Tonozuka, R.; Moriyasu, F. Tips and tricks in endoscopic papillectomy of ampullary tumors: Singlecenter experience with large case series (with videos). *J. Hepatobiliary Pancreat. Sci.* 2015, 22, E22–E27. [CrossRef]
- 8. Bohnacker, S.; Seitz, U.; Nguyen, D.; Thonke, F.; Seewald, S.; deWeerth, A.; Ponnudurai, R.; Omar, S.; Soehendra, N. Endoscopic resection of benign tumors of the duodenal papilla without and with intraductal growth. *Gastrointest. Endosc.* **2005**, *62*, 551–560. [CrossRef]
- 9. Boix, J.; Lorenzo-Zúñiga, V.; de Vega, V.M.; Domènech, E.; Gassull, M.A. Endoscopic resection of ampullary tumors: 12-year review of 21 cases. *Surg. Endosc.* **2009**, 23, 45–49. [CrossRef]
- 10. Ceppa, E.P.; Burbridge, R.A.; Rialon, K.L.; Omotosho, P.A.; Emick, D.; Jowell, P.S.; Branch, M.S.; Pappas, T.N. Endoscopic versus surgical ampullectomy: An algorithm to treat disease of the ampulla of Vater. *Ann. Surg.* **2013**, 257, 315–322. [CrossRef]
- 11. De Palma, G.D.; Luglio, G.; Maione, F.; Esposito, D.; Siciliano, S.; Gennarelli, N.; Cassese, G.; Persico, M.; Forestieri, P. Endoscopic snare papillectomy: A single institutional experience of a standardized technique. A retrospective cohort study. *Int. J. Surg.* **2015**, *13*, 180–183. [CrossRef]

Medicina **2020**, 56, 546 9 of 10

12. Harano, M.; Ryozawa, S.; Iwano, H.; Taba, K.; Sen-Yo, M.; Sakaida, I. Clinical impact of endoscopic papillectomy for benign-malignant borderline lesions of the major duodenal papilla. *J. Hepatobiliary Pancreat. Sci.* **2011**, *18*, 190–194. [CrossRef] [PubMed]

- 13. Hyun, J.J.; Lee, T.H.; Park, J.S.; Han, J.H.; Jeong, S.; Park, S.M.; Lee, H.S.; Moon, J.H.; Park, S.H. A prospective multicenter study of submucosal injection to improve endoscopic snare papillectomy for ampullary adenoma. *Gastrointest. Endosc.* **2017**, *85*, 746–755. [CrossRef] [PubMed]
- 14. Irani, S.; Arai, A.; Ayub, K.; Biehl, T.; Brandabur, J.J.; Dorer, R.; Gluck, M.; Jiranek, G.; Patterson, D.; Schembre, D.; et al. Papillectomy for ampullary neoplasm: Results of a single referral center over a 10-year period. *Gastrointest. Endosc.* **2009**, *70*, 923–932. [CrossRef]
- 15. Ismail, S.; Marianne, U.; Heikki, J.; Jorma, H.; Leena, K. Endoscopic papillectomy, single-centre experience. *Surg. Endosc.* **2014**, *28*, 3234–3239. [CrossRef]
- 16. Ito, K.; Fujita, N.; Noda, Y.; Kobayashi, G.; Obana, T.; Horaguchi, J.; Koshita, S.; Kanno, Y.; Ogawa, T.; Kato, Y.; et al. Impact of technical modification of endoscopic papillectomy for ampullary neoplasm on the occurrence of complications. *Dig. Endosc.* **2012**, *24*, 30–35. [CrossRef] [PubMed]
- 17. Jeanniard-Malet, O.; Caillol, F.; Pesenti, C.; Bories, E.; Monges, G.; Giovannini, M. Short-term results of 42 endoscopic ampullectomies: A single-center experience. *Scand. J. Gastroenterol.* **2011**, 46, 1014–1019. [CrossRef] [PubMed]
- 18. Kang, S.H.; Kim, K.H.; Kim, T.N.; Jung, M.K.; Cho, C.M.; Cho, K.B.; Han, J.M.; Kim, H.G.; Kim, H.S. Therapeutic outcomes of endoscopic papillectomy for ampullary neoplasms: Retrospective analysis of a multicenter study. *BMC Gastroenterol.* **2017**, *17*, 69. [CrossRef]
- 19. Kim, J.; Choi, S.H.; Choi, D.W.; Heo, J.S.; Jang, K.T. Role of transduodenal ampullectomy for tumors of the ampulla of Vater. *J. Korean Surg. Soc.* **2011**, *81*, 250–256. [CrossRef] [PubMed]
- 20. Kim, H.N.; Kim, K.M.; Shin, J.U.; Lee, J.K.; Lee, K.T.; Lee, K.H.; Kim, K.M.; Lim, J.H. Prediction of carcinoma after resection in subjects with ampullary adenomas on endoscopic biopsy. *J. Clin. Gastroenterol.* **2013**, 47, 346–351. [CrossRef]
- 21. Kim, A.L.; Choi, Y.I. Safety of duodenal ampullectomy for benign periampullary tumors. *Ann. Hepatobiliary Pancreat. Surg.* **2017**, 21, 146–150. [CrossRef] [PubMed]
- 22. Lai, J.H.; Shyr, Y.M.; Wang, S.E. Ampullectomy versus pancreaticoduodenectomy for ampullary tumors. *J. Chin. Med. Assoc.* **2015**, *78*, 339–344. [CrossRef] [PubMed]
- 23. Laleman, W.; Verreth, A.; Topal, B.; Aerts, R.; Komuta, M.; Roskams, T.; Van der Merwe, S.; Cassiman, D.; Nevens, F.; Verslype, C.; et al. Endoscopic resection of ampullary lesions: A single-center 8-year retrospective cohort study of 91 patients with long-term follow-up. *Surg. Endosc.* 2013, 27, 3865–3876. [CrossRef] [PubMed]
- 24. Lee, T.Y.; Cheon, Y.K.; Shim, C.S.; Choi, H.J.; Moon, J.H.; Choi, J.S.; Oh, H.C. Endoscopic wire-guided papillectomy versus conventional papillectomy for ampullary tumors: A prospective comparative pilot study. *J. Gastroenterol. Hepatol.* **2016**, *31*, 897–902. [CrossRef]
- 25. Patel, R.; Davitte, J.; Varadarajulu, S.; Wilcox, C.M. Endoscopic resection of ampullary adenomas: Complications and outcomes. *Dig. Dis. Sci.* **2011**, *56*, 3235–3240. [CrossRef]
- 26. Petrone, G.; Ricci, R.; Familiari, P.; Inzani, F.; Matsuoka, M.; Mutignani, M.; Delle Fave, G.; Costamagna, G.; Rindi, G. Endoscopic snare papillectomy: A possible radical treatment for a subgroup of T1 ampullary adenocarcinomas. *Endoscopy* **2013**, *45*, 401–404. [CrossRef]
- 27. Sahar, N.; Krishnamoorthi, R.; Kozarek, R.A.; Gluck, M.; Larsen, M.; Ross, A.S.; Irani, S. Long-Term Outcomes of Endoscopic Papillectomy for Ampullary Adenomas. *Dig. Dis. Sci.* **2020**, *65*, 260–268. [CrossRef]
- 28. Salmi, S.; Ezzedine, S.; Vitton, V.; Ménard, C.; Gonzales, J.M.; Desjeux, A.; Grimaud, J.C.; Barthet, M. Can papillary carcinomas be treated by endoscopic ampullectomy? *Surg. Endosc.* **2012**, *26*, 920–925. [CrossRef]
- 29. Soma, H.; Miyata, N.; Hozawa, S.; Higuchi, H.; Yamagishi, Y.; Nakamura, Y.; Saeki, K.; Kameyama, K.; Masugi, Y.; Yahagi, N.; et al. Ampullary Adenoma Treated by Endoscopic Double-Snare Retracting Papillectomy. *Gut Liver* **2015**, *9*, 689–692. [CrossRef]
- 30. van der Wiel, S.E.; Poley, J.W.; Koch, A.D.; Bruno, M.J. Endoscopic resection of advanced ampullary adenomas: A single-center 14-year retrospective cohort study. *Surg. Endosc.* **2019**, *33*, 1180–1188. [CrossRef]
- 31. Will, U.; Müller, A.K.; Fueldner, F.; Wanzar, I.; Meyer, F. Endoscopic papillectomy: Data of a prospective observational study. *World J. Gastroenterol.* **2013**, *19*, 4316–4324. [CrossRef] [PubMed]

Medicina **2020**, 56, 546

32. Yamamoto, K.; Sofuni, A.; Tsuchiya, T.; Ishii, K.; Tsuji, S.; Tanaka, R.; Tonozuka, R.; Honjo, M.; Mukai, S.; Fujita, M.; et al. Clinical Impact of Piecemeal Resection Concerning the Lateral Spread of Ampullary Adenomas. *Intern. Med.* **2019**, *58*, 901–906. [CrossRef] [PubMed]

- 33. Bucher, P.; Chassot, G.; Durmishi, Y.; Ris, F.; Morel, P. Long-term results of surgical treatment of Vater's ampulla neoplasms. *Hepatogastroenterology* **2007**, *54*, 1239–1242. [PubMed]
- 34. Demetriades, H.; Zacharakis, E.; Kirou, I.; Pramateftakis, M.G.; Sapidis, N.; Kanellos, I.; Betsis, D. Local excision as a treatment for tumors of ampulla of Vater. *World J. Surg. Oncol.* **2006**, *4*, 14. [CrossRef]
- 35. Gao, Y.; Zhu, Y.; Huang, X.; Wang, H.; Huang, X.; Yuan, Z. Transduodenal ampullectomy provides a less invasive technique to cure early ampullary cancer. *BMC Surg.* **2016**, *16*, 36. [CrossRef]
- 36. Grobmyer, S.R.; Stasik, C.N.; Draganov, P.; Hemming, A.W.; Dixon, L.R.; Vogel, S.B.; Hochwald, S.N. Contemporary results with ampullectomy for 29 "benign" neoplasms of the ampulla. *J. Am. Coll. Surg.* **2008**, 206, 466–471. [CrossRef]
- 37. Hong, S.; Song, K.B.; Lee, Y.J.; Park, K.M.; Kim, S.C.; Hwang, D.W.; Lee, J.H.; Shin, S.H.; Kwon, J.; Ma, C.H.; et al. Transduodenal ampullectomy for ampullary tumors single center experience of consecutive 26 patients. *Ann. Surg. Treat. Res.* **2018**, 95, 22–28. [CrossRef]
- 38. Lee, H.; Park, J.Y.; Kwon, W.; Heo, J.S.; Choi, D.W.; Choi, S.H. Transduodenal Ampullectomy for the Treatment of Early-Stage Ampulla of Vater Cancer. *World J. Surg.* **2016**, *40*, 967–973. [CrossRef]
- 39. Winter, J.M.; Cameron, J.L.; Olino, K.; Herman, J.M.; de Jong, M.C.; Hruban, R.H.; Wolfgang, C.L.; Eckhauser, F.; Edil, B.H.; Choti, M.A.; et al. Clinicopathologic analysis of ampullary neoplasms in 450 patients: Implications for surgical strategy and long-term prognosis. *J. Gastrointest. Surg.* **2010**, *14*, 379–387. [CrossRef]
- 40. Hernandez, L.V.; Catalano, M.F. Endoscopic papillectomy. *Curr. Opin. Gastroenterol.* **2008**, 24, 617–622. [CrossRef]
- 41. Han, J.; Kim, M.H. Endoscopic papillectomy for adenomas of the major duodenal papilla. *Gastrointest. Endosc.* **2006**, *63*, 292–301. [CrossRef]
- 42. Zadorova, A.; Dvorak, M.; Hajer, J. Endoscopic therapy of benign tumors of the papilla of Vater. *Endoscopy* **2001**, *33*, 345–347. [CrossRef] [PubMed]
- 43. Yamaguchi, K.; Enjoji, M.; Kitamura, K. Endoscopic biopsy has limited accuracy in diagnosis of ampullary tumors. *Gastrointest. Endosc.* **1990**, *36*, 588–592. [CrossRef]
- 44. Menzel, J.; Poremba, C.; Dietl, K.H.; Bocker, W.; Domschke, W. Tumors of the papilla of Vater: Inadequate diagnostic impact of endoscopic forceps biopsies taken prior to and following sphincterotomy. *Ann. Oncol.* 1999, 10, 1227–1231. [CrossRef] [PubMed]
- 45. Stolte, M.; Pscherer, C. Adenoma-carcinoma sequence in the papilla of Vater. *Scand. J. Gastroenterol.* **1996**, 31, 376–382. [CrossRef]

Publisher's Note: MDPI stays neutral with regard to jurisdictional claims in published maps and institutional affiliations.



© 2020 by the authors. Licensee MDPI, Basel, Switzerland. This article is an open access article distributed under the terms and conditions of the Creative Commons Attribution (CC BY) license (http://creativecommons.org/licenses/by/4.0/).